### **REVIEW ARTICLE**

# Check for updates

# Neurology of cancer immunotherapy

Amedeo De Grado<sup>1</sup> · Federica Cencini<sup>1</sup> · Alberto Priori<sup>1</sup>

Received: 23 April 2022 / Accepted: 22 July 2022 / Published online: 16 September 2022 © The Author(s) 2022

## Abstract

**Background** Immunotherapy is nowadays considered a mainstay of cancer treatment, dramatically affecting the disease-free survival rate in several aggressive malignancies. Unfortunately, cancer immunotherapy can also trigger life-threatening autoimmune neurological complications named "neurological adverse effects" (*NAEs*). *NAEs* can affect both the central nervous system (CNS), as in pilimumab-related aseptic meningitis, and the peripheral nervous system (PNS), as in nivolumab-induced myasthenia gravis. **Current evidence** The incidence of *NAEs* is highly variable, ranging from 2 to 4% using checkpoint inhibitors to 50% using blinatumomab. Looking at these numbers, it appears clear that neurologists will soon be called more and more frequently to decide upon the best therapeutic strategy for a patient receiving immunotherapy and experiencing a *NAE*. Most of them can be treated or reverted withholding the offending drug and adding IVIg, plasmapheresis, or steroids to the therapy. Sometimes, however, for oncological reasons, immunotherapy cannot be stopped so the neurological disease (*AID*), such as myasthenia gravis or multiple sclerosis, might need immunotherapy during their life, risking a severe worsening of their symptoms. In that setting, the neurologist needs to properly counsel patients about the risk of a therapy-related relapse. **Conclusion** In this article, we describe the most frequently reported *NAEs* and aim to give neurologists a practical overview on how to deal with them.

Keywords Neurological complications  $\cdot$  NAEs  $\cdot$  Cancer immunotherapy  $\cdot$  Meningoencephalitis  $\cdot$  Myelitis  $\cdot$  Demyelinating disorders

# Introduction

Immunotherapy has revolutionized the treatment of several types of cancer and is nowadays considered a first-line treatment in many different scenarios. As a matter of fact, cancer immunotherapy has led to favorable outcomes in terms of tumor regression and patient survival in several malignancies. The tumors that have benefited the most from immunotherapy are non-small cell lung cancers (with better overall survival, response rates, and disease-free survival) [1], cutaneous melanoma (in which anti–CTLA-4 monoclonal antibodies increased the 10-year survival rate from 10 to 22%) [2] and hematological cancers [3]. Immunotherapy works by activating the immune system, and, by doing so, inducing an anti-tumor response [4]. The most frequently used immunotherapeutic agents act as follows:

- Immune checkpoint inhibitors (ICIs): monoclonal antibodies that target the cytotoxic T-lymphocyte antigen-4 (CTLA-4) or programmed cell death-1/receptor-1 (PD-1/PD-L1) cancer cell pathways, allowing T cells to remain activated and attack malignant cells [5]
- Chimeric antigen receptor (CAR)-T cell therapy: patient's T cells equipped with recombinant proteins that allow them to recognize targets on cancer cells, independently from the MHC complex [6]
- 3) Therapeutic cancer vaccines: exogenous administration of selected tumor antigens, generally combined with adjuvants, in order to stimulate the patient's adaptive immune system against specific tumor antigens. Different approaches are the use of autologous tumor lysates, whole tumor-derived mRNA, irradiated autologous tumor cells, or allogeneic tumor cell lines [7]

Alberto Priori alberto.priori@unimi.it

<sup>&</sup>lt;sup>1</sup> Clinical Neurology Unit, San Paolo University Hospital, Department of Health Sciences and "Aldo Ravelli" Research Center for Experimental Brain Theraputics, University of Milan, ASST Santi Paolo e Carlo, Milan, Italy

 Bispecific T-cell-engaging (BiTE) antibodies: antibody constructs with two binding domains that link endogenous T cells to tumor-expressed antigens, thus activating the cytotoxic potential of a patient's own T cells against malignant cells [8]

Even if immunotherapy is considered safer than conventional therapy (chemotherapy and targeted therapy), like any therapeutic entity, it is not risk free. It can be responsible of a unique range of immune-related adverse events (*irAEs*) in terms of organ involvement, onset pattern, and severity [9]. The incidence of *irAEs* varies among different drugs, doses, time of exposure, and types of malignancies [10]. Whereas most *irAEs* are generally mild, some authors have reported severe and sometimes even life-threatening *irAEs* which led to therapy discontinuation. *IrAEs* affecting the nervous system (*NAEs*) are underrecognized but well-known entities with a multifaceted range of presentation, and since the use of immunotherapeutic agents will increase over time, neurologists shall become familiar with this ever-expanding new chapter of neurology.

By more accurately characterizing the neurotoxicity, physicians will be able to better guide the work-up, treatment, and management of neurological complaints.

In this review, we provide an overview on the commonest immunotherapy-associated *NAEs*; as for ICIs, we will mainly focus on nivolumab-, pembrolizumab-, and ipilimumab-related *NAEs* due to their wide use and the vast experience matured during these years, but *NAEs* such as myositis have been described also using newer ICIs (i.e., tislelizumab) [11]. Most of therapeutic cancer vaccines are currently being investigated in clinical trials, and only few of them have been approved by the FDA; hence, definite data about their adverse effects profile are missing.

We will further discuss current evidence about pathogenesis, epidemiology, core clinical characteristics, and prognosis of most common *NAEs*. Finally, we conclude with fragments of management recommendations.

# Mechanisms of immunotherapy neurotoxicity

The underlying pathogenesis of *NAEs* remains largely unclear, but several possible mechanisms implicated in neurotoxicity have been advocated. As for ICIs, some authors formulated a "tumor-induced epitope" theory consisting in a cross-reactivity between antigens expressed on tumoral cell (or released by the tumor after cell destruction) and normal self-antigens expressed on neural tissues. The autoimmune response seems to be mainly cell-mediated (via T cell and macrophage activation), causing damage to virtually all components of the nervous system. Other factors contributing to the pathogenesis include genetic predisposition, pre-existing autoimmune diseases, and environmental factors [12]. For example, several studies emphasize the possibility for ICIs-related encephalitis to be mainly anti-Ma2 antibody mediated and, less frequently, anti-NMDAR and anti-Hu mediated, similarly to what happens in paraneoplastic syndromes [13, 14]. Other, less characterized, mechanisms of *NAEs* will be briefly discussed within the text. Systemic toxicity induced by CAR-T cell therapy is related to tumor lysis syndrome (TLS) and cytokine release syndrome (CRS), both caused by a disorganized immuno-logic response towards neoplastic cell destruction induced by the therapy [15]. Neurotoxicity could be an indirect effect related to cytokines entrance into the brain by passive diffusion from the circulation, or it could be a consequence of cytokines produced by intrathecal CAR-T cells [16].

The BiTE-associated neurotoxicity is thought to be related to activated T cells that adhere to the endothelium, cross the blood-brain barrier (BBB), and enter the CNS with subsequent B cells activation and cytokine release, eventually leading to BBB damage and symptoms' onset [17, 18]. Current knowledge about the *NAEs*' pathophysiology is summarized in Fig. 1.

### Adverse neurological reactions to immunotherapy

It is now widely accepted that NAEs can involve both the CNS and the PNS. The overall incidence of NAEs using ICIs is highly variable, ranging from 0.2 to 14% in patients treated with pembrolizumab/nivolumab and from 0.3 to 0.8% in those receiving ipilimumab [19], with the highest rates associated with combination of nivolumab plus ipilimumab [20, 21]. More specifically, grade 1 and 2 adverse effects such as headache, dizziness, and paresthesia manifest in 6-12% of patients, rarely determining the discontinuation of therapy [22], whereas grade 3 and 4 NAEs, such as inflammatory myopathies, myasthenia gravis, aseptic meningitis, autoimmune encephalitis, multiple sclerosis, and posterior reversible encephalopathy syndrome (PRES) manifest in fewer than 1% of cases, often requiring therapy withdrawal. According to Larkin et al., the combination of anti-CTLA4 and anti-PD-1 drugs caused a detrimental effect in a percentage ranging between 2.4 and 14% of treated patients [23]. From a pharmacovigilance study, analyzing data from 18,518,994 patients who experienced NAEs after ICI therapy emerged that encephalomyelitis and meningitis affect younger patients compared to myasthenia gravis and Guillain-Barré syndrome (58.6 and 56.3 versus 70.3 and 65 years old). The malignancies most commonly associated with the onset of NAEs were lung cancer (33% of all cases; n = 188/574) and melanoma (36%; n = 206/574) [24].

In a 2014 published study including 36 patients treated with blinatumomab (a BiTE), the occurrence of a *NAE* resulted in treatment discontinuation in 17% of cases. Of the six patients who experienced a *NAE*, five were

Fig. 1 Pathophysiology of immune-related neurological complications. The presumed mechanisms leading to neurological complications in the context of treatment with ICI, bispecific antibodies, and CAR T cells are shown. Abbreviations: IL, interleukin; IFN, interferon; GM-CSF, granulocyte-macrophage colony-stimulating factor; VEGF, vascular endothelial growth factor (with permission from Roth P. et al. "Neurological complications of cancerimmunotherapy." [18])

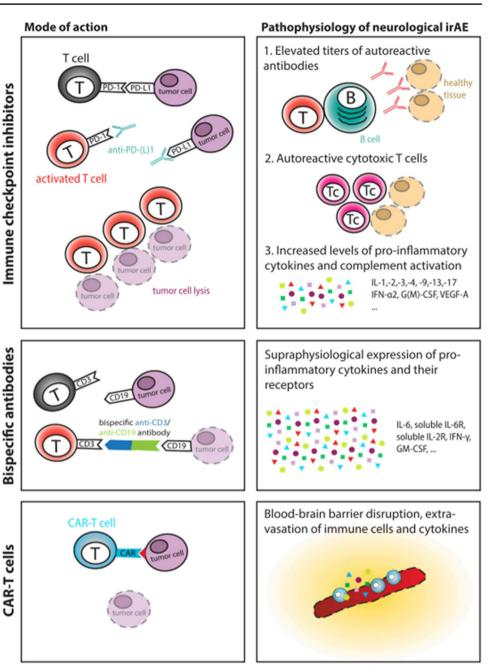

classified as having a grade 3 adverse event consisting of tremor, aphasia, confusion, seizures, or a combination thereof [25]. Other studies have shown that therapy with blinatumomab causes an overall neurological toxicity (central and peripheral) in 60% of treated patients, with an average onset time of 2 weeks. Common blinatumomabinduced *NAEs* were tremor (resting, intentional, and essential), lethargy, mental status changes (i.e., stupor and sleepiness), dizziness, seizures (mostly clonic and atonic), aphasia, hypoesthesia, trigeminal neuralgia, abducens, and facial nerve paralysis [26].

#### Central nervous system involvement

## Encephalitis

• ICIs: The overall incidence seems to be around 0.84% [27]. From a clinical review conducted in 2017 emerged that 6 out of 3763 patients treated with ICI experienced encephalitis. All of them received nivolumab (±ipilimumab) for advanced melanoma; 1 of these 6 events was fatal despite aggressive corticosteroid therapy. Of the remaining 5 cases, 4 resolved without sequelae in

5–21 days after therapy discontinuation, whereas the fifth only marginally improved after drug suspension [23]. In another study including 48,653 patients, encephalitis and/ or myelitis were reported in 250 patients (0.5%) [24]. The average age at onset varies between 58.6 and 65 years, and the mean latency between onset and death has been reported to be 60.8 days [13, 24]. In a case series of 9 patients receiving either pembrolizumab, nivolumab, or atezolizumab, the most frequently reported symptoms were confusion (78%), fever (45%), and cerebellar ataxia (33%); none of them had seizures [28].

- Blinatumomab: Its tolerability has been evaluated in a study including 189 patients treated for B-cell acute lymphoblastic leukemia in adults with minimal residual disease. The mean onset time was 2 weeks [26]. Overall, encephalopathy was reported in 10 patients (5%), aphasia in 7 (4%), mental status change in 7 (4%), seizures in 4 (2%), and hemiparesis in 2 (1%). Unfortunately, no specifics were given on the term "encephalopathy," and no further tests were performed [25, 26]. Insights on the pathogenetic mechanism are lacking. The exact pathogenetic mechanism is yet to be elucidated, but it is probably due to blinatumomab-activated T cells crossing the BBB and binding to CD19 + B cells which in turn release cytokines and disrupt the BBB [29].
- **CAR-T cell therapy**: Several *NAEs* have been observed in patients treated with CAR-T cell therapy, which can be combined under the name CRES (CAR-T cell-related encephalopathy syndrome) and include delirium, hallucinations, altered consciousness, tremors, ataxia, aphasia, myoclonus, drowsiness, and seizures. They can also cause cerebral edema, a disorder that in a few patients has proven fatal [30]. In a long-term follow-up of 53 patients with relapsed B-cell ALL, grade 2 neurotoxic effects arose in 2% of cases, grade 3 in 36%, and grade 4 in 6%, with a greater risk in patients with high disease burden (>5% blasts in bone marrow or extramedullary disease) [31]. The time at onset can vary from 1 day up to 3-4 weeks after therapeutic infusion. Toxicity is generally reversible and, in most cases, resolves spontaneously, although it may sometimes require immunosuppressive therapy and intensive care. Although the pathogenesis remains unclear, the severity of neurotoxicity correlates with that of CRS, the most common adverse effect. However, the two events do not necessarily develop simultaneously, suggesting an independent pathogenesis but with shared causative factors [30].

#### Aseptic meningitis

• **ICIs:** ICI-related aseptic meningitis seems to arise typically within the first 7 weeks of treatment and in 0.1–0.2% of patients [23, 32]. Aseptic meningitis was

most frequently observed in patients started on anti-CTLA-4 rather than anti-PD-1/PD-L1 agents and peculiarly for metastatic cutaneous melanoma rather than metastatic lung cancer. The average time-to-onset was 3 months, while the time-to-death (when occurred) was 42 days. The mean age at onset was 56.3 years [24].

#### Multiple sclerosis (MS) and demyelinating diseases

• ICIs: Considering the immune-mediated genesis of MS, it is not surprising that it may be exacerbated by ICIs therapy [33, 34]. In one case, ipilimumab was found responsible for transition from radiologically isolated syndrome (RIS) to clinically definite MS. This patient received two courses of ipilimumab 2 years apart, and after each administration, he experienced either the onset of neurological deficits or the appearance of new lesions on MRI. After treatment, his MS remained stable with IFN-b treatment [35]. The literature shows that up to 30% of patients with MS who receive treatment with ICI experience worsening of their symptoms or a new, generally mild, immunological event [34]. Garcia et al. identified 14 patients with a previous history of MS who had a relapse while receiving ICIs; the median age was 52.5 years, and the median time-to-onset of symptoms was 29 days, with rapid disease progression. The median time for symptom resolution was 8 weeks. Nivolumab was the most associated with MS (n=9), followed by ipilimumab (n = 5), pembrolizumab (n = 2), and atezolizumab (n = 1). No cases were attributed to durvalumab or avelumab [34]. Other demyelinating pathologies such as optic neuritis and transverse myelitis can manifest from weeks to months after treatment with pembrolizumab, nivolumab, and ipilimumab [36]. The causal relationship is poorly understood, but one of the proposed mechanism states that PDL-1 is expressed on astrocytes and microglia surface during inflammatory conditions and that ICIs administration, by preventing the physiological switch-off mediated by the PD-1/ PDL-1 complex, leads to an increase in inflammatory response within the CNS [36].

#### Posterior reversible encephalopathy syndrome (PRES)

• **ICIs:** Mostly nivolumab and pembrolizumab, less frequently ipilimumab. Combined therapy may increase the likelihood of PRES [37–39]. To date no systematic literature reviews have addressed the cumulative incidence of this side effect, being probably less than 1% of treated patients (Fig. 2).

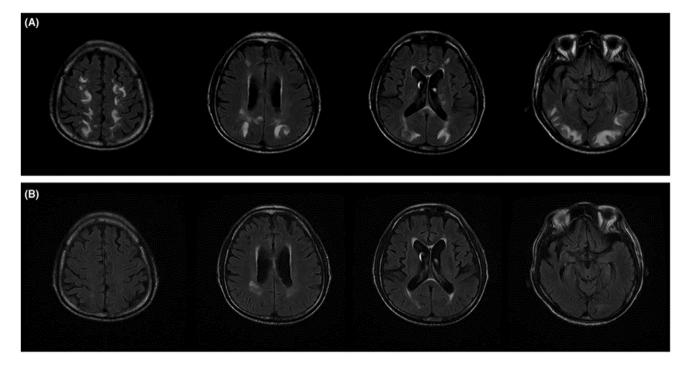

**Fig.2** ICIs-related posterior reversible encephalopathy syndrome. **A** T2 FLAIR (fluid-attenuated inversion recovery)-weighted magnetic resonance imaging showing subcortical and deep white matter high signal intensity involving both cerebral hemispheres, especially temporooccipital and high frontoparietal areas. **B** Two-week follow-up

#### Transverse myelitis

• ICIs: Liao et al. described a 62-year-old patient with a history of uveal melanoma who developed lower extremity weakness, Babinski sign, sensory level at T10 as well as intermittent urinary retention and fecal incontinence during treatment with ipilimumab. Thoracic spine MRI without contrast showed a focal T2 signal abnormality at T9-10 without swelling of the cord. All the myelopathy work-up was negative; hence, ipilimumab-related transverse myelitis was suspected, and the drug was withheld [40]. Nivolumab has recently proven to be responsible for transverse myelitis aswell [41], while pembrolizumab has been associated with a longitudinal extensive transverse myelitis resembling NMOSD on imaging [42].

## Peripheral nervous system involvement

### Myasthenia gravis (MG)

• ICIs: A 2017 study analyzed a cohort of 10,277 patients with malignancy treated with either ipilimumab or nivolumab and found 12 cases of de novo MG. All cases arose during treatment with nivolumab (nivolumab-

study showing decreased extent of high signal intensity lesions in subcortical and deep white matter of both cerebral hemispheres (with permission from Kim D. et al. "Posterior reversible encephalopathy syndrome induced by nivolumab immunotherapy for non-small-cell lung cancer". [38])

induced MG or nivo-MG), while no de novo MG was diagnosed during ipilimumab treatment. No apparent gender preference (6 men and 6 women) emerged from the analysis, and the mean onset time was between 7 and 11 weeks. Ten out of 12 nivo-MG patients had anti-acetylcholine receptor antibodies, and none had anti-MuSK. Moreover, 105 patients with idiopathic myasthenia gravis (iMG) were selected as controls, and data were compared between the two groups (nivo-MG vs iMG). The analysis showed a higher prevalence of bulbar symptoms and myasthenic crises and an overall more severe disease course assessed with the MGFA classification in patients with nivo-MG rather than iMG. Patients in the nivo-MG group also had markedly elevated creatine kinase (CK) levels, with a mean of 4.799 IU/L, suggestive of a concomitant immune-mediated polymyositis, and 3 of them were diagnosed with myocarditis due to the abrupt onset of heart failure or arrhythmias (with proven lymphocyte infiltration on cardiac muscle biopsy) [43]. A pharmacovigilance study published in 2019 highlighted other features of ICI-induced myasthenia gravis: first, it confirmed the PD-1 tendency to induce MG (197 cases) compared to CTLA-4 (14 cases) or combined therapy (17 cases); second, it reported an average ICI-induced onset time of 29 days, considerably shorter than previously thought and shorter than any other neurological side effect observed in the same study (Guillain-Barré, aseptic meningitis, and encephalitis); and third, it described MG as having the most fulminant presentation, with a nearly 20% fatality rate and a frequent association with myositis and myocarditis (16 and 10%, respectively) [24]. The suggested mechanism for MG development after ICIs administration is epitope-sharing between the tumor and the healthy tissue which leads to antibody production and cytotoxic T-cell activation toward common epitopes [44, 45].

#### **Peripheral neuropathies**

- ICIs: The incidence of peripheral neuropathies is extremely variable. Overall, ICIs induced neuropathy in less than 5% of the registered cases. Data suggest that ICI-associated neuropathy is considerably higher among patients receiving the combination of CTLA-4 and PD-1 inhibitors (1.6%) compared to patients receiving PD-1 inhibitors alone (0.3%) [46]. Among these neuropathies, we recognize small fiber neuropathy and cranial neuropathies as well as more complex immune-mediated syndromes such as Guillain-Barré-like syndrome (GBS-like, 0.1-0.25% of cases) or chronic inflammatory demyelinating polyneuropathy (CIDP) [40, 46, 47]. In a series of 19 patients receiving ipilimumab, nivolumab, pembrolizumab, and atezolizumab (either alone or in combination) and who developed neuropathies, cranial neuropathies were the most commonly reported (n=7,mostly involving the facial nerve and bilateral in 1 case), followed by non-length-dependent polyradiculoneuropathies (n = 6), small-fiber/autonomic neuropathy (n=2), sensory neuronopathy (n=1), neuralgic amyotrophy (n=1), ANCA-associated mononeuritis-multiplex (n=1), and length-dependent sensorimotor axonal polyneuropathy (n=1) [46]. Despite aggressive treatment, two cases of GBS-like syndrome were fatal. Symptoms commonly arise about a week after drug administration. The presence of mitigating factors explaining an acute onset in some patients and a chronic one in others is still a matter of debate [19, 47]. Clinically, patients present with a wide variety of symptoms ranging from acute/ chronic polyradiculo-neuropathies to meningo-radiculoneurites, cranial mononeuropathies (optic, abducens, or facial diplegia) or multi-neuropathies [19, 23, 40]. However, the incidence of peripheral neuropathy of any degree using ICIs seems to be significantly lower than with conventional chemotherapy [44].
- **Blinatumomab:** The overall incidence of neuropathy using blinatumomab is extremely low, and it is not clearly correlated with the cumulative administered dose. In a 2018 study conducted enrolling 189 patients, 7 expe-

rienced paresthesia, 6 experienced hypoesthesia, 3 had dysesthesia, 1 had facial nerve palsy, and, mostly notably, 39 patients developed tremor. Unfortunately, no specifics were given on the nature of these disturbs, and no further tests were performed in most cases [48].

#### Myositis and myocarditis

• ICIs: In one of the largest reported cohorts, the median onset of symptoms was 25 days after therapy's first course (5–87 days) [49]. Weakness involves mostly neck flexors and proximal girdle muscles, and patients only rarely require invasive ventilation due to respiratory muscles involvement [50]. Of note, oculomotor and bulbar muscles may be affected in ICIs-related myositis, mimicking MG, hence, accurate differential diagnosis is warranted to properly treat the patient [50]. As for myocarditis, in 2018, Al-Kindi and colleagues identified 250 cases of ICI-related myocarditis, half of which resulted in death (124 patients), making myocarditis the most fearsome of all ICI-related irAEs. The overall incidence of myocarditis seems to be low (0.76%), but the fatality rate is concerning. Many authors did not find any any differences between PD/PDL-1 and CTLA-4, but combined or sequential therapy may lead to an increased risk [51].

# Immunotherapy in patients with pre-existing neurological autoimmune diseases

The use of immunotherapy in patients with pre-existing autoimmune diseases (*AIDs*) is highly controversial. Experience is limited since they have been regularly excluded from clinical studies presuming that they would have been at greater risk of developing severe *NAEs*.

Abdel-Wahab et al. conducted a systematic review on this topic and gathered data on 123 patients with ICIs-treated cancer and concomitant *AIDs*. The review reported a broad range of pre-existing *AIDs*, including multiple sclerosis and myasthenia gravis. About 33% of patients with multiple sclerosis had exacerbation of symptoms, and they improved or remained stable after treatment with corticosteroids. All patients with myasthenia gravis had an adverse event, three of them had exacerbation of the disease, and the other one experienced an adverse event unrelated to his pre-existing *AID*. Adverse events improved with corticosteroids, immunoglobulin, plasmapheresis, anticholinesterase inhibitors, and/or rituximab.

Patients receiving any therapy for their *AIDs* before starting ICIs seemed to have fewer adverse events than those not receiving any treatment (59% vs. 83%) [52]. A retrospective analysis reported a patient with metastatic melanoma and an underlying NMOSD who developed a longitudinal extensive transverse myelitis with severe clinical symptoms after two doses of ipilimumab. Corticosteroids did not improve the clinical outcome [53].

In conclusion, though pre-existing *AIDs* are not an absolute contraindication for ICIs therapy, these agents may lead to their exacerbations. Clinicians should carefully assess the individual risk of each patient considering the type, severity, and activity of pre-existing *AIDs* and consider alternative treatment options, when available.

## Diagnosis

Given the wide clinical spectrum of NAEs, it is not possible to draw up a unique protocol for diagnosis, therapy, and prognosis even though the diagnostic work-up for most of NAEs differs little from their non-immunotherapy-related counterparts. Brahmer and colleagues provided a useful diagnostic algorithm for ICIs-related NAEs which could be applied also to non-ICI NAEs, at least until more specific guidelines will be approved (Table 1). Interestingly, when dealing with immunotherapy-related MG, it is always advisable to perform an electrocardiogram as a first-line screening to rule out a possible concomitant myocarditis, even in asymptomatic patients. As for ICI-related myositis, classic myositis-specific antibodies do not represent a reliable tool to confirm or exclude the diagnosis as they are often negative, but muscle biopsies demonstrating endomysial infiltration of CD68+cells expressing PD-L1 and CD8+lymphocytes expressing PD-1 as well as sarcolemmal upregulation of MHC-1 may help orienting the diagnosis [54].

# **Therapeutic strategies**

As a rule, treatment consists of symptomatic management associated with steroids and/or either IVIg or plasmapheresis in severe cases. Mild (grade 1) neurologic symptoms do not require ICIs withdrawal, and the therapy can be continued under close observation. For grade 2 (or higher) NAEs, ICIs suspension is recommended in addition to steroids administration (ranging from prednisone 0.5-1 mg/kg to 1 g of methylprednisolone for 5 days) coupled with IVIg or plasma exchange as needed, depending on severity. In addition to corticosteroids, pyridostigmine titration from 30 mg three times a day to a maximum of 120 mg four times a day can be helpful in case of myasthenia gravis. Pregabalin, gabapentin, and duloxetine can be offered to relieve neuropathic pain [55]. Meningitis or encephalitis can be treated with empirical antiviral or antibiotic therapy if the drug-induced etiology is uncertain. There is no consensus on ICI-related MS relapses, but many studies report the classic 500 mg/1 g intravenous methylprednisolone for 3–5 days as a reasonable option [33].

Tocilizumab (anti IL-6R) has anecdotally been described as useful in blinatumomab and CAR-T cell-related encephalopathy (mostly in the setting of a diffuse CRS) [16, 30].

For a complete overview on diagnostic and therapeutic management, we recommend consulting *Management of Immune-Related Adverse Events in Patients Treated with Immune Checkpoint Inhibitor Therapy: American Society of Clinical Oncology Clinical Practice Guideline* published by Brahmer et al. [55]

Lastly, there are very few available data concerning the best therapeutic strategies in patients experiencing *NAEs* in whom immunotherapy cannot be suspended. Of utmost interest, natalizumab seems to decrease CNS inflammation without compromising the immune response against the tumor so it can prove to be a valuable option for these patients [56].

## Prognosis

The prognosis is extremely variable, depending on several parameters like *NAEs*' severity (grading 1–5), the quality and the promptness of therapy administration, the patient's age, and the prior performance status. Although the available literature reports no unequivocal data, Spain et al. suggest that about 33% of patients recover with sequelae [20].

**Encephalitis** Encephalitis generally improves spontaneously after treatment suspension but it is sometimes necessary to start one of the aforementioned therapies [57]. In a pharmacovigilance study by Johnson et al., the average postencephalitis death time was 60.8 days, occurring mainly in the mixed encephalitis/aseptic meningitis cases (5 cases reported) [24]. As for blinatumomab, most cases resolved after treatment withdrawal [26].

**Aseptic meningitis** Most patients respond to corticosteroid therapy [23]. In most severe cases, the average time to death was 42 days in one study [24].

**Multiple sclerosis** In the series presented by Garcia and colleagues encompassing 14 patients, symptom resolution was reported in five patients with a median time of 8 weeks, whereas three patients experienced MS progression and two patients died. Data on the other patients were not available [34].

Transverse myelitis Several authors described transverse myelitis following treatment with ipilimumab. When

	Incidence	Time to onset	<b>Clinical features</b>	Differential diagnosis Diagnostic work-up	Diagnostic work-up	Treatment <sup>1</sup>	Prognosis
Encephalitis	-ICIs: 0.84% -Blinatumomab: 5% -CAR-T cell: grade 2: 2%, grade 3: 36% grade 4: 6%	CAR-T cell: 1–28 days	- ICIs: confusion, fever, cerebellar ataxia -CAR-T cell: hal- lucinations, altered consciousness, trem- ors, ataxia, aphasia, myoclonus, drowsi- ness and seizures	Infection; metabolic disturbances; brain metastasis; leptome- ningeal dissemina- tion; cerebrovascular infarct; intracerebral hemorrhage	-MRI head ± spine with contrast -CSF analysis -Antibodies research (Ma-2, NMDAR, anti-Hu, CASPR2, LGI1, MOG AQP4 or others as sug- gested by the clinical picture)	ICIs suspen- sion + high dose steroids ± IVIg or plasma exchange (PEX) Blinatumomab: Tocilizumab (anti IL-6R)	Generally improves spontaneously after treatment suspension
Meningitis	ICIs: 0.1–0.2%	49 days	Headache, neck stiff- ness, nausea, pho- tophobia, emesis, delirium and altered consciousness, coma	Infection; metabolic disturbances; leptomeningeal dis- semination	-MRI head ± spine with contrast -CSF analysis	High-dose steroids (rule out bacterial or viral infections prior to high dose steroids)	Generally responsive to therapy
Multiple sclerosis	30% of patients with previous MS	29 days	Relapse: worsening of symptoms or a new immunological event	Infection, metabolic disturbances	-MRI head ± spine with contrast	500 mg/1 g intrave- nous methylpredni- solone for 3–5 days	14 patients: -5 symptoms resolution -3 MS progression -2 death
PRES	ICIs: less than 1%	17 days from the last dose (10–24 days)	Headache, confusion, visual changes, seizures and focal neurological deficits associated with high blood pressure levels	Infection; metabolic disturbances; brain metastasis; leptome- ningeal dissemina- tion; cerebrovascular infarct; intracerebral hemorrhage	-MRI head ± spine with contrast -CSF analysis -Antibodies research (Ma-2, NMDAR, anti-Hu, CASPR2, LG11, MOG, AQP4 or oth- ers as suggested by the clinical picture)	ICIs suspen- sion + high dose steroids ± IVIg or PEX	Generally responsive to therapy
Transverse myelitis	Case reports for ICIs	,	Sensory/motor/bowel and bladder changes below a certain spinal cord level	Spinal metastasis; spinal cord com- pression	-MRI head ±spine with contrast -CSF analysis Blood test (B12, HIV, RPR, ANA, Ro/La, TSH, aquaporin-4 immunoglobulin G) -Antibodies (Ma-2, CASPR2, anti- Hu, LGI1, MOG, AQP4 or others as suggested by the clinical picture)	ICIs suspen- sion + high dose steroids IVIg or PEX if steroid unresponsive	Generally responsive to therapy

Incidence   Time to onset   Clinical features   Differential diagnosis   Diagnosity   Teatment <sup>1</sup> Prognosi     Neuropathies   ECIs: less than 5%   GBS: 7 days   ECIs: camial neu- proprises mall roports   Merabolic: toxic (pre- binatunomab: case polyradiculoner)   Find diagnosis   Prognosi- semination   Prognosi- caticitary; HIX   Prognosi- caticitary; HIX   Find diagnosis   Generally resi- polyradiculoner   Prognosi- caticitary; HIX   Find diagnosis   Generally resi- polyradiculoner   Ferrando- caticitary; HIX   Find diagnosis   Ferrando- find mersponsis	Table 1 (continued)							
Cfs: less than 5% GBS: 7 days Cfs: camial neu- protatives, small insumomab; case Metabolic: toxic (pre- protatives, small insum orbit case Feram datoxicene sympomatic drage Pergabalin, gabapen- sympomatic drage   Binaumomab; case postifies, small insum orbit case vious chemotherapy, postifies, small insum orbit case Metabolic: toxic (pre- protatives, small insum orbit case Pergabalin, gabapen- dia datoxicene dia datoxicene dia datoxicene dia datoxicene dia datoxicene dia metapositive consider CSF Pergabalin, gabapen- dia datoxicene dia d		Incidence	Time to onset	Clinical features	Differential diagnosis	Diagnostic work-up	Treatment <sup>1</sup>	Prognosis
ICIs: mostly29 days (49–77 days)Posis, ophthalmopa- resis, diplopia, dys- phagia, dysarthria, facial muscle weak- facial muscle weak- mess, neck, and/or respiratory muscleInherited and meta- software-Serum: Anti AChR -Pyridostigmine-High-dose steroids is PyridostigmineF9 days (49–77 days)Posis, ophthalmopa- resis, diplopia, dys- facial muscle weak- mess, neck, and/or respiratory muscleNoic myopathies; and anti-MUSK-High-dose steroids PyridostigmineF9 phagia, dysarthria, facial muscle weak- ress, neck, and/or respiratory muscleOptic myopathies; single-fiber EMG-High-dose steroids plasmapheresis, mycophenolate may econsideredF0.76%5-87 daysBilateral proximal possible muscleSteroid myopathy; other drugs-induced possible muscleCK level bionsy dupse-High-dose steroids possible muscleC0.76%5-87 daysBilateral proximal possible muscleSteroid myopathy; other drugs-induced polos wopathies; consider muscle-Minor closely if mycophenolate may bionsy drugs-induced polosy drugs-induced-High dose steroids biosy drugs-induced polosy drugs-induced polosy drugs-induced-High dose steroids biosy drugs-induced polosy drugs-induced-High dose steroids biosy drugs-induced polyHigh dose steroids biosy drugs-induced-Minor closely if mycophenolate may biosy drugs-induced biopsy drugs-induced-High dose steroids biosy drugs-induced-High dose steroids biosy drugs-induced-High dose steroids biosy drugs-induced-High dose steroids biosy drugs-induced-High dose steroids	Neuropathies	ICIs: less than 5% Blinatumomab: case reports	GBS: 7 days	ICIs: cranial neu- ropathies, small fiber neuropathy, polyradiculoneu- ropathies, sensory neuronopathy, neu- ralgic amyotrophy, ANCA-associated mononeuritis-mul- tiplex and polyneu- ropathies	Metabolic; toxic (pre- vious chemotherapy, vitamin deficits); leptomeningeal dis- semination	-ENMG -Serum: exclude diabetes, B12, folate deficiency, H1V, TSH, consider vas- culitis and autoim- mune screen consider CSF analysis -Consider MRI of the lumbar spine/roots	-Pregabalin, gabapen- tin and duloxetine as symptomatic drugs -GBS: drug suspen- sion plus steroid. PEX or IVIg if ster- oid urresponsive -Polyradiculoneuropa- thy or meningo- radiculoneuritis: corticosteroids at high doses or IVIg	Generally responsive to therapy
0.76% 5–87 days Bilateral proximal Steroid myopathy; -CK level -High dose steroids C C   0.76% 5–87 days limb weakness with inherited and meta- -ENMG -Monitor closely if <td>Myasthenic syn- dromes</td> <td>ICIs: mostly nivolumab</td> <td>29 days (49–77 days)</td> <td>Ptosis, ophthalmopa- resis, diplopia, dys- phagia, dysarthria, facial muscle weak- ness, neck, and/or respiratory muscle weakness</td> <td>Inherited and meta- bolic myopathies; toxin-induced myas- thenic syndrome (D-penicillamine, chloroquine); poly- myositis; Lambert- Eaton syndrome</td> <td>-Serum: Anti AChR and anti-MUSK antibodies -Repetitive nerve stimulation and single-fiber EMG -Spirometry -ECG</td> <td>-High-dose steroids -Pyridostigmine -If unresponsive: plasmapheresis, IVIG, azathioprine, cyclosporine, and mycophenolate may be considered</td> <td>Fatality rate: Isolated MG (16.2%); isolated myositis (20.7%); isolated myocarditis (33%) MG + Myocarditis and myositis (62.5%)</td>	Myasthenic syn- dromes	ICIs: mostly nivolumab	29 days (49–77 days)	Ptosis, ophthalmopa- resis, diplopia, dys- phagia, dysarthria, facial muscle weak- ness, neck, and/or respiratory muscle weakness	Inherited and meta- bolic myopathies; toxin-induced myas- thenic syndrome (D-penicillamine, chloroquine); poly- myositis; Lambert- Eaton syndrome	-Serum: Anti AChR and anti-MUSK antibodies -Repetitive nerve stimulation and single-fiber EMG -Spirometry -ECG	-High-dose steroids -Pyridostigmine -If unresponsive: plasmapheresis, IVIG, azathioprine, cyclosporine, and mycophenolate may be considered	Fatality rate: Isolated MG (16.2%); isolated myositis (20.7%); isolated myocarditis (33%) MG + Myocarditis and myositis (62.5%)
	Myositis	0.76%	5-87 days	Bilateral proximal limb weakness with possible muscle pain + / head drop, dyspnea, bulbar weakness, oph- thalmoparesis or bilateral ptosis	Steroid myopathy; inherited and meta- bolic myopathies; other drugs-induced myopathies(statins)	-CK level -ENMG -Consider muscle biopsy	-High dose steroids -Monitor closely if respiratory muscle weakness	CK usually normalize in all patients within 44 days after therapy discontinuation

administered after ipilimumab, corticosteroid therapy shortened the average recovery time to 2 weeks [40].

**Peripheral neuropathy** In the series by Dubey et al., corticosteroid use was associated with improvement in median modified Rankin Scale score and 70% of patients registered improvement on Inflammatory Neuropathy Cause and Treatment (INCAT) score. Rechallenge with the same ICI or switching to another ICI were both associated with a high risk of relapse [46].

AIDP and CIDP Drug suspension plus plasmapheresis or intravenous immunoglobulin (IVIg) treatment generally leads to symptom regression within weeks [40]. In patients with polyradiculoneuropathy or meningo-radiculo-neuritis with facial diplegia, symptoms improve rapidly (about 2 weeks) after high dose corticosteroids or IVIg administration [40, 56].

Myasthenia gravis and myocarditis The highest percentage of deaths was reported in patients developing myasthenic or myasthenia-like disease with concomitant heart (myocarditis) as well as muscles (myositis) involvement. In fact, as many as 62.5% of deaths (5/8) occurred in patients with both heart and muscles involvement, whereas fatal complications were rarer in patients with no myocarditis or myositis (16.2%), isolated myositis (20.7%), or isolated myocarditis (33%) [24]. Cardiac arrhythmias and acute myocardial infarction were the most common reported causes of death even in patients with no clinically obvious signs of myocarditis. These data suggest that several cases of myocarditis go underrecognized. We therefore recommend patients with ICI-related myasthenia gravis to undergo diagnostic evaluation for myocarditis and myositis using CK, troponin I level, and echocardiogram, as needed, even if asymptomatic [24].

**Myositis** Several studies report a mortality to be significantly higher in patients with ICI-related myositis rather than with idiopathic autoimmune myopathies (21.2%), while severe complications (defined as prolonged hospitalization, life-threatening event, or residual disability) occur in 49.4%. Most likely, though, these data need to be analyzed taking into account cancer-related events of other nature and several concurrent *irAEs* such as colitis, hepatitis, and, most notably, myocarditis [45]. In non-complicated cases, CK levels usually normalize in all patients after a median of 44 days of therapy discontinuation and recovery is generally good [54].

A practical overview on incidence, timing, clinical features, differential diagnosis, suggested diagnostic work-up, treatment, and prognosis is covered in Table 1 **Funding** Open access funding provided by Università degli Studi di Milano within the CRUI-CARE Agreement.

## Declarations

Conflict of interest The authors declare no competing interests.

#### Ethical approval None.

**Open Access** This article is licensed under a Creative Commons Attribution 4.0 International License, which permits use, sharing, adaptation, distribution and reproduction in any medium or format, as long as you give appropriate credit to the original author(s) and the source, provide a link to the Creative Commons licence, and indicate if changes were made. The images or other third party material in this article are included in the article's Creative Commons licence, unless indicated otherwise in a credit line to the material. If material is not included in the article's Creative Commons licence and your intended use is not permitted by statutory regulation or exceeds the permitted use, you will need to obtain permission directly from the copyright holder. To view a copy of this licence, visit http://creativecommons.org/licenses/by/4.0/.

## References

- Brahmer J, Reckamp KL, Baas P et al (2015) Nivolumab versus docetaxel in advanced squamous-cell non-small-cell lung cancer. N Engl J Med 373:123–135. https://doi.org/10.1056/nejmoa1504 627
- Hamid O, Robert C, Daud A et al (2019) Five-year survival outcomes for patients with advanced melanoma treated with pembrolizumab in KEYNOTE-001. Ann Oncol 30:582–588. https:// doi.org/10.1093/annonc/mdz011
- Moreno C, Greil R, Demirkan F et al (2019) Ibrutinib plus obinutuzumab versus chlorambucil plus obinutuzumab in first-line treatment of chronic lymphocytic leukaemia (iLLUMINATE): a multicentre, randomised, open-label, phase 3 trial. Lancet Oncol 20:43–56. https://doi.org/10.1016/S1470-2045(18)30788-5
- Borghaei H, Smith MR, Campbell KS (2009) Immunotherapy of cancer. Eur J Pharmacol 625:41–54. https://doi.org/10.1016/j. ejphar.2009.09.067
- Tsai H-F, Hsu P-N (2017) Cancer immunotherapy by targeting immune checkpoints: mechanism of T cell dysfunction in cancer immunity and new therapeutic targets. J Biomed Sci 24:35. https:// doi.org/10.1186/s12929-017-0341-0
- Jackson HJ, Brentjens RJ (2015) Overcoming antigen escape with CAR T-cell therapy. Cancer Discov 5:1238–1240. https://doi.org/ 10.1158/2159-8290.CD-15-1275
- Saxena M, van der Burg SH, Melief CJM, Bhardwaj N (2021) Therapeutic cancer vaccines. Nat Rev Cancer 21:360–378. https:// doi.org/10.1038/s41568-021-00346-0
- Krishnamurthy A, Jimeno A (2018) Bispecific antibodies for cancer therapy: a review. Pharmacol Ther 185:122–134. https://doi. org/10.1016/j.pharmthera.2017.12.002
- Kichloo A, Albosta M, Dahiya D et al (2021) Systemic adverse effects and toxicities associated with immunotherapy: a review. World J Clin Oncol 12:150–163. https://doi.org/10.5306/wjco. v12.i3.150
- Xu C, Chen Y-P, Du X-J, et al (2018) Comparative safety of immune checkpoint inhibitors in cancer: systematic review and network meta-analysis BMJ k4226 https://doi.org/10.1136/bmj. k4226

- 11. Deng C, Yang M, Jiang H et al (2021) Immune-related multipleorgans injuries following ICI treatment with tislelizumab in an advanced non-small cell lung cancer patient: a case report. Front Oncol 11:1–8. https://doi.org/10.3389/fonc.2021.664809
- Yang H, Yao Z, Zhou X et al (2020) Immune-related adverse events of checkpoint inhibitors: insights into immunological dysregulation. Clin Immunol 213:108377. https://doi.org/10.1016/j. clim.2020.108377
- Cuzzubbo S, Javeri F, Tissier M et al (2017) Neurological adverse events associated with immune checkpoint inhibitors: review of the literature. Eur J Cancer 73:1–8. https://doi.org/10.1016/j.ejca. 2016.12.001
- Thouvenin L, Olivier T, Banna G, et al (2021) Immune checkpoint inhibitor-induced aseptic meningitis and encephalitis: a case-series and narrative review Ther Adv Drug Saf 12 https:// doi.org/10.1177/20420986211004745
- Chhabra N, Kennedy J (2022) A review of cancer immunotherapy toxicity II: adoptive cellular therapies, kinase inhibitors, monoclonal antibodies, and oncolytic viruses. J Med Toxicol 18:43–55. https://doi.org/10.1007/s13181-021-00835-6
- Hu Y, Sun J, Wu Z et al (2016) Predominant cerebral cytokine release syndrome in CD19-directed chimeric antigen receptormodified T cell therapy. J Hematol Oncol 9:70. https://doi.org/ 10.1186/s13045-016-0299-5
- Josep-Maria Ribera J-M, Ferrer A, Ribera J, Genesca E (2015) Profile of blinatumomab and its potential in the treatment of relapsed/refractory acute lymphoblastic leukemia Onco Targets Ther 1567 https://doi.org/10.2147/OTT.S70524
- Roth P, Winklhofer S, Müller AMS et al (2021) Neurological complications of cancer immunotherapy. Cancer Treat Rev 97:102189. https://doi.org/10.1016/j.ctrv.2021.102189
- Dalakas MC (2018) Neurological complications of immune checkpoint inhibitors: what happens when you 'take the brakes off' the immune system. Ther Adv Neurol Disord 11:175628641879986. https://doi.org/10.1177/1756286418 799864
- Spain L, Walls G, Julve M et al (2017) Neurotoxicity from immune-checkpoint inhibition in the treatment of melanoma: a single centre experience and review of the literature. Ann Oncol Off J Eur Soc Med Oncol 28:377–385. https://doi.org/10.1093/ annonc/mdw558
- Postow MA, Sidlow R, Hellmann MD (2018) Immune-related adverse events associated with immune checkpoint blockade. N Engl J Med 378:158–168. https://doi.org/10.1056/NEJMra1703 481
- Feng S, Coward J, McCaffrey E et al (2017) Pembrolizumabinduced encephalopathy: a review of neurological toxicities with immune checkpoint inhibitors. J Thorac Oncol 12:1626–1635. https://doi.org/10.1016/j.jtho.2017.08.007
- Larkin J, Chmielowski B, Lao CD et al (2017) Neurologic serious adverse events associated with nivolumab plus ipilimumab or nivolumab alone in advanced melanoma, including a case series of encephalitis. Oncologist 22:709–718. https://doi.org/10.1634/ theoncologist.2016-0487
- Johnson DB, Manouchehri A, Haugh AM et al (2019) Neurologic toxicity associated with immune checkpoint inhibitors: a pharmacovigilance study. J Immunother Cancer 7:1–9. https://doi.org/10. 1186/s40425-019-0617-x
- 25. Topp MS, Gökbuget N, Zugmaier G et al (2014) Phase II trial of the anti-CD19 bispecific T cell–engager blinatumomab shows hematologic and molecular remissions in patients with relapsed or refractory B-precursor acute lymphoblastic leukemia. J Clin Oncol 32:4134–4140. https://doi.org/10.1200/JCO.2014.56.3247
- BLINCYTO-Blinatumomab Amgen Inc. highlights of prescribing information. www.fda.gov/medwatch (https://www.accessdata. fda.gov/drugsatfda\_docs/label/2018/125557s013lbl.pdf)

- Sato K, Mano T, Iwata A, Toda T (2019) Neurological and related adverse events in immune checkpoint inhibitors: a pharmacovigilance study from the Japanese Adverse Drug Event Report database. J Neurooncol 145:1–9. https://doi.org/10.1007/ s11060-019-03273-1
- Sanchis-Borja M, Ricordel C, Chiappa AM et al (2020) Encephalitis related to immunotherapy for lung cancer: analysis of a multicenter cohort. Lung Cancer 143:36–39. https://doi.org/10.1016/j. lungcan.2020.03.006
- Maude SL, Frey N, Shaw PA et al (2014) Chimeric antigen receptor T cells for sustained remissions in leukemia. N Engl J Med 371:1507–1517. https://doi.org/10.1056/NEJMoa1407222
- Brudno JN, Kochenderfer JN (2019) Recent advances in CAR T-cell toxicity: mechanisms, manifestations and management. Blood Rev 34:45–55. https://doi.org/10.1016/j.blre.2018.11.002
- Park JH, Rivière I, Gonen M et al (2018) Long-term follow-up of CD19 CAR therapy in acute lymphoblastic leukemia. N Engl J Med 378:449–459. https://doi.org/10.1056/nejmoa1709919
- 32. Astaras C, de Micheli R, Moura B et al (2018) Neurological adverse events associated with immune checkpoint inhibitors: diagnosis and management. Curr Neurol Neurosci Rep 18:3. https://doi.org/10.1007/s11910-018-0810-1
- Gettings EJ, Hackett CT, Scott TF (2015) Severe relapse in a multiple sclerosis patient associated with ipilimumab treatment of melanoma. Mult Scler J 21:670. https://doi.org/10.1177/13524 58514549403
- Garcia CR, Jayswal R, Adams V et al (2019) Multiple sclerosis outcomes after cancer immunotherapy. Clin Transl Oncol 21:1336–1342. https://doi.org/10.1007/s12094-019-02060-8
- Gerdes LA, Held K, Beltrán E et al (2016) CTLA4 as immunological checkpoint in the development of multiple sclerosis. Ann Neurol 80:294–300. https://doi.org/10.1002/ana.24715
- Yshii LM, Hohlfeld R, Liblau RS (2017) Inflammatory CNS disease caused by immune checkpoint inhibitors: status and perspectives. Nat Rev Neurol 13:755–763. https://doi.org/10.1038/nrneurol.2017.144
- Maur M, Tomasello C, Frassoldati A et al (2012) Posterior reversible encephalopathy syndrome during ipilimumab therapy for malignant melanoma. J Clin Oncol 30:e76–e78. https://doi.org/ 10.1200/JCO.2011.38.7886
- Kim D (2019) Posterior reversible encephalopathy syndrome induced by nivolumab immunotherapy for non-small-cell lung cancer. Clin Case Reports 7:935–938. https://doi.org/10.1002/ ccr3.2122
- Hussein HM, Dornfeld B, Schneider DJ (2017) Nivolumabinduced posterior reversible encephalopathy syndrome. Neurol Clin Pract 7:455–456. https://doi.org/10.1212/CPJ.000000000 000362
- Liao B, Shroff S, Kamiya-Matsuoka C, Tummala S (2014) Atypical neurological complications of ipilimumab therapy in patients with metastatic melanoma. Neuro Oncol 16:589–593. https://doi. org/10.1093/neuonc/nou001
- Bover M, Otero I, Yarza R (2021) Nivolumab induced immune mediated transverse myelitis in a patient with metastatic melanoma: the broad clinical spectrum of immune mediated neurologic disorders. Curr Probl Cancer Case Reports 4:100076. https://doi. org/10.1016/j.cpccr.2021.100076
- 42. Charabi S, Engell-Noerregaard L, Nilsson AC, Stenör C (2021) Case report: longitudinal extensive transverse myelitis with novel autoantibodies following two rounds of pembrolizumab Front Neurol 12 https://doi.org/10.3389/fneur.2021.655283
- Suzuki S, Ishikawa N, Konoeda F et al (2017) Nivolumab-related myasthenia gravis with myositis and myocarditis in Japan. Neurology 89:1127–1134. https://doi.org/10.1212/WNL.000000000 004359

- 44. Xu M, Nie Y, Yang Y et al (2019) Risk of neurological toxicities following the use of different immune checkpoint inhibitor regimens in solid tumors: a systematic review and meta-analysis. Neurologist 24:75–83. https://doi.org/10.1097/NRL.000000000 000230
- Solimando AG, Crudele L, Leone P, et al (2020) Immune checkpoint inhibitor-related myositis: from biology to bedside Int J Mol Sci 21 https://doi.org/10.3390/ijms21093054
- 46. Dubey D, David WS, Amato AA et al (2019) Varied phenotypes and management of immune checkpoint inhibitor-associated neuropathies. Neurology 93:e1093–e1103. https://doi.org/10.1212/ WNL.000000000008091
- 47. Zorab J (2004) Letters to the editor. J R Soc Med 97:207–208. https://doi.org/10.1177/014107680409700426
- Stein AS, Schiller G, Benjamin R et al (2019) Neurologic adverse events in patients with relapsed/refractory acute lymphoblastic leukemia treated with blinatumomab: management and mitigating factors. Ann Hematol 98:159–167. https://doi.org/10.1007/ s00277-018-3497-0
- Touat M, Maisonobe T, Knauss S et al (2018) Immune checkpoint inhibitor-related myositis and myocarditis in patients with cancer. Neurology 91:e985–e994. https://doi.org/10.1212/WNL. 000000000006124
- Haddox CL, Shenoy N, Shah KK et al (2017) Pembrolizumab induced bulbar myopathy and respiratory failure with necrotizing myositis of the diaphragm. Ann Oncol 28:673–675. https://doi. org/10.1093/annonc/mdw655
- Al-Kindi SG, Oliveira GH (2018) Reporting of immune checkpoint inhibitor-associated myocarditis. Lancet 392:382–383. https://doi.org/10.1016/S0140-6736(18)31542-3

- Abdel-Wahab N, Shah M, Lopez-Olivo MA, Suarez-Almazor ME (2018) Use of immune checkpoint inhibitors in the treatment of patients with cancer and preexisting autoimmune disease: a systematic review. Ann Intern Med 168:121–130. https://doi.org/10. 7326/M17-2073
- Kähler KC, Eigentler TK, Gesierich A et al (2018) Ipilimumab in metastatic melanoma patients with pre-existing autoimmune disorders. Cancer Immunol Immunother 67:825–834. https://doi. org/10.1007/s00262-018-2134-z
- Doughty CT, Amato AA (2019) Toxic myopathies Contin Lifelong Learn Neurol 25:1712–1731. https://doi.org/10.1212/CON. 000000000000806
- 55. Brahmer JR, Lacchetti C, Schneider BJ et al (2018) Management of immune-related adverse events in patients treated with immune checkpoint inhibitor therapy: American society of clinical oncology clinical practice guideline. J Clin Oncol 36:1714–1768. https://doi.org/10.1200/JCO.2017.77.6385
- Hottinger AF, De Micheli R, Guido V et al (2018) Natalizumab may control immune checkpoint inhibitor-induced limbic encephalitis. Neurol Neuroimmunol NeuroInflammation 5:4–6. https:// doi.org/10.1212/NXI.00000000000439
- Stone JB, DeAngelis LM (2016) Cancer-treatment-induced neurotoxicity-focus on newer treatments. Nat Rev Clin Oncol 13:92–105. https://doi.org/10.1038/nrclinonc.2015.152

**Publisher's note** Springer Nature remains neutral with regard to jurisdictional claims in published maps and institutional affiliations.