World Journal of Gastroenterology

World J Gastroenterol 2017 April 21; 23(15): 2635-2818





Contents

Weekly Volume 23 Number 15 April 21, 2017

EDITORIAL

2635 Dietary compliance in celiac disease

Freeman HJ

Is there still a role for the hepatic locoregional treatment of metastatic neuroendocrine tumors in the era of systemic targeted therapies?

Cavalcoli F, Rausa E, Conte D, Nicolini AF, Massironi S

REVIEW

2651 Hepatitis B virus infection and alcohol consumption

Iida-Ueno A, Enomoto M, Tamori A, Kawada N

2660 Endoscopic management of pancreatic fluid collections-revisited

Nabi Z, Basha J, Reddy DN

ORIGINAL ARTICLE

Basic Study

2673 Overexpression of fibrinogen-like protein 2 protects against T cell-induced colitis

Bartczak A, Zhang J, Adeyi O, Amir A, Grant D, Gorczynski R, Selzner N, Chruscinski A, Levy GA

2685 Changes in human hepatic metabolism in steatosis and cirrhosis

 $Schofield\ Z,\ Reed\ MAC,\ Newsome\ PN,\ Adams\ DH,\ G\"{u}nther\ UL,\ Lalor\ PF$

2696 Effect of *Lactobacillus rhamnosus* HN001 and *Bifidobacterium longum* BB536 on the healthy gut

microbiota composition at phyla and species level: A preliminary study

 ${\it Toscano}~M,~{\it De}~{\it Grandi}~R,~{\it Stronati}~L,~{\it De}~{\it Vecchi}~E,~{\it Drago}~L$

2705 Effects of Hwangryunhaedok-tang on gastrointestinal motility function in mice

Kim H, Kim I, Lee MC, Kim HJ, Lee GS, Kim H, Kim BJ

2716 Role of $\Delta 133p53$ isoform in NF- κB inhibitor PDTC-mediated growth inhibition of MKN45 gastric cancer

colle

Zhang HM, Sang XG, Wang YZ, Cui C, Zhang L, Ji WS

Retrospective Cohort Study

2723 Optimal treatment for Siewert type $\, \mathrm{II} \,$ and $\, \mathrm{III} \,$ adenocarcinoma of the esophagogastric junction: A

retrospective cohort study with long-term follow-up

Hosoda K, Yamashita K, Moriya H, Mieno H, Watanabe M



World Journal of Gastroenterology Volume 23 Number 15 April 21, 2017

Contents

Retrospective Study

- 2731 Colorectal and interval cancers of the Colorectal Cancer Screening Program in the Basque Country (Spain)

 Portillo I, Arana-Arri E, Idigoras I, Bilbao I, Martínez-Indart L, Bujanda L, Gutierrez-Ibarluzea I
- 2743 Performance of 18-fluoro-2-deoxyglucose positron emission tomography for esophageal cancer screening Sekiguchi M, Terauchi T, Kakugawa Y, Shimada N, Saito Y, Matsuda T
- 2750 Association of obesity with *Helicobacter pylori* infection: A retrospective study *Xu MY, Liu L, Yuan BS, Yin J, Lu QB*
- Outcomes and prognostic factors of patients with stage IB and II A pancreatic cancer according to the 8th edition American Joint Committee on Cancer criteria

Li Y, Tang CG, Zhao Y, Cao WY, Qu GF

Clinical Trials Study

2763 Patients with non-viral liver disease have a greater tumor burden and less curative treatment options when diagnosed with hepatocellular carcinoma

Mohsen W, Rodov M, Prakoso E, Charlton B, Bowen DG, Koorey DJ, Shackel NA, McCaughan GW, Strasser SI

Urinary metabolomics analysis identifies key biomarkers of different stages of nonalcoholic fatty liver disease Dong S, Zhan ZY, Cao HY, Wu C, Bian YQ, Li JY, Cheng GH, Liu P, Sun MY

Observational Study

- 2785 Age-related impairment of esophagogastric junction relaxation and bolus flow time Cock C, Besanko LK, Burgstad CM, Thompson A, Kritas S, Heddle R, Fraser RJL, Omari TI
- 2795 Endoscopic ultrasound-guided cutting of holes and deep biopsy for diagnosis of gastric infiltrative tumors and gastrointestinal submucosal tumors using a novel vertical diathermic loop

 Liu YM, Yang XJ
- 2802 Non-ALT biomarkers for markedly abnormal liver histology among Chinese persistently normal alanine aminotransferase-chronic hepatitis B patients

Cheng JL, Wang XL, Yang SG, Zhao H, Wu JJ, Li LJ

CASE REPORT

One step minilaparotomy-assisted transmesenteric portal vein recanalization combined with transjugular intrahepatic portosystemic shunt placement: A novel surgical proposal in pediatrics

Pelizzo G, Quaretti P, Moramarco LP, Corti R, Maestri M, Iacob G, Calcaterra V



Contents

World Journal of Gastroenterology Volume 23 Number 15 April 21, 2017

ABOUT COVER

Editorial board member of *World Journal of Gastroenterology*, Oya Yucel, PhD, Associate Professor, Pediatric Department, Baskent University, Istanbul Teaching and Medical Research Hospital, Istanbul 34662, Turkey

AIMS AND SCOPE

World Journal of Gastroenterology (World J Gastroenterol, WJG, print ISSN 1007-9327, online ISSN 2219-2840, DOI: 10.3748) is a peer-reviewed open access journal. WJG was established on October 1, 1995. It is published weekly on the 7th, 14th, 21st, and 28th each month. The WJG Editorial Board consists of 1375 experts in gastroenterology and hepatology from 68 countries.

The primary task of *WJG* is to rapidly publish high-quality original articles, reviews, and commentaries in the fields of gastroenterology, hepatology, gastrointestinal endoscopy, gastrointestinal surgery, hepatobiliary surgery, gastrointestinal oncology, gastrointestinal radiation oncology, gastrointestinal imaging, gastrointestinal interventional therapy, gastrointestinal infectious diseases, gastrointestinal pharmacology, gastrointestinal pathophysiology, gastrointestinal pathology, evidence-based medicine in gastroenterology, pancreatology, gastrointestinal laboratory medicine, gastrointestinal molecular biology, gastrointestinal immunology, gastrointestinal microbiology, gastrointestinal genetics, gastrointestinal translational medicine, gastrointestinal diagnostics, and gastrointestinal therapeutics. *WJG* is dedicated to become an influential and prestigious journal in gastroenterology and hepatology, to promote the development of above disciplines, and to improve the diagnostic and therapeutic skill and expertise of clinicians.

INDEXING/ABSTRACTING

World Journal of Gastroenterology (WJG) is now indexed in Current Contents. Clinical Medicine, Science Citation Index Expanded (also known as SciSearch.), Journal Citation Reports. Index Medicus, MEDLINE, PubMed, PubMed Central, Digital Object Identifier, and Directory of Open Access Journals. The 2015 edition of Journal Citation Reports released by Thomson Reuters (ISI) cites the 2015 impact factor for WJG as 2.787 (5-year impact factor: 2.848), ranking WJG as 38 among 78 journals in gastroenterology and hepatology (quartile in category Q2).

FLYLEAF

I-IX Editorial Board

EDITORS FOR THIS ISSUE

Responsible Assistant Editor: Xiang Li Responsible Electronic Editor: Fen-Fen Zhang Proofing Editor-in-Chief: Lian-Sheng Ma

Responsible Science Editor: Ze-Mao Gong Proofing Editorial Office Director: Jin-Lei Wang

NAME OF JOURNAL

World Journal of Gastroenterology

ISSN

ISSN 1007-9327 (print) ISSN 2219-2840 (online)

LAUNCH DATE

october 1, 177

FREQUENCY

Weekly

EDITORS-IN-CHIEF Damian Garcia-Olmo, MD, PhD, Doctor, Professor, Surgeon, Department of Surgery, Universidad Autonoma de Madrid; Department of General Sur-

Autonoma de Mathid, Department of General Surgery, Fundacion Jimenez Diaz University Hospital, Madrid 28040, Spain

Stephen C Strom, PhD, Professor, Department of Laboratory Medicine, Division of Pathology, Karolinska Institutet, Stockholm 141-86, Sweden

Andrzej S Tarnawski, MD, PhD, DSc (Med), Professor of Medicine, Chief Gastroenterology, VA Long Beach Health Care System, University of California, Irvine, CA, 5901 E. Seventh Str., Long Beach, CA 90822, United States

EDITORIAL BOARD MEMBERS

All editorial board members resources online at http://www.wignet.com/1007-9327/editorialboard.htm

EDITORIAL OFFICE

Jin-Lei Wang, Director
Yuan Qi, Vice Director
Ze-Mao Gong, Vice Director
World Journal of Gastnenterology
Baishideng Publishing Group Inc
7901 Stoneridge Drive, Suite 501,
Pleasanton, CA 94588, USA
Telephone: +1-925-2238242
Fax: +1-925-2238243
E-mail: editorialoffice@wignet.com
Help Desk: http://www.fopublishing.com/helpdesk
http://www.wignet.com

PUBLISHER

Baishideng Publishing Group Inc 7901 Stoneridge Drive, Suite 501, Pleasanton, CA 94588, USA Telephone: +1-925-2238242 Fax: +1-925-2238243 E-mail: bpgoffice@wjgnet.com Help Desk: http://www.f6publishing.com/helpdesk http://www.wjgnet.com

PUBLICATION DATE

April 21, 2017

COPYRIGHT

© 2017 Baishideng Publishing Group Inc. Articles published by this Open-Access journal are distributed under the terms of the Creative Commons Attribution Noncommercial License, which permits use, distribution, and reproduction in any medium, provided the original work is properly cited, the use is non commercial and is otherwise in compliance with the license.

SPECIAL STATEMENT

All articles published in journals owned by the Baishideng Publishing Group (BPG) represent the views and opinions of their authors, and not the views, opinions or policies of the BPG, except where otherwise explicitly indicated.

INSTRUCTIONS TO AUTHORS

Full instructions are available online at http://www.wjgnet.com/bpg/gerinfo/204

ONLINE SUBMISSION

http://www.f6publishing.com



Submit a Manuscript: http://www.f6publishing.com

DOI: 10.3748/wjg.v23.i15.2811

World J Gastroenterol 2017 April 21; 23(15): 2811-2818

ISSN 1007-9327 (print) ISSN 2219-2840 (online)

CASE REPORT

One step minilaparotomy-assisted transmesenteric portal vein recanalization combined with transjugular intrahepatic portosystemic shunt placement: A novel surgical proposal in pediatrics

Gloria Pelizzo, Pietro Quaretti, Lorenzo Paolo Moramarco, Riccardo Corti, Marcello Maestri, Giulio Iacob, Valeria Calcaterra

Gloria Pelizzo, Giulio Iacob, Department of Clinical, Surgical, Diagnostic and Pediatric Sciences, University of Pavia, 27100 Pavia, Italy

Gloria Pelizzo, Pediatric Surgery Unit, Ospedale dei Bambini "G. di Cristina", Istituto Mediterraneo di Eccellenza Pediatrica, 90134 Palermo, Italy

Pietro Quaretti, Lorenzo Paolo Moramarco, Unit of Interventional Radiology, Fondazione IRCCS Policlinico San Matteo, 27100 Pavia, Italy

Riccardo Corti, Radiology Department, IRCCS Policlinico San Matteo Foundation, 27100 Pavia, Italy

Marcello Maestri, Department of Surgery, IRCCS Policlinico San Matteo Foundation, 27100 Pavia, Italy

Valeria Calcaterra, Pediatric Unit, Department of Maternal and Children's Health, Fondazione IRCCS Policlinico San Matteo, 27100 Pavia, Italy

Valeria Calcaterra, Department of Internal Medicine and Therapeutics, University of Pavia, 27100 Pavia, Italy

Author contributions: Pelizzo G performed the pediatric surgical intervention and post-op management; Quaretti P and Moramarco LP performed the vascular intervention; Corti R provided radiological support; Maestri M provided surgical support; Iacob G performed the data collection; Pelizzo G and Calcaterra V designed and wrote the report; all authors contributed to revision of this manuscript.

Institutional review board statement: This case report was exempt from the Institutional Review Board standards at Fondazione IRCCS Policlinico San Matteo.

Informed consent statement: The patient's parents involved in this study gave their written informed consent authorizing use and disclosure of their protected health information.

Conflict-of-interest statement: All the authors have no conflicts of interests to declare.

Open-Access: This article is an open-access article which was selected by an in-house editor and fully peer-reviewed by external reviewers. It is distributed in accordance with the Creative Commons Attribution Non Commercial (CC BY-NC 4.0) license, which permits others to distribute, remix, adapt, build upon this work non-commercially, and license their derivative works on different terms, provided the original work is properly cited and the use is non-commercial. See: http://creativecommons.org/licenses/by-nc/4.0/

Manuscript source: Unsolicited manuscript

Correspondence to: Dr. Gloria Pelizzo, Professor, Pediatric Surgery Unit, Ospedale dei Bambini "G. di Cristina", Istituto Mediterraneo di Eccellenza Pediatrica, Via dei Benedettini, 1, 90134 Palermo, Italy. gloriapelizzo@gmail.com

Telephone: +39-91-6666007 Fax: +39-91-6666006

Received: September 22, 2016

Peer-review started: September 23, 2016

First decision: December 2, 2016 Revised: December 14, 2016 Accepted: January 17, 2017 Article in press: January 17, 2017 Published online: April 21, 2017

Abstract

Transjugular intrahepatic portosystemic shunt (TIPS) placement is a standard procedure for the treatment of portal hypertension complications. When this conventional approach is not feasible, alternative procedures for systemic diversion of portal blood have



been proposed. A one-step interventional approach, combining minilaparotomy-assisted transmesenteric (MAT) antegrade portal recanalization and TIPS, is described in an adolescent with recurrent esophageal varice bleeding and portal cavernoma (PC). A 16-yearold girl was admitted to our Unit because of repeated bleeding episodes over a short period of time due to esophageal varices in the context of a PC. A portal vein recanalization through an ileocolic vein isolation with the MAT approach followed by TIPS during the same session was performed. In the case of failed portal recanalization, this approach, would also be useful for varice endovascular embolization. Postoperative recovery was uneventful. Treatment consisting of propanolol, enoxaparin and a proton pump inhibitor was prescribed after the procedure. One month post-op, contrast enhanced computed tomography confirmed the patency of the portal and intrahepatic stent grafts. No residual peritoneal fluid was detected nor opacification of the large varices. Endoscopy showed good improvement of the varices. Doppler ultrasound confirmed the accelerated flow in the portal stent and hepatopetal flow inside the intrahepatic portal branches. Three months post-op, TIPS maintained its hourglass shape despite a slight expansion. Portal hypertension and life threatening conditions related to PC would benefit from one-step portal recanalization. MAT-TIPS is feasible and safe for the treatment of PC even in children. This minimally invasive procedure avoids or delays surgical treatment or re-transplantation when necessary in pediatric patients.

Key words: Portal cavernoma; Pediatrics; Transjugular intrahepatic portosystemic shunt; Minilaparotomy-assisted transmesenteric

© **The Author(s) 2017.** Published by Baishideng Publishing Group Inc. All rights reserved.

Core tip: We present the first successful hybrid intervention used to treat a portal cavernoma causing recurrent bleeding in a young girl: one step minilaparotomy-assisted transmesenteric anterograde portal recanalization and transjugular intrahepatic portosystemic shunt (TIPS). The combined approach allows direct varices embolization, restores hepatopetal portal flow, in turn preserving the portal stent graft patency by means of the TIPS placement. It is a minimally invasive procedure that can be utilized to avoid or delay surgical treatment or transplantation.

Pelizzo G, Quaretti P, Moramarco LP, Corti R, Maestri M, Iacob G, Calcaterra V. One step minilaparotomy-assisted transmesenteric portal vein recanalization combined with transjugular intrahepatic portosystemic shunt placement: A novel surgical proposal in pediatrics. *World J Gastroenterol* 2017; 23(15): 2811-2818 Available from: URL: http://www.wjgnet.com/1007-9327/full/v23/i15/2811.htm DOI: http://dx.doi.org/10.3748/wjg.v23.i15.2811

INTRODUCTION

Portal cavernoma (PC) is a critical condition with a risk of variceal hemorrhage in pediatric patients. Approximately 80% of patients with PC, present with at least one episode of upper gastrointestinal bleeding[1]. Cavernous transformation of the portal vein consists in the development of a network of tortuous collateral vessels that bypass the obstructed area due to chronic portal vein thrombosis (PVT) events. Slow blood flow through this tortuous network of veins, redistribution of blood, and new thromboses all contribute to increased portal vein pressure^[2-4]. In the majority of affected patients, portal hypertension may develop with esophagogastric varices, splenomegaly and even biliary abnormalities. Given the complexity and rarity of PC, different surgical techniques, such as various portosystemic shunts and gastrosplenic decompression, have been proposed to prevent and treat variceal hemorrhage, thrombosis recurrence and symptoms related to portal biliopathy^[5,6].

Minilaparotomy-assisted transmesenteric (MAT) alone for antegrade portal recanalization^[7] or combined with transjugular or transfemoral intrahepatic portosystemic shunt placement has been described as a useful technique in adults with a patent portal vein^[8,9]. This minimally invasive approach could be extended to include pediatric patients when the patency of the PC is difficult to manage. Here we present the case of a 16 year-old girl with multiple upper gastro-intestinal (GI) bleeding events due to oesophageal varices in the context of a PC, treated with a new hybrid approach.

CASE REPORT

A 16-year-old girl was admitted to the Pediatric Surgery Unit for abdominal pain and hematemesis. Her clinical history was normal until three months before, when she started experiencing GI bleeding. The girl was diagnosed in her home country as having esophageal varices and PVT in the context of a PC. There was no familial or personal history of coagulation disorders, nor was the patient cirrhotic. The only risk factor for PC, was an umbilical catheterization at birth following a pre-term emergency cesarean delivery. A first sclerotherapy treatment was done two months before the admission to our Institution and the patient was treated with propanolol.

Clinical evaluation of the patient showed normal cardiovascular parameters, blood values were as follows: (Hb 11.1 g/dL), no signs of hepatitis (negative serology for viral hepatitis) or liver abnormalities (GOT 22 mU/mL, GPT 26 mU/mL, GGT 14 mU/mL); ammonium was normal, (49 μ g/dL); no signs of cholangitis were recorded (WBC 7.7 × $10^3/\mu$ L, PCR 0.57 mg/dL, alkaline phosphatase 57 mU/mL, total bilirubin 1.93 mg/dL, direct bilirubin 0.59 mg/dL). The abdominal ultrasound examination confirmed

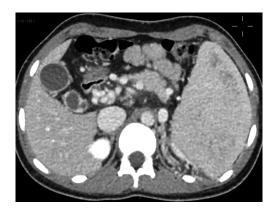

Figure 1 Axial computed tomography. Portal cavernoma, enlarged spleen, and large varices.

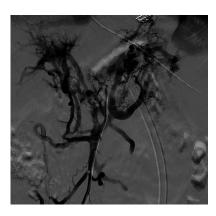

Figure 2 Trans-mesenteric portal venography. Showing patent superior mesenteric and splenic veins, large left gastric varicose veins; portal cavernoma and patent intrahepatic portal branches.

the presence of a PC, an enlarged spleen (14 cm longitudinal diameter) and no ascites. The angio CT-scan evaluation confirmed the presence of a PC involving the main portal trunk, extending 3 cm. (Figure 1), sparing the spleno-mesenteric confluence. Splenic and mesenteric venous flow were maintained through the enlarged hepatofugal left gastric vessel. The upper gastrointestinal endoscopy evidenced multiple third degree varices with bleeding cherry red spots requiring immediate treatment with endoscopical ligature.

One month later, massive upper gastrointestinal bleeding re-occurred and her hemoglobin level decreased from 12.4 to 8.4 g/dL. Considering the patient's history and the number of bleeding episodes over a short period of time, the indication for a portosystemic shunt was discussed. The multidisciplinary team, including pediatric surgeons, interventional radiologists, and pediatric gastroenterologists agreed upon the choice to perform a portal vein recanalization through ileocolic vein isolation with a MAT approach, followed by transjugular intrahepatic portosystemic shunt (TIPS) during the same session. In the case of failed portal recanalization, this approach, would also be useful for varice endovascular embolization and serve as a bridge for a delayed mesorex procedure^[10]. Prior to the

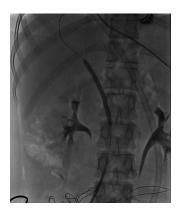

Figure 3 Minilaparotomy-assisted transmesenteric pre-dilation with 0.018' guide wire inserted 8 mm into the portal trunk after portal cavernoma recanalization with hydrophilic guide wire.

intervention, and after being informed on the nature of the intervention, the patient's parents gave written consent to endovascularly treat the PC by inserting a portal stent followed by TIPS to stop the variceal bleeding and readdress the portal flow to the liver.

Under general anesthesia, the right neck and the entire abdomen were sterilely prepared for both minilaparotomy and jugular access. A transverse minilaparotomy of the right lower abdomen and isolation of the ileocolic vein were facilitated by the insertion of a 6 Fr sheath to access the superior mesenteric vein.

Venography of the patent superior mesenteric vein with 16 mL (Visipaque 270 mgI/dL, GE, United States) nonionic contrast medium (CM) diluted with saline, confirmed the occlusion of the main trunk of the portal vein with intrahepatic portal branches (lately opacified through tiny collateral vessels), the patency of the splenic vein and an abnormal varicose gastric trunk (Figure 2).

Through a 5Fr angled catheter (Van Schie, Cook, Bloomington, United States) a 0.035' hydrophilic guide wire (Terumo, Tokyo, Japan) was gently advanced across the PC until an intrahepatic portal branch was reached. Then the hydrophilic guide wire was replaced with a 0.018' guide wire (V18, Boston Sc, United States). With the distal tip in the right portal branch, multiple dilations (6 and 8 mm in width) of the occluded portal trunk were made (Figure 3). Due to the competitive high hepatofugal flow in the gastric varices, catheterization of the varicose trunk with a 6 Fr guiding catheter was performed. Two Amplatzer plugs (S.Jude, Type III, 6 mm and 10 mm) were released under fluororscopy in the proximal part of the large varicose vein. Venography revealed the occlusion of the hepatofugal flow (Figure 4).

At this point, we proceeded with the right transjugular approach for the insertion of the intrahepatic portosystemic shunt. Once the right hepatic vein was catheterized, entry into the right portal branch was facilitated by antegrade CM flushing through the transmesenteric catheter introducer. After positioning a

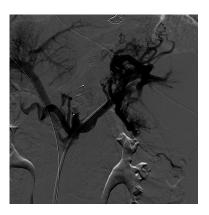

Figure 4 Venography with injection into the splenic vein after left gastric vein embolization and portal trunk pre-dilation. No residual flow in varices. Guiding catheter parallel to the safety wire in the portal trunk.

guide wire into the splenic vein, portography with a pigtail catheter was performed. After pre-dilation of the intrahepatic tract with a 6mm balloon, the patient suddenly became hypotensive. Portography revealed a minor extrahepatic leakage of the CM near the hilum (probably due to an extrahepatic puncture of the portal bifurcation).

A Viatorr stent graft (10 mm × 70 mm, Gore, Flagstaff, AZ) was promptly released into the portal vein, with the leading two centimeters of open mesh at the splenomesenteric confluence. Subsequently, a second Viatorr stent graft (10 mm × 80 mm, Gore, Flagstaff, AZ) was inserted to bridge the portal vein with the inferior vena cava. The leading portion of the open mesh was left partially overlapping with the first stent graft, paying attention to preserve the portal branch outflow. Therefore, the portal stent graft was entirely dilated to 9 mm as well as the distal overlapping portion of the transhepatic stent. The intraparenchymal tract of the liver stent graft was dilated to 6 mm, yielding an hourglass-like shape, in order to avoid shunt overflow[11]. Following stabilization of the patient's hemodynamic values, the angiography confirmed that the portal perihilar leak had been repaired.

A follow-up angiography showed rapid hepatopetal flow to the right atrium through the TIPS with preserved patency of the portal branches and no residual hepatofugal filling of the gastric varices (Figure 5). The portosystemic pressure gradient was reduced postoperatively from 22 to 12 mmHg.

After the procedure, fluoroscopy revealed a perihepatic fluid layer. The patient was hemodynamically stable. Through the minilaparotomy the peridiaphragmatic fluid was carefully cleaned. Abdominal suturing, measuring 3 cm in length, was performed with 3.0Vicryl running stitches.

Postoperative recovery was uneventful. No blood transfusion was necessary. No encephalopathy episodes were observed. The girl was discharged 15 d after the surgery. Therapy consisting of propranolol and a proton

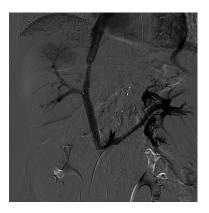

Figure 5 Follow-up angiography. Hepatopetal flow in the right portal branch. Hourglass shape of the under-dilated transjugular intrahepatic portosystemic shunt. Free fluid around the liver (before removal with suction and sponges).

pump inhibitor was prescribed for three consecutive months after the procedure. One month later, a contrast enhanced CT confirmed the patency of the portal and intrahepatic stent grafts. No residual peritoneal fluid was detected nor opacification of the large varices. The TIPS maintained its hourglass shape despite a slight expansion Figure 6A and B). The serum ammonia level was 55 μ mol/L. The upper gastrointestinal endoscopy showed good improvement of the varices, reclassified as second degree with no cherry red spots. Doppler ultrasound confirmed the accelerated flow through the portal stent with a peak systolic velocity of 34 cm/s and hepatopetal flow inside the intrahepatic portal branches.

DISCUSSION

We present the first successful treatment of PC causing recurrent gastro-esophageal varice bleeding in a young girl with a novel hybrid approach: MAT antegrade portal recanalization combined with TIPS in a single session.

Esophageal varices are the most frequent cause of upper gastrointestinal bleeding in portal hypertension. PC is a common cause of secondary portal hypertension and bleeding in non cirrhotic children^[12,13] and it is characterized by an extended network of small and extremely sinuous vessels in the hilum which compensate for the impaired hepatopetal flow, resulting from a PVT event. The causes of PVT in non cirrhotic patients can be divided into four different groups: direct injury to the portal vein and consequent thrombus formation and obstruction, as occurs in omphalitis or in umbilical catheterization; congenital malformation of the portal system associated with other cardiovascular disorders; coagulation disorders; and idiopathic PVT.

PVT clinical presentation is different in the context of acute or chronic onset and depends on the development and extent of the collateral circulation. Intestinal congestion and ischemia, with abdominal pain, diarrhea, rectal bleeding, abdominal distention, nausea, vomiting, anorexia, fever, lactacidosis sepsis, and splenomegaly

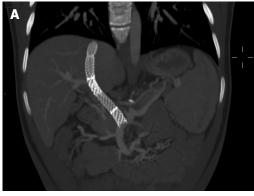

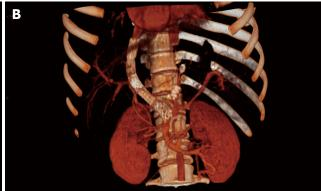

Figure 6 Computed tomography MIP multiplanar coronal reconstruction at 1 mo follow up (A and B). A: Residual waist of the TIPS stent, regular portal liver perfusion and preservation of splenic and superior mesenteric venous flow. No residual free fluid in the perihepatic space; B: Volume rendering 3D computed tomography reconstruction: varice exclusion and global perspective of the regular portal flow.

are common features of acute PVT. In contrast, chronic PVT can be completely asymptomatic or characterized by splenomegaly, pancytopenia, varices, and rarely, ascites^[5]. The abdominal ultrasound with Doppler/ power-Doppler examination is the investigation of choice in PVT diagnosis, with a sensitivity and specificity ranging between 60% and 100%^[14]. It can reveal the presence of solid, hyperechoic material in a distended portal vein or its tributaries, the presence of collateral vessels or a cavernoma. Doppler imaging can confirm the absence of flow in part or all of the vessel lumen; and, if present, a cavernomatous transformation^[15-17]. Multiphase CT, identifying characteristic changes involving the portal trunk, can confirm the diagnosis, by demonstrating numerous vascular structures in the region of the portal vein, which are enhanced during the portal venous phase, and not during the arterial phase. MRI is also a proven method for imaging the portal venous system and may be used as a complementary or alternative modality to CT.

Although spontaneous resolution of PVT has been reported in the literature, specific therapeutic management is mandatory to resolve portal vein obstruction and avoid serious complications^[18,19]. The correction of causal factors, prevention of thrombosis extension and achievement of portal vein patency are considered the goals of PVT treatment. However, in case of long standing thrombosis, the management of complications related to the appearance of portal hypertension should be considered^[20].

In adult patients, TIPS placement is considered the standard procedure for treatment of portal hypertension^[21] unresponsive to medical and endoscopic treatment. PC was initially considered a contraindication to TIPS placement. Recently, this procedure has been revisited and is now considered feasible in selected patients with portal thrombosis^[22,23]. When the conventional transjugular hepatic vein to portal vein approach is not feasible^[8,9,24,25], alternative radiological approaches as well as transhepatic, transplenic and trans-mesenteric have been described. Surgical portosystemic shunt placement for systemic diversion

of portal blood has been reported^[26].

PVT is also a complication that may occur after liver transplantation in adults and children. To improve graft survival and avoid patient compromise, a combined technique for PV recanalization, in cases of PV obstruction after liver transplantation has been described. PV recanalization is promoted through a combined approach (transhepatic and minilaparotomy) with the aim of re-establishing portal flow, which can be followed postoperatively with Doppler US evaluation. The transhepatic retrograde access in combination with a minilaparotomy is an option when percutaneous recanalization is unsuccessful, as in the case of extensive portomesenteric thrombosis^[27,28].

The TIPS-MAT combination is described in the literature, using a combination of transjugular or transfemoral access to the hepatic vein combined with transmesenteric access to the patent portal system with a minilaparotomy^[8,9]. This combination is considered a reasonable alternative to the conventional technique, particularly in patients in whom a conventional approach is technically challenging^[29]. MAT portal recanalization has been described by Matsui et al^[7]. They performed a trans-mesenteric recanalization of a thrombosed main portal trunk followed by a portal stenting in a patient with alcoholic cirrhosis. Five days post-op, a portal thrombosis abruptly occurred. The authors were obliged to recanalize the portal system from a transjugular route targeting with the needle the bare metal stent placed in the right portal branch. Finally TIPS was performed^[7].

A retrospective review of all adult patients who have undergone a MAT compared with the conventional TIPS procedure over a 6-year period showed similar shunt primary patency and technical success rates; the MAT approach, more frequently adopted in patients referred for refractory ascites, was associated with a significantly higher rate of minilaparotomy-related wound or infectious complications^[29].

In children, portosystemic shunt procedures typically lead to a decrease in portal flow over time and may impair the structure and function of the liver; which



in turn may result in long-term complications such as hepatic encephalopathy (due to hyperammonemia) or hepato-pulmonary syndrome. For this reason, selective shunts, as opposed to central portosystemic shunts, have become preferable for treating portal hypertension in the pediatric age^[30-32]. The Meso-Rex shunt procedure, first described in 1992 by de Ville de Goyet *et al*^[33] for the treatment of extrahepatic portal vein obstruction in pediatric liver transplant patients, provides more physiological relief of portal hypertension compared with porto-systemic shunts.

The one-step TIPS-MAT technique has never been described in the pediatric population nor in non cirrhotic patients with portal hypertension or PC^[34]. In our young patient with PC, the MAT recanalization of the cavernoma associated with MAT varices embolization was followed in the same session by TIPS placement. Simultaneous TIPS placement reduces early portal stent thrombosis risk^[7], and is indicated in subjects with coagulation disorders; where it decreases peripheral resistance and increases blood flow velocity in the portal system thereby permitting easy access to the portal vein for any further treatment. For instance, calibration of the TIPS diameter during the patient's lifetime could become a therapeutic option that could be applied for encephalopathy. Furthermore, a dedicated ePTFE stent graft such as Viatorr (Gore, Flagstaff, United States) ensures superior patency. This device requires advancement of a 10 Fr sheath through the target vessel and its release. It seems likely to be risky performing a portal stenting alone by transmesenteric approach with Viatorr.

In case of PV obstruction in the pediatric age, this combined approach could preserve portal flow and avoid impairment of liver function related to portosystemic shunt placement. MAT portal recanalization associated with direct varices embolization and TIPS may be considered a feasible and safe treatment for PC reducing portal hypertension and life-threating relapsing bleeding ss. It is a minimally invasive procedure and can be used to avoid or delay surgical treatment, or transplantation.

Consequently, recent experience and technical improvements encourage the application of this technique in the management of pediatric patients with non cirrhotic portal hypertension. The use of this procedure in conjunction with other strategies and techniques might be of interest for a multidisciplinary team, particularly those caring for children, in order to expand the indications for this procedure before resorting to surgery.

ACKNOWLEDGMENTS

The authors thank Dr. L. Kelly for English revision of the manuscript.

COMMENTS

Case characteristics

A 16-year-old girl was admitted to our Unit with recurrent bleeding episodes

over a short period of time due to esophageal varices and portal hypertension in the context of a portal cavernoma (PC).

Clinical diagnosis

Recurrent massive upper gastrointestinal bleeding due to esophageal varices.

Differential diagnosis

Portal hypertension in non-cirrhotic patients may result from direct injury to the portal vein and consequent thrombus formation and obstruction; congenital malformation of the portal system associated with other cardiovascular disorders, schistosomiasis, coagulation disorders, or idiopathic portal vein thrombosis (PVT).

Laboratory diagnosis

Hemoglobin level decrease from 12.4 to 8.4 g/dL, no signs of hepatitis or liver abnormalities or cholangitis, normal ammonium level, normal coagulation parameters, no thrombophilic gene mutations.

Imaging diagnosis

Angio CT-scan evaluation confirming the presence of a PC involving the main portal trunk, extending 3 cm, sparing the spleno-mesenteric confluence. Splenic and mesenteric venous flow were maintained through the enlarged hepatofugal left gastric vein. Upper gastrointestinal endoscopy evidenced multiple third degree varices with bleeding cherry red spots.

Pathological diagnosis

PC involving the main portal trunk causing huge varices.

Treatment

Minilaparotomy-assisted transmesenteric (MAT) portal vein antegrade recanalization and direct varices embolization combined in the same session with transjugular intrahepatic portosystemic shunt placement (TIPS).

Related reports

The one-step TIPS-MAT technique and direct varices embolization has never been described in the pediatric population nor in non-cirrhotic patients with portal hypertension or PC.

Term explanation

MAT recanalization of the cavernoma associated with MAT varices embolization was followed in the same session by TIPS placement. Simultaneous TIPS placement reduces early and late portal stent thrombosis risk; where it decreases peripheral resistance and increases blood flow velocity in the portal system thereby permitting easy access to the portal vein for any further treatment.

Experience and lessons

The combined approach allows direct varices embolization, restores the hepatopetal portal flow, in turn preserving the portal stent graft by means of the TIPS placement. It is a minimally invasive procedure that can be utilized to avoid or delay surgical treatment or transplantation.

Peer-review

The MAT + TIPS (one step) is a relevant procedure, which is a therapeutic option in patients with PVT.

REFERENCES

- **Zhang MM**, Pu CL, Li YC, Guo CB. Sixty-four-slice computed tomography in surgical strategy of portal vein cavernous transformation. *World J Gastroenterol* 2011; **17**: 4334-4338 [PMID: 22090790 DOI: 10.3748/wjg.v17.i38.4334]
- De Gaetano AM, Lafortune M, Patriquin H, De Franco A, Aubin B, Paradis K. Cavernous transformation of the portal vein: patterns of intrahepatic and splanchnic collateral circulation detected with



- Doppler sonography. *AJR Am J Roentgenol* 1995; **165**: 1151-1155 [PMID: 7572494 DOI: 10.2214/ajr.165.5.7572494]
- Bambini DA, Superina R, Almond PS, Whitington PF, Alonso E. Experience with the Rex shunt (mesenterico-left portal bypass) in children with extrahepatic portal hypertension. *J Pediatr Surg* 2000; 35: 13-18; discussion 18-19 [PMID: 10646766]
- 4 Gu S, Chang S, Chu J, Xu M, Yan Z, Liu DC, Chen Q. Splenoadrenal shunt: a novel alternative for portosystemic decompression in children with portal vein cavernous transformation. *J Pediatr Surg* 2012; 47: 2189-2193 [PMID: 23217874 DOI: 10.1016/ j.jpedsurg.2012.09.007]
- Wang J, Tian XG, Li Y, Zhang CQ, Liu FL, Cui Y, Liu JY. Comparison of modified percutaneous transhepatic variceal embolization and endoscopic cyanoacrylate injection for gastric variceal rebleeding. World J Gastroenterol 2013; 19: 706-714 [PMID: 23430149 DOI: 10.3748/wjg.v19.i5.706]
- 6 Amitrano L, Guardascione MA, Manguso F, Bennato R, Bove A, DeNucci C, Lombardi G, Martino R, Menchise A, Orsini L, Picascia S, Riccio E. The effectiveness of current acute variceal bleed treatments in unselected cirrhotic patients: refining short-term prognosis and risk factors. *Am J Gastroenterol* 2012; 107: 1872-1878 [PMID: 23007003 DOI: 10.1038/ajg,2012.313]
- Matsui O, Yoshikawa J, Kadoya M, Gabata T, Takashima T, Urabe T, Unoura M, Kobayashi K. Transjugular intrahepatic portosystemic shunt after previous recanalization of a chronically thrombosed portal vein via a transmesenteric approach. *Cardiovasc Intervent Radiol* 1996; 19: 352-355 [PMID: 8781159]
- 8 Rozenblit G, DelGuercio LR, Savino JA, Rundback JH, Cerabona TD, Policastro AJ, Artuso DP. Transmesenteric-transfemoral method of intrahepatic portosystemic shunt placement with minilaparotomy. J Vasc Interv Radiol 1996; 7: 499-506 [PMID: 8855525]
- 9 Rozenblit G, Del Guercio LR. Combined transmesenteric and transjugular approach for intrahepatic portosystemic shunt placement. J Vasc Interv Radiol 1993; 4: 661-666 [PMID: 8219561]
- 10 Durham JD, Kumpe DA, Van Stiegmann G, Goff JS, Subber SW, Rothbarth LJ. Direct catheterization of the mesenteric vein: combined surgical and radiologic approach to the treatment of variceal hemorrhage. *Radiology* 1990; 177: 229-233 [PMID: 2399322 DOI: 10.1148/radiology.177.1.2399322]
- Holster IL, Tjwa ET, Moelker A, Wils A, Hansen BE, Vermeijden JR, Scholten P, van Hoek B, Nicolai JJ, Kuipers EJ, Pattynama PM, van Buuren HR. Covered transjugular intrahepatic portosystemic shunt versus endoscopic therapy + β-blocker for prevention of variceal rebleeding. *Hepatology* 2016; 63: 581-589 [PMID: 26517576 DOI: 10.1002/hep.28318]
- 12 Shah OJ, Shah P, Robbani I, Mir F, Nazir P. An 18-year-old female with recurrent esophageal variceal bleeding. *Ann Saudi Med* 2009; 29: 61 [PMID: 19139624]
- 13 Qi X, Han G, Yin Z, He C, Wang J, Guo W, Niu J, Zhang W, Bai M, Fan D. Transjugular intrahepatic portosystemic shunt for portal cavernoma with symptomatic portal hypertension in non-cirrhotic patients. *Dig Dis Sci* 2012; 57: 1072-1082 [PMID: 22147244 DOI: 10.1007/s10620-011-1975-5]
- 14 Chawla Y, Duseja A, Dhiman RK. Review article: the modern management of portal vein thrombosis. *Aliment Pharmacol Ther* 2009; 30: 881-894 [PMID: 19678814 DOI: 10.1111/j.1365-2036.2009.04116.x]
- Denninger MH, Chaït Y, Casadevall N, Hillaire S, Guillin MC, Bezeaud A, Erlinger S, Briere J, Valla D. Cause of portal or hepatic venous thrombosis in adults: the role of multiple concurrent factors. *Hepatology* 2000; 31: 587-591 [PMID: 10706547 DOI: 10.1002/hep.510310307]
- 16 Kocher G, Himmelmann A. Portal vein thrombosis (PVT): a study of 20 non-cirrhotic cases. Swiss Med Wkly 2005; 135: 372-376 [PMID: 16106327]
- Belli L, Puttini M, Marni A. Extrahepatic portal obstruction: Clinical experience and surgical treatment in 105 patients. J

- Cardiovasc Surg (Torino) 1980; 21: 439-448 [PMID: 7191422]
- 18 Condat B, Pessione F, Helene Denninger M, Hillaire S, Valla D. Recent portal or mesenteric venous thrombosis: increased recognition and frequent recanalization on anticoagulant therapy. Hepatology 2000; 32: 466-470 [PMID: 10960436 DOI: 10.1053/jhep.2000.16597]
- 19 Baril N, Wren S, Radin R, Ralls P, Stain S. The role of anticoagulation in pylephlebitis. Am J Surg 1996; 172: 449-452; discussion 452-453 [PMID: 8942542]
- 20 **DeLeve LD**, Valla DC, Garcia-Tsao G. Vascular disorders of the liver. *Hepatology* 2009; **49**: 1729-1764 [PMID: 19399912 DOI: 10.1002/hep.22772]
- 21 Fidelman N, Kwan SW, LaBerge JM, Gordon RL, Ring EJ, Kerlan RK. The transjugular intrahepatic portosystemic shunt: an update. AJR Am J Roentgenol 2012; 199: 746-755 [PMID: 22997364 DOI: 10.2214/AJR.12.9101]
- Senzolo M, Burra P, Cholongitas E, Lodato F, Marelli L, Manousou P, Patch D, Sturniolo GC, Burroughs AK. The transjugular route: the key hole to the liver world. *Dig Liver Dis* 2007; 39: 105-116 [PMID: 17196894 DOI: 10.1016/j.dld.2006.06.038]
- 23 Senzolo M, Tibbals J, Cholongitas E, Triantos CK, Burroughs AK, Patch D. Transjugular intrahepatic portosystemic shunt for portal vein thrombosis with and without cavernous transformation. Aliment Pharmacol Ther 2006; 23: 767-775 [PMID: 16556179 DOI: 10.1111/j.1365-2036.2006.02820.x]
- 24 LaBerge JM, Ring EJ, Gordon RL. Percutaneous intrahepatic portosystemic shunt created via a femoral vein approach. *Radiology* 1991; 181: 679-681 [PMID: 1947081 DOI: 10.1148/ radiology.181.3.1947081]
- Fitsiori K, Tsitskari M, Kelekis A, Filippiadis D, Triantafyllou K, Brountzos E. Transjugular intrahepatic portosystemic shunt for the treatment of Budd-Chiari syndrome patients: results from a single center. *Cardiovasc Intervent Radiol* 2014; 37: 691-697 [PMID: 23860938 DOI: 10.1007/s00270-013-0697-9]
- 26 Gur I, Diggs BS, Orloff SL. Surgical portosystemic shunts in the era of TIPS and liver transplantation are still relevant. *HPB* (Oxford) 2014; 16: 481-493 [PMID: 23961811 DOI: 10.1111/hpb.12163]
- 27 Carnevale FC, Szejnfeld D, Moreira AM, Gibelli N, De Gregório MA, Tannuri U, Cerri GG. Long-term follow-up after successful transjugular intrahepatic portosystemic shunt placement in a pediatric patient with Budd-Chiari syndrome. *Cardiovasc Intervent Radiol* 2008; 31: 1244-1248 [PMID: 18756372 DOI: 10.1007/s00270-008-9400-y]
- 28 Carnevale FC, Santos AC, Seda-Neto J, Zurstrassen CE, Moreira AM, Carone E, Marcelino AS, Porta G, Pugliese R, Miura I, Baggio VD, Guimarães T, Cerri GG, Chapchap P. Portal vein obstruction after liver transplantation in children treated by simultaneous minilaparotomy and transhepatic approaches: initial experience. *Pediatr Transplant* 2011; 15: 47-52 [PMID: 21241438 DOI: 10.1111/j.1399-3046.2010.01350.x]
- 29 Jalaeian H, Talaie R, D'Souza D, Taleb S, Noorbaloochi S, Flanagan S, Hunter D, Golzarian J. Minilaparotomy-Assisted Transmesenteric-Transjugular Intrahepatic Portosystemic Shunt: Comparison with Conventional Transjugular Approach. *Cardiovasc Intervent Radiol* 2016; 39: 1413-1419 [PMID: 27272888 DOI: 10.1007/s00270-016-1385-3]
- 30 de Ville de Goyet J, Gibbs P, Clapuyt P, Reding R, Sokal EM, Otte JB. Original extrahilar approach for hepatic portal revascularization and relief of extrahepatic portal hypertension related to later portal vein thrombosis after pediatric liver transplantation. Long term results. *Transplantation* 1996; 62: 71-75 [PMID: 8693549]
- 31 de Ville de Goyet J, Martinet JP, Lacrosse M, Goffette P, Melange M, Lerut J. Mesenterico-left intrahepatic portal vein shunt: original technique to treat symptomatic extrahepatic portal hypertension. Acta Gastroenterol Belg 1998; 61: 13-16 [PMID: 9629766]
- Mitchell A, Mirza D, de Ville de Goyet J, Buckels J. Absence of the left portal vein: a difficulty for reduction of liver grafts? *Transplantation* 2000; 69: 1731-1732 [PMID: 10836391]
- de Ville de Goyet J, Clapuyt P, Otte JB. Extrahilar mesenterico-



Pelizzo G et al. One-step portal recanalization combining MAT and TIPS

- left portal shunt to relieve extrahepatic portal hypertension after partial liver transplant. *Transplantation* 1992; **53**: 231-232 [PMID:
- 34 Di Giorgio A, Agazzi R, Alberti D, Colledan M, D'Antiga
- L. Feasibility and efficacy of transjugular intrahepatic portosystemic shunt (TIPS) in children. J Pediatr Gastroenterol Nutr 2012; **54**: 594-600 [PMID: 22228077 DOI: 10.1097/ MPG.0b013e3182490c05]

P- Reviewer: Backes AN S- Editor: Yu J L- Editor: A E- Editor: Zhang FF







Published by Baishideng Publishing Group Inc

7901 Stoneridge Drive, Suite 501, Pleasanton, CA 94588, USA

Telephone: +1-925-223-8242

Fax: +1-925-223-8243

E-mail: bpgoffice@wjgnet.com

Help Desk: http://www.f6publishing.com/helpdesk

http://www.wignet.com



ISSN 1007-9327

