

*Effectiveness of extracorporeal shock wave therapy in bone marrow edema syndrome of the hip*

**Cristina d'Agostino, Pietro Romeo, Vito Lavanga, Salvatore Pisani & Valerio Sansone**

**Rheumatology International**  
Clinical and Experimental Investigations

ISSN 0172-8172

Rheumatol Int  
DOI 10.1007/s00296-014-2991-5



**Your article is protected by copyright and all rights are held exclusively by Springer-Verlag Berlin Heidelberg. This e-offprint is for personal use only and shall not be self-archived in electronic repositories. If you wish to self-archive your article, please use the accepted manuscript version for posting on your own website. You may further deposit the accepted manuscript version in any repository, provided it is only made publicly available 12 months after official publication or later and provided acknowledgement is given to the original source of publication and a link is inserted to the published article on Springer's website. The link must be accompanied by the following text: "The final publication is available at [link.springer.com](http://link.springer.com)".**

# Effectiveness of extracorporeal shock wave therapy in bone marrow edema syndrome of the hip

Cristina d'Agostino · Pietro Romeo · Vito Lavanga · Salvatore Pisani · Valerio Sansone

Received: 17 January 2014 / Accepted: 12 March 2014  
© Springer-Verlag Berlin Heidelberg 2014

**Abstract** There is no gold standard for treatment of bone marrow edema syndrome of the hip (BMESH). Usually, treatment is conservative, owing to the favorable and self-limiting prognosis. In musculoskeletal disorders, the effectiveness of extracorporeal shock wave therapy (ESWT) has been widely recognized and recent research supports its use in the treatment of the first stages of avascular osteonecrosis of the proximal femur and in other conditions where bone marrow edema is present. On this basis, we performed a prospective study to evaluate the effectiveness of ESWT in normalizing the symptoms and imaging features of BMESH. Twenty consecutive symptomatic patients underwent two treatments of high-energy ESWT and were followed-up at 2, 3 and 6 months, with a final clinical follow-up at mean  $15.52 \pm 1.91$  months. Patients underwent magnetic resonance imaging of the hip and were evaluated according to the Harris hip score. The mean improvement in HHS over the course of the study was of  $58.5 \pm 14.9$  points ( $p < 0.0001$ ), and the mean edema area reduced from  $981.9 \pm 453.2 \text{ mm}^2$  pre-treatment to  $107.8 \pm 248.1 \text{ mm}^2$  at

6 months. ESWT seems to be a powerful, non-pharmacological tool that produces rapid pain relief and functional improvement and aids the normalization of the vascular and metabolic impairments which characterize BMESH.

**Keywords** Bone marrow edema syndrome · Extracorporeal shock wave therapy · Hip · Femoral head · Conservative treatment · Magnetic resonance imaging

## Introduction

The term bone marrow edema (BME) describes a wide range of focal bone lesions of different origin and is most likely a vascular reaction to external or internal disorders [1]. Although the correlations with other diseases such as aseptic osteonecrosis, algodystrophy, trabecular microfractures and osteoporosis of pregnancy are still debated, bone marrow edema syndrome (BMES) is now an accepted clinical entity. It is typified by an “inflammatory pattern” in MRI (low signal intensity in T1-W and high signal intensity in T2-W sequences). Typical BME histological features are not marked by intra or extracellular fluid effusion, but rather depending on the etiology, by fibrosis and inflammatory infiltrate which often reflects the occurrence of pain in the affected bone segment [2, 3]. BMES usually affects the epiphyses of weight-bearing joints—hip, knee, foot and ankle—although it may manifest itself as a “migratory” BME with multiple episodes in different locations [4, 5].

The hip is the most common site of BMES. Bone marrow edema syndrome of the hip (BMESH) is a non-traumatic, disabling, painful condition, which was first described in females during the third trimester of pregnancy [6], although it is found more commonly in middle-aged

---

C. d'Agostino  
Extracorporeal Shock Wave Unit, Istituto Clinico Humanitas,  
Rozzano, Italy

P. Romeo · V. Lavanga · V. Sansone (✉)  
Istituto Ortopedico Galeazzi IRCCS, Via Riccardo Galeazzi 4,  
20161 Milan, Italy  
e-mail: valerio.sansone@unimi.it

V. Lavanga · V. Sansone  
Orthopaedic Department, Università degli Studi di Milano,  
Milan, Italy

S. Pisani  
Department of Medicine and Public Health, University  
of Insubria, Varese, Italy

men. It is also referred to as “transient osteoporosis,” “transitory demineralization” and “migratory osteolysis”—names which emphasize the transient nature of the radiologically apparent bone loss [7]. BMESH is normally spontaneously self-limiting within 4–24 months [4]; however, there is a risk of fracture due to the weakened bone architecture [8]. Progression to avascular osteonecrosis (AVN) is a rare occurrence, although it has been described in the literature [4, 9–11].

There is no gold standard for the treatment of BMESH; treatment is traditionally conservative and includes reduced weight-bearing, physical therapy, analgesics and vasoactive prostacyclin analog drugs like iloprost (IP), although some authors have even resorted to treating the condition surgically, performing a bone core decompression [4, 12, 13]. However, there is consensus regarding the importance of an early treatment to relieve pain and to avoid weakening the bone trabeculae which could potentially lead to a collapse of the subchondral bone.

Extracorporeal shock wave therapy (ESWT) has proved to be effective in treating musculoskeletal disorders due to its angiogenic, analgesic and anti-inflammatory effects [14–18]. Clinical trials also highlight their effectiveness in treating the early stages of AVN, reducing the bone edema and pain [19–21]. Moreover, recent experimental studies have shown the beneficial effect of shock waves (SW) on the metabolic processes which regulate bone homeostasis, with induction of bone formation in healthy bone and reduction in bone loss in osteoporosis [22, 23]. On this basis, we hypothesized that SW could be effective in the treatment of BMESH, accelerating the resolution of the bone edema and thus relieving the pain. The aim of this prospective study was to evaluate the effectiveness of ESWT in relieving pain and normalizing the MRI appearance of BMESH.

## Materials and methods

From January to June 2012, twenty consecutive patients (12 male, 8 female), aged from 34 to 55 (mean 43.23 years), underwent high-energy shock wave treatment for symptomatic BMESH. All cases were classified according to the Association Research Circulation Osseous (ARCO) staging system [24]. The inclusion criterion for the study was a classification of ARCO stage I on MR images: BME and joint effusion without necrosis. Exclusion criteria were BME with any finding of avascular necrosis (demarcation) or advanced osteoarthritis (Ahlback's grade 3 or 4 [25]). Patients who had received any previous treatment were also excluded, along with those who had contraindications for ESWT. The average time period between the onset of symptoms and the beginning of treatment was 4.2 weeks (range 4–7 weeks). Informed consent was obtained from

each patient, and the study was approved by the scientific review board of our institution.

All patients were evaluated by a single examiner according to the Harris hip score (HHS), which includes pain, ability to walk unaided, autonomy in daily activities and range of motion. HHS was assessed before treatment (t0), at 2 months (t1), 3 months (t2) and 6 months (t3) post-treatment). Prior to the writing of this report (mean  $15.52 \pm 1.91$  months), a final clinical visit was performed, and HHS was again assessed. All the patients also underwent a hip MRI examination pre-treatment and at the second and sixth month post-treatment. An experienced radiologist calculated the edema area on the resulting films using the Sectra PACS software (Linköping, Sweden).

The therapeutic protocol consisted of two sessions of shock wave therapy, 48 h apart, using a shock wave electromagnetic source [Modulith SLK Storz Medical, Switzerland] fitted with a double ecographic and radiographic pointing device. Each treatment consisted of 4,000 shots at high-energy level, with mean energy flux density (EFD) value of  $0.5 \text{ mJ/mm}^2$  (range  $0.4\text{--}0.6 \text{ mJ/mm}^2$ ). Partial weight-bearing (two crutches) was prescribed for 30 days after treatment.

## Statistical analysis

The mean and standard deviations (SD) were calculated for the HHS values at each of the five time points (t0 through to t3 and final follow-up). The mean change and SD in HHS were calculated between each set of results, and the statistical significance calculated using the Student's *t* test.

## Results

The treatment was well tolerated, and none of the patients experienced side effects. All patients showed a dramatic improvement in HHS at t1 (2 months post-treatment), and almost all patients continued to improve over the follow-up period (Table 1). The mean improvement in HHS over the course of the study was of  $58.5 \pm 14.9$  points (range  $31.2\text{--}81.5$ ,  $p < 0.0001$ ). The mean improvements were strongly statistically significant between t0 and t1 and between t1 and t2 ( $p < 0.0001$ ) and less significant between t2 and t3 ( $p < 0.01$ ). The mean improvement was not significant between 6 months (t3) and final follow-up.

The MRI findings demonstrated the progressive regression of the BME (Figs. 1, 2). Pre-treatment, the mean edema area of the cohort was  $981.9 \pm 453.2 \text{ mm}^2$ . The largest improvement was seen at t1, when the mean edema area had more than halved, to  $469.5 \pm 306.8 \text{ mm}^2$ . At the final MRI examination at t3, the mean edema area had reduced

**Table 1** Harris hip scores: pre-treatment (t0), 2 months (t1), 3 months (t2), 6 months (t3), and at final follow-up

Patient no.	HHS at t0	HHS at t1	HHS at t2	HHS at t3	HHS at final follow-up*
1	69	93	99	100	100
2	45	92	96	92	94
3	46	97	98	100	100
4	32	86	97	100	100
5	11	77	85	96	92
6	65	86	100	100	100
7	20	69	91	96	92
8	30	85	86	94	93
9	24	73	85	86	100
10	65	95	90	95	90
11	38	76	92	96	98
12	24	62	90	86	90
13	31	82	89	86	88
14	48	83	92	96	100
15	25	77	89	96	93
16	42	95	96	100	100
17	15	60	91	95	92
18	29	72	92	95	92
18	39	82	88	100	100
20	43	82	88	95	97
Mean ± std. dev	39.08 ± 19.66	81.28 ± 10.8	91.76 ± 4.49	95.06 ± 4.53	95.55 ± 4.29

\* Final follow-up performed at mean 15.52 ± 1.9 months. HHS rounded to nearest whole number

**Fig. 1** Pre- and 6 months post-treatment T1-weighted images showing the normalization of a large bone marrow edema of the left femoral head, in a 47-year-old male patient. The circle marks the edema



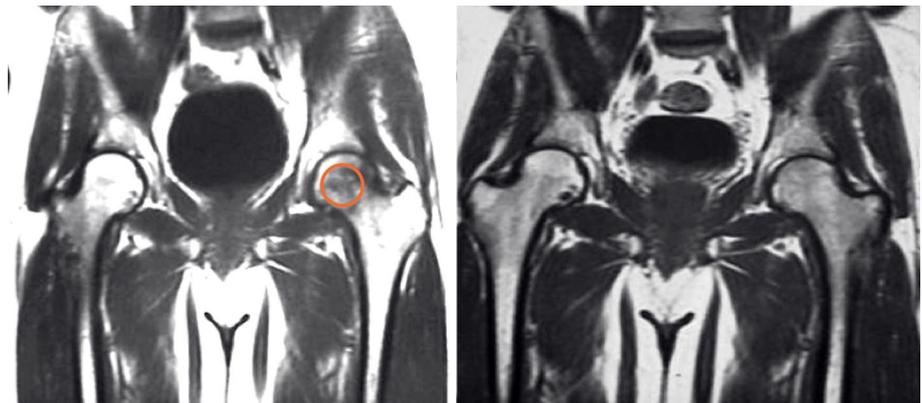

**Fig. 2** Pre- and 6 months post-treatment T2-weighted images of the same patient



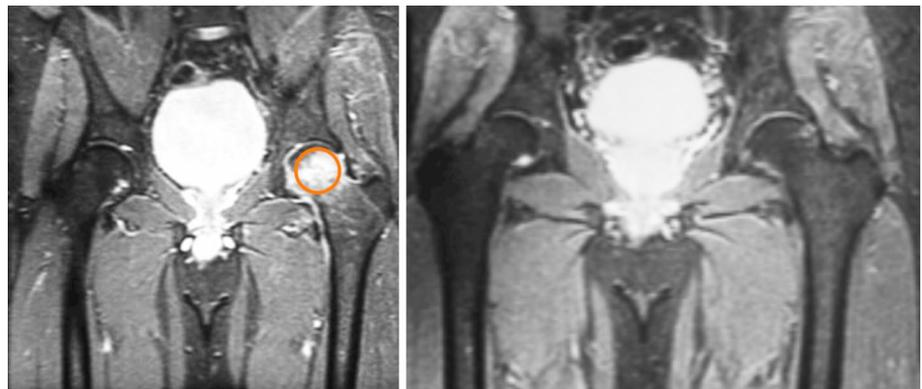

to  $107.8 \pm 248.1 \text{ mm}^2$ . These reductions were highly statistically significant at both time points ( $p > 0.0001$ ).

## Discussion

There is still debate regarding the pathogenesis and implications of BME, and this is reflected in the lack of a gold standard in the treatment of this condition. The rationale for using ESWT to treat BME originates from the analysis of the recent discoveries about the mechanism of action of SW on musculoskeletal tissues, and the clinical results reported in other conditions that have similar features to BMESH. SW have already been used in the treatment of osteonecrosis of the femoral head and have been shown to reduce the extension of the necrotic area and avoid further bone collapse. Therefore, it is possible that SW may significantly delay the need for a total hip replacement. Furthermore, SW induce a significant reduction in the extent of the BME and of the associated pain [19–21, 26, 27]. The main mechanism by which SW act on tissues, even if still not completely understood, is probably a neo-angiogenic effect, mediated by several specific factors which include nitroxide (NO). This is a vasoactive molecule produced by endothelial resident cells via endothelial NO-synthase (eNOS), and it is widely expressed in both marrow stromal cells and in cells of bone lineage [17, 28]. The link between NO activity and bone homeostasis is probably due also to the abundance of endothelial cells of the bone marrow stroma. In bone healing, the stimulus on new vessel ingrowth improves blood supply and initiates tissue regeneration [15]. NO acts also as a powerful inhibitor of bone resorption and causes rapid detachment and contraction of osteoclasts, while inducing a simultaneous activation of the osteoblasts [29, 30]. It also regulates the receptor activator of nuclear factor kappa-B ligand versus osteoprotegerin ratio (RANKL/OPG) promoting the differentiation of monoblastic precursors into the osteoclastic lineage. Experimental studies confirm the role of NO derived organic nitrates, including nitroglycerin, in limiting the bone loss associated with estrogen deficiency [31]. SW also stimulate osteoblasts and periosteal cells and induce the osteogenic differentiation of mesenchymal stem cells [32, 33]. Furthermore, SW significantly increase the production of osteocalcin, C-terminal procollagen type I (bone matrix deposition marker) and of several growth factors [22]. A noticeable increase in vascular endothelial growth factor (VEGF), transforming growth factor (TGF-Beta1), bone morphogenetic protein (BMP-2), von Willebrand factor (vWF) and alkaline phosphatase (ALP) was found in peripheral blood of patients treated with SW for non-unions and AVN of the femoral head [16, 34].

In addition to these stimulating biochemical effects, recent research emphasizes the direct role of SW on bone modeling and remodeling. In a preliminary in vitro study, Tamma et al. [22] showed that the acoustic pulse increases the proliferation and the differentiation of osteoblasts and that it reduces the production of pro-osteoclastogenic factors. Furthermore, experimental studies showed that bone microarchitecture can be affected by SW. Unfocused ESWT was effective in inducing bone formation in healthy bone, whereas in osteoporotic bone it reduced bone loss, indicating that ESWT might be useful for the treatment of osteopenia and osteoporosis [23]. In addition, previous clinical experience in AVN of the femoral head and of the lunate verified a strong correlation between ESWT and the regression of marrow edema and of pain [19, 35]. On the basis of this scientific evidence, we decided to use ESWT for addressing the vascular and metabolic disorders that characterize BMESH, “resetting” the mechanisms that govern the bone homeostasis.

We observed a quick positive response to the therapy. The most marked clinical improvement occurred at 2 months post-treatment, where the mean HHS values were significantly higher than those recorded pre-treatment ( $p < 0.001$ ). At this point, all patients had already regained a significant level of autonomy in their daily lives with a marked reduction in pain, which corresponded with the progressive normalization of MRI features. From 3 to 6 months post-treatment, the improvement in scores was more gradual, but still statistically significant with a gain of 10.6 points ( $p < 0.001$ ) at t2 and of 3.35 points ( $p < 0.01$ ) at t3. Although the area of edema on MRI had not disappeared in all cases, the functional results were all good or excellent. In ACL ruptures of the knee, it has been shown that the edema or bone bruise is not always linked to pain [36, 37], and it has been described that MRI abnormalities may take up to 16 months before resolution [37].

Our results compare favorably with the most effective forms of treatment that have been developed recently. These include vasoactive drugs, biphosphonates, bone core decompression and the anabolic agent teraparotide. In a study investigating the efficacy of infusions of iloprost for treating BMESH, Aigner et al. [13] reported an improvement in HHS from 64.7 points to 97 points 3 months after treatment, while Disch et al. [38] observed an increase from 56.5 points pre-treatment to 78.2 at 4 weeks and 80.5 points at 12 weeks. Jager et al. [39] showed an improvement in HHS from 52 to 79 points at mean 33 months. With regard to MR imaging, iloprost treatment produced the conversion to ARCO 0 in 33 of 42 patients at 6 months [39]. In Meizer et al.'s [40] series, in the MR images of 7 of the 27 patients, there was either no improvement or indeed deterioration.

The literature regarding the use of bisphosphonates mostly relates to their role in the treatment of AVN. Reports that demonstrate their success in treating the clinical and MRI features of BMESH concern either single case studies or report diverse anatomic sites. Nevertheless, some larger cohorts have been reported. Varenna et al. [41] reported 15 patients treated with intravenous pamidronate; clinical symptoms resolved in 2 months and the MRI features of BME normalized after 3 months. In another study, the BME was resolved on MRI at 6 months in the 8 cases studied [42]. Teriparatide, a treatment for osteoporosis, has also been shown to resolve BMESH 1 month after treatment [43].

With regard to core decompression, Aigner et al. [13] reported an improvement in HHS of 53.7 points pre-treatment to 95.1 at 3 months. Hofmann et al. [44] reported that at 33 months post-decompression, mean HHS in ten cases had improved from 48 to 98, and on MRI at 3 months post-operative, there was resolution of the BME in all eight of the patients examined. Another study reported that on MRI at 6 months, the BMESH features of 20 out of 20 hips had normalized, with a mean HHS of 93.7 [12]. Elsewhere, core decompression was shown to normalize MRI findings at 3 months, although only six patients were studied [45].

Although the results of the various current conservative treatments are similar to those observed in our study, it is important to note that ESWT is a simple, non-invasive treatment that does not require the assumption of pharmacological drugs, thus avoiding the reported potential side effects [38, 46]. Our treatment protocol required only two short treatments as opposed to the often time-consuming extended treatments proposed above.

We hypothesize that the early clinical response to high-energy dose treatment may be due to the direct, non-enzymatic production of NO as experimentally observed in vitro with high-energy values [17]. The close anatomical and functional links between vascular elements, marrow stromal and active bone cells may explain the positive effects of SW on bone metabolism. The production of NO induced by the acoustic stimulus would be the keystone of this result because of its dose-dependent, multiple action on both endothelial and bone cells. It seems to address both the vascular and metabolic impairment that distinguishes BME, acting as a sort of “reset mechanism.”

We are aware that a weakness of this study is the lack of a control group. However, this was a retrospective study that reports our initial experience with the use of ESWT for treating BMESH, and in the absence of a gold standard treatment, we wished to test whether our rationale for its efficacy was valid. We believe that this experience might form the basis for future prospective controlled studies.

To our knowledge, this is the first study to describe the use of SW in BMESH. Our results show that ESWT is

effective, bringing a swift clinical improvement, followed by a progressive normalization of the MRI appearance. Consequently, it seems possible that it might also prevent the, admittedly rare, development to AVN of the femoral head. Furthermore, ESWT is a non-invasive technique that is well tolerated and with no side effects. Nevertheless, further controlled studies, with different treatment protocols in terms of number of shots, energy level and frequency employed, and the number of treatments, are needed to establish the optimal regimen.

## References

- Blum A, Roch D, Loeuille D, Lousi M, Bath T, Lecoeq S, Witte Y (2009) L'oedema medullaire: definition, valeur diagnostique et pronostique. *J Radiol* 90:1789–1811
- Koo KH, Ahn IO, Kim R et al (1999) Bone marrow edema and associated pain in early stage osteonecrosis of the femoral head: prospective study with serial MR images. *Radiology* 213(3):715–722
- Koo KH, Ahn IO, Song HR, Kim SY, Jones JP Jr (2002) Increased perfusion of the femoral head in transient bone marrow edema syndrome. *Clin Orthop Relat Res* 402:171–175
- Hofmann S (2005) The painful bone marrow edema syndrome of the hip joint. *Wien Klin Wochenschr* 117(4):111–120
- Vande Berg BC, Lecouvert FE, Koutassisoff S, Simoni P, Malghem J (2008) Bone marrow edema of the femoral head and transient osteoporosis of the hip. *Eur J Radiol* 67:68–77
- Curtiss PH, Kincaid WE (1959) Transitory demineralization of the hip in pregnancy. *J Bone Jt Surg Am* 41-A:1327–1333
- Plenk H Jr, Hofmann S, Eschberger J et al (1997) Histomorphology and bone morphometry of the bone marrow edema syndrome of the hip. *Clin Orthop Relat Res* 334:73–84
- Guardiano SA, Katz J, Schwartz AM, Brindle K, Curiel R (2004) Fracture complicating the bone marrow edema syndrome. *J Clin Rheumatol* 10:269–274
- Guerra JJ, Steinberg ME (1995) Distinguishing transient osteoporosis from avascular necrosis of the hip. *J Bone Jt Surg Am* 77:616–624
- Hayes CW, Balkissoon AA (1996) Magnetic resonance imaging of the musculoskeletal system. II. The hip. *Clin Orthop* 322:297–309
- Radke S, Kenn W, Eulert J (2004) Transient bone marrow edema syndrome progressing to the avascular necrosis of the hip—a case report and a review of the literature. *Clin Rheumatol* 23:83–88
- Radke S, Rader C, Kenn W, Kirschner S, Walther M, Eulert J (2003) Transient marrow edema syndrome of the hip: results after core decompression. A prospective MRI-controlled study in 22 patients. *Arch Orthop Trauma Surg* 123:223–227
- Aigner N, Petje G, Schneider W et al (2005) Bone marrow edema syndrome of the femoral head: treatment with the prostacyclin analogue iloprost vs core decompression. An MRI-controlled study. *Wien Klin Wochenschr* 117(4):130–135
- Ogden JA, Tóth-Kischkat A, Schultheiss R (2001) Principles of shock wave therapy. *Clin Orthop Relat Res* 387:8–17
- Wang FS, Yang KD, Kuo YR et al (2003) Temporal and spatial expression of bone morphogenetic proteins in extracorporeal shock wave-promoted healing of segmental defect. *Bone* 32:387–396
- Wang CJ, Yang YJ, Huang CC (2011) The effects of shock-wave on systemic concentrations of nitric oxide level,

- angiogenesis and osteogenesis factors in hip necrosis. *Rheumatol Int* 31(7):871–877
17. Mariotto S, Carcereri de Prati A, Cavalieri E et al (2009) Extracorporeal shock wave therapy in inflammatory diseases: molecular mechanism that trigger anti-inflammatory action. *Curr Med Chem* 16:2366–2372
  18. Romeo P, d'Agostino MC, Lazzarini A, Sansone VC (2011) Extracorporeal shock wave therapy in pillar pain after carpal tunnel release: a preliminary study. *Ultrasound Med Biol* 37(10):1603–1608
  19. Wang CJ, Wang FS, Huang CC, Yang KD, Weng LH, Huang HY (2005) Treatment for osteonecrosis of the femoral head: comparison of extracorporeal shock waves with core decompression and bone-grafting. *J Bone Jt Surg Am* 87(11):2380–2387
  20. Wang CJ, Wang FS, Ko JY et al (2008) Extracorporeal shock-wave therapy shows regeneration in hip necrosis. *Rheumatology* 47(4):542–546
  21. Vulpiani MC, Vetrano M, Trischitta D et al (2012) Extracorporeal shock wave therapy in early osteonecrosis of the femoral head: prospective clinical study with long-term follow-up. *Arch Orthop Trauma Surg* 132(4):499–508
  22. Tamma R, Dell'Endice S, Notarnicola A et al (2009) Extracorporeal shock waves stimulate osteoblastic activities. *Ultrasound Med Biol* 35(12):2093–2100
  23. Van Der Jagt OP, Van Der Linden JC, Shaden W et al (2009) Unfocused extracorporeal shock wave therapy as potential treatment for osteoporosis. *J Orthop Res* 27(11):1528–1533
  24. Gardeniers JWM (1992) A new international classification of osteonecrosis of the ARCO Committee on terminology and classification. *J Jpn Orthop Assoc* 66:18–20
  25. Ahlback S (1968) Osteoarthritis of the knee. A radiographic investigation. *Acta Radiol Diagn (Stockh) Suppl* 277:7–72
  26. Ludwig J, Lauber S, Lauber HJ, Dreisilker U, Raedel R, Hotzinger H (2001) High-energy shock wave treatment of femoral head necrosis in adults. *Clin Orthop Relat Res* 387:119–126
  27. Lin PC, Wang CJ, Yang KD, Wang FS, Ko JY, Huang CC (2006) Extracorporeal shockwave treatment of osteonecrosis of the femoral head in systemic lupus erythematosus. *J Arthroplast* 21(6):911–915
  28. Gotte G, Amelio E, Russo S et al (2002) Short time non-enzymatic nitric oxide synthesis from L-arginine and hydrogen peroxide induced by shock waves treatment. *FEBS Lett* 520(1–3):153–155
  29. Silverton S (1994) Osteoclast radicals. *J Cell Biochem* 56(3):367–373
  30. Brandi ML, Hukkanen M, Umeda T et al (1995) Bidirectional regulation of osteoclasts function by nitric oxide synthase isoforms. *Proc Natl Acad Sci USA* 92(7):2954–2958
  31. Hukkanen M, Platts LA, Lawes T et al (2003) Effect of nitric oxide donor nitroglycerin on bone mineral density in a rat model of estrogen deficiency-induced osteopenia. *Bone* 32(2):142–149
  32. Martini L, Giavaresi G, Fini M et al (2003) Effect of extracorporeal shock wave therapy on osteoblastlike cells. *Clin Orthop Rel Res* 413:269–280
  33. Tam KF, Cheung Wing H, Lee K, Qin L, Leung KS (2005) Delayed stimulatory effect of low-intensity shockwaves on human periosteal cells. *Clin Orthop Relat Res* 438:260–265
  34. Wang CJ, Yang KD, Ko JY, Huang CC, Huang HY, Wang FS (2009) The effects of shockwave on bone healing and systemic concentrations of nitric oxide (NO), TGF-beta1, VEGF and BMP-2 in long bone non-unions. *Nitric Oxide* 20(4):298–303
  35. D'Agostino C, Romeo P, Amelio E, Sansone V (2011) Effectiveness of ESWT in the treatment of Kienböck's disease. *Ultrasound Med Biol* 37(9):1452–1456
  36. Szkopek K, Warming T, Neergaard K, Jørgensen HL, Christensen HE, Krosgaard M (2012) Pain and knee function in relation to degree of bone bruise after acute anterior cruciate ligament rupture. *Scand J Med Sci Sports* 22(5):635–642
  37. Boks SS, Vroegindewij D, Koes BW, Hunink MG, Bierma-Zienstra SM (2006) Follow-up of occult bone lesions detected at MR imaging: systematic review. *Radiology* 238:853–862
  38. Disch AC, Matziolis G, Perka C (2005) The management of necrosis-associated and idiopathic bone-marrow oedema of the proximal femur by intravenous iloprost. *J Bone Jt Surg Br* 87(4):560–564
  39. Jager M, Tillman FP, Thornill TS et al (2008) Rationale for prostaglandin I<sub>2</sub> in bone marrow edema—from theory to application. *Arthritis Res Ther* 10(5):R120
  40. Meizer R, Meraner D, Meizer E, Radda C, Landsiedl F, Aigner N (2009) Outcome of painful bone marrow edema of the femoral head following treatment with parenteral iloprost. *Indian J Orthop* 43(1):36–39
  41. Varenna M, Zucchi F, Binelli L, Failoni S, Gallazzi M, Sinigaglia L (2002) Intravenous pamidronate in the treatment of transient osteoporosis of the hip. *Bone* 31(1):96–101
  42. Emad Y, Ragab Y, El-Shaarawy N, Rasker JJ (2012) Transient osteoporosis of the hip, complete resolution after treatment with alendronate as observed by MRI description of eight cases and review of the literature. *Clin Rheumatol* 31:1641–1647
  43. Fabbriani G, Pirro M, Manfredelli MR et al (2012) Transient osteoporosis of the hip: successful treatment with teriparatide. *Rheumatol Int* 32:1367–1370
  44. Hofmann S, Engel A, Neuhold A, Leder K, Kramer J, Plenk H Jr (1993) Bone-marrow oedema syndrome and transient osteoporosis of the hip. An MRI-controlled study of treatment by core decompression. *J Bone Jt Surg Br* 75(2):210–216
  45. Calvo E, Fernandez-Yruegas D, Alvarez L (2000) Core decompression shortens the duration of pain in bone marrow oedema syndrome. *Int Orthop* 24:88–91
  46. Assaf AT, Smeets R, Riecke B, Weise E, Gröbe A, Blessmann M, Steiner T, Wikner J, Friedrich RE, Heiland M, Hoelzle F, Gerhards F (2013) Incidence of bisphosphonate-related osteonecrosis of the jaw in consideration of primary diseases and concomitant therapies. *Anticancer Res* 33(9):3917–3924