Correction to: ATM Germline-Mutated Gastroesophageal Junction Adenocarcinomas: Clinical Descriptors, Molecular Characteristics, and Potential Therapeutic Implications

This is a correction to: Tony El Jabbour, MD, Maksym Misyura, PhD, Darren Cowzer, MD, Michal Zimmermann, PhD, Victoria Rimkunas, PhD, Antonio Marra, MD, Fatemeh Derakhshan, MD, PhD, Pier Selenica, BSc, Megan Parilla, MD, Jeremy S Setton, MD, Ozge Ceyhan-Birsoy, PhD, Yelena Kemel, MS, Amanda Catchings, MS, Megha Ranganathan, MS, Geoffrey Y Ku, MD, Yelena Y Janjigian, MD, Michael Zinda, PhD, Maria Koehler, MD, PhD, Zsofia Stadler, MD, Jinru Shia, MD, Jorge S Reis-Filho, MD PhD, Diana Mandelker, MD, PhD, ATM Germline-Mutated

Gastroesophageal Junction Adenocarcinomas: Clinical Descriptors, Molecular Characteristics, and Potential Therapeutic Implications, JNCI: Journal of the National Cancer Institute, Volume 114, Issue 5, May 2022, Pages 761–770, <https://doi.org/10.1093/jnci/djac024>

In the originally published version of this manuscript, the incorrect version of Figure 1 was inadvertently included. The correct version of the figure is:



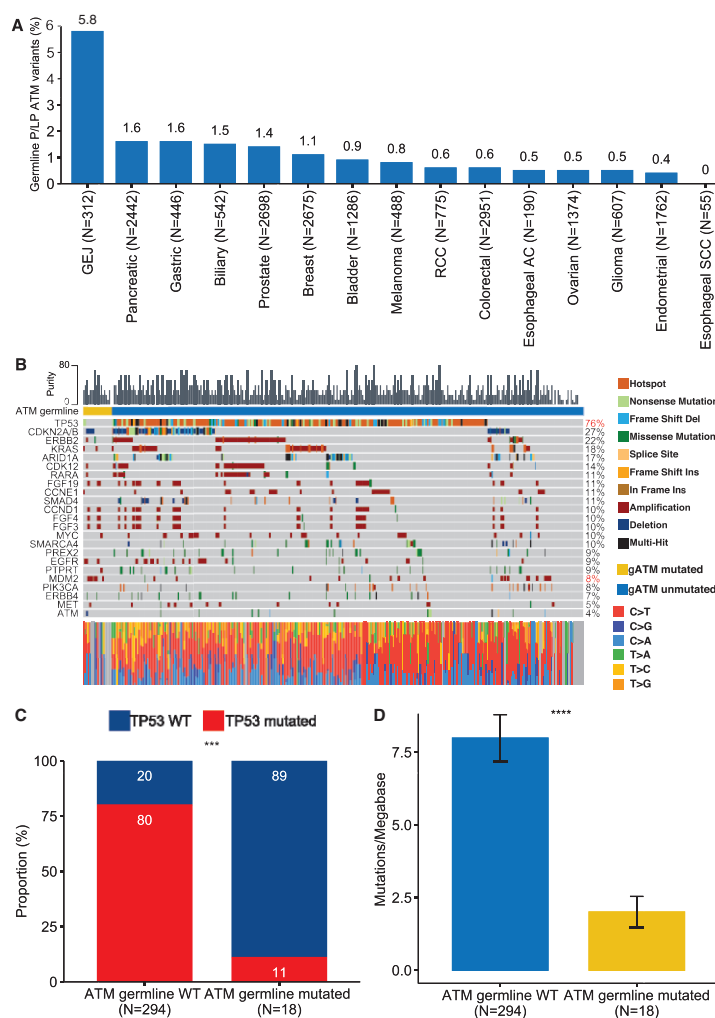

This error has been corrected online.