#### DOI: 10.1111/dth.15496

## CORRESPONDENCE





# Reply to "New-onset bullous pemphigoid after inactivated Covid-19 vaccine: Synergistic effect of the Covid-19 vaccine and vildagliptin"

To the Editor.

We read with interest the report "New-onset bullous pemphigoid after inactivated Covid-19 vaccine: Synergistic effect of the Covid-19 vaccine and vildagliptin" recently published by Bostan et al. in this iournal.1

The Authors described the case of a 67-year-old man developing new-onset bullous pemphigoid (BP) 5 weeks after the administration of the first dose of an unspecified inactivated COVID-19 vaccine. Intriguingly, the patient had been on vildagliptin for the last 10 years, due to his diabetes mellitus. The patient was treated with a combination of omalizumab and adequately tapered systemic corticosteroids, achieving only partial disease control.

Recently, we came across three similar patients on dipeptidyl peptidase 4 inhibitors (DPP4-i) presenting with mild-to-moderate BP after vaccination with mRNA COVID-19 vaccines (Table 1). The first was an 85-year-old man on sitagliptin since early 2020 who developed an intensely pruritic cutaneous eruption in November 2021, following the second dose of the Pfizer anti-Severe Acute Respiratory Syndrome CoronaVirus 2 (SARS-CoV-2) vaccine. Itch had appeared immediately after the first dose. Upon physical examination, the rash consisted of tense bullae lacking the characteristic erythematous base of classic BP and excoriated lesions (Figure 1A,B). On histology, eosinophil-rich infiltrates and subepidermal blistering were observed (Figure 1C). Direct immunofluorence showed linear C3c deposits along the dermal-epidermal junction (DEJ). Indirect immunofluorescence revealed linear IgG positivity along the DEJ, with roof side binding on salt-split skin. On enzyme linked immunosorbent assay (ELISA), autoantibody titers for anti-BP180 and anti-BP230 were 44 and

The other two cases presented similarly, with BP onset occurring between the first and the second dose of anti-SARS-CoV-2 vaccine (Pfizer). Both patients had been taking linagliptin for years before the diagnosis. Although patient n.2 had negative ELISA results and patient n.3 was only weakly positive for BP180, immunoblotting on keratinocyte extracts allowed us to demonstrate frank humoral reactivity against BP180.

DPP4-i discontinuation, topical clobetasol and either oral doxycycline (patient n.1) or prednisone (patient n.2 and n.3) were recommended, reaching partial disease control at 1 month.

Evidence concerning the relationship between DPP4-i and SARS-CoV-2/COVID-19 is conflicting. A recent systematic review of the

literature including nine studies and more than four thousand individual cases demonstrated that DPP4-i are associated with slightly lower mortality in COVID-19 patients.<sup>2</sup> Moreover, DPP4-i may also be beneficial in non-diabetic COVID-19 patients.<sup>3</sup> Although DPP4 is the receptor for the Middle East Respiratory Syndrome-CoronaVirus, SARS-CoV-2 does not appear to bind to DPP4 to a significant degree.4 Rather, the putative role of DPP4-i in ameliorating the prognosis of COVID-19 patients may be related to their complex immunomodulatory effects.5

Several cases of anti-SARS-CoV-2-vaccine-associated BP have been observed.<sup>6</sup> Clinically, two of our patients recalled the noninflammatory phenotype of gliptin-associated BP originally described by Japanese authors. Indeed, a latency of 1 year since culprit drug initiation would still fall in the range of DPP4-i-associated BP.7 However, the timing suggests at least a contributing, synergistic role of the vaccine. A dysregulated immune response following anti-SARS-CoV-2 vaccination may target hemidesmosomal components more easily on a DPP4-inhibited background. In addition, DPP-4 is a cell-surface plasminogen receptor capable of converting plasminogen into plasmin, a serine protease that is in turn capable of cleaving BP180 ectodomain.<sup>5</sup> Inhibition of plasmin could provoke an altered processing of BP180 with a possible breakdown in immune tolerance of the antigen. Also, the additive role of mechanical injury secondary to intramuscular inoculation of the vaccine cannot be disregarded.<sup>8,9</sup> Finally, it should be noted that the incidence of DPP4-i/vaccine-associated BP cases is very low when compared with the proportion of vaccinated elderly diabetic individuals on DPP4-i. Thus, an underlying individual predisposition unmasked by coincidental vaccination cannot be ruled out.

## **CONFLICT OF INTEREST**

The authors declare no conflict of interest.

## **AUTHOR CONTRIBUTIONS**

All authors have made substantial contribution to the work and have approved the final version of this article. Carlo Alberto Maronese and Giovanni Di Zenzo contributed to study conception and design. Francesca Barei, Alice Monestier, Chiara Moltrasio, and Anna Pira contributed to data analysis. Carlo Alberto Maronese and Giovanni Di Zenzo reviewed the pertaining literature. Carlo Alberto Maronese, Giovanni Di Zenzo, Giovanni Genovese, and Angelo Valerio Marzano edited and approved the final draft.

TABLE 1 Demographics, clinical, and immunopathological features of reported patients with anti-SARS-CoV-2-vaccine/gliptin-associated BP

Patient n. Sex, age (years)	Anti- SARS-CoV-2 vaccine	Vaccine (1st dose) to BP onset (weeks)	DPP4-I	DIF	ELISA IgG anti-BP180 (U/ml) <sup>a</sup>	ELISA IgG anti-BP230 (U/mL) <sup>a</sup>	Immunoblot on keratinocyte extracts	BPDAI	
								Baseline	At 1 month
n. 1 M, 67	Pfizer	3-4	Vildagliptin	$\begin{array}{c} {\sf C3c + along} \\ {\sf the DEJ} \end{array}$	44	21	NA	21	8
n. 2 F, 84	Pfizer	4	Linagliptin	NA	11.5	3.6	Positive	18	14
n. 3 M, 86	Pfizer	2	Linagliptin	NA	20.9	0.4	Positive	11.6	NA

Abbreviations: BP, bullous pemphigoid; BPDAI, Bullous Pemphigoid Disease Area Index; DEJ, dermal-epidermal junction; DIF, direct immunofluorescence; ELISA, enzyme linked immunosorbent assay; NA, not available; SARS-CoV-2, Severe Acute Respiratory Syndrome CoronaVirus.

aPositive if >20 U/ml.

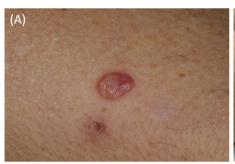

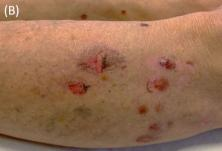

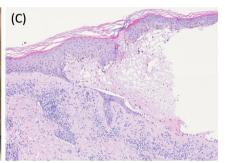

**FIGURE 1** Clinicopathological features of patient n.1. Tense bulla on a non-erythematous base (A), with concurrent ruptured bullae and erosions (B). Subepidermal detachment and infiltrating eosinophils were demonstrated on histology, consistent with bullous pemphigoid (hematoxylin and eosin,  $100 \times$ ) (C)

#### PATIENT CONSENT STATEMENT

Written informed consent was obtained from the patient for publication of this report and accompanying images.

## DATA AVAILABILITY STATEMENT

Data sharing is not applicable to this article as no new data were created or analyzed in this study

Carlo Alberto Maronese<sup>1,2</sup>

Giovanni Di Zenzo<sup>3</sup>

Giovanni Genovese<sup>1,2</sup> 🕞

Francesca Barei<sup>1,2</sup>

Alice Monestier<sup>1,2</sup>

Anna Pira<sup>3</sup>

Chiara Moltrasio<sup>1,4</sup>

Policlinico, Milan, Italy

Angelo Valerio Marzano<sup>1,2</sup> 🕞

<sup>1</sup>Dermatology Unit, Fondazione IRCCS Ca' Granda Ospedale Maggiore

<sup>2</sup>Department of Pathophysiology and Transplantation, Università Degli Studi di Milano, Milan, Italy

> <sup>3</sup>Molecular and Cell Biology Laboratory, Istituto Dermopatico dell'Immacolata (IDI) IRCCS, Rome, Italy

<sup>4</sup>Department of Medical Surgical and Health Sciences, University of Trieste, Trieste, Italy

## Correspondence

Angelo Valerio Marzano, Dermatology Unit, Via Pace, 9, 20122 Milan, Italy.

Email: angelo.marzano@unimi.it

Carlo Alberto Maronese and Giovanni Di Zenzo contributed equally and both qualify as first authors.

### ORCID

Carlo Alberto Maronese https://orcid.org/0000-0002-9449-849X
Giovanni Genovese https://orcid.org/0000-0002-7636-958X
Francesca Barei https://orcid.org/0000-0002-7188-7310
Angelo Valerio Marzano https://orcid.org/0000-0002-8160-4169

#### REFERENCES

- Bostan E, Yel B, Akdogan N, Gokoz O. New-onset bullous pemphigoid after inactivated Covid-19 vaccine: synergistic effect of the Covid-19 vaccine and vildagliptin. *Dermatol Ther*. 2021;35:e15241. doi:10.1111/ dth.15241
- Rakhmat II, Kusmala YY, Handayani DR, et al. Dipeptidyl peptidase-4 (DPP-4) inhibitor and mortality in coronavirus disease 2019 (COVID-19) – a systematic review, meta-analysis, and meta-regression. *Diabetes Metab Syndr*. 2021;15(3):777-782. doi:10.1016/j.dsx.2021.03.027
- Al-kuraishy HM, Al-Gareeb Al, Qusty N, Alexiou A, Batiha GE. Impact of Sitagliptin on Non-diabetic Covid-19 Patients. Curr Mol Pharmacol. 2022;15:(4):683-692. doi:10.2174/18744672146662 10902115650

- Cameron K, Rozano L, Falasca M, Mancera RL. Does the SARS-CoV-2 spike protein receptor binding domain interact effectively with the DPP4 (CD26) receptor? A molecular docking study. *Int J Mol Sci.* 2021; 22(13):7001. doi:10.3390/ijms22137001
- Chouchane K, Di Zenzo G, Pitocco D, Calabrese L, De Simone C. Bullous pemphigoid in diabetic patients treated by gliptins: the other side of the coin. J Transl Med. 2021;19(1):520. doi:10.1186/s12967-021-03192-8
- McMahon DE, Kovarik CL, Damsky W, et al. Clinical and pathologic correlation of cutaneous COVID-19 vaccine reactions including V-REPP: a registry-based study. J Am Acad Dermatol. 2022;86(1):113-121. doi:10.1016/j.jaad.2021.09.002
- Tasanen K, Varpuluoma O, Nishie W. Dipeptidyl peptidase-4 inhibitorassociated bullous pemphigoid. Front Immunol. 2019;10:1238. doi:10. 3389/fimmu.2019.01238
- Schmidt V, Blum R, Möhrenschlager M. Biphasic bullous pemphigoid starting after first dose and boosted by second dose of mRNA-1273 vaccine in an 84-year-old female with polymorbidity and polypharmacy. J Eur Acad Dermatol Venereol. 2022;36(2):e88-e90. doi:10. 1111/jdv.17722
- Dănescu S, Chiorean R, Macovei V, Sitaru C, Baican A. Role of physical factors in the pathogenesis of bullous pemphigoid: case report series and a comprehensive review of the published work. *J Dermatol.* 2016; 43(2):134-140. doi:10.1111/1346-8138.13031