



Contents lists available at ScienceDirect

International Journal of Surgery Case Reports

journal homepage: www.casereports.com

Polyarteritis nodosa and acute abdomen: A role for laparoscopy?

Emanuele Asti^a, Luca Pogliani^a, Stefania Tritella^b, Luigi Bonavina^{a,*}^a Department of General Surgery, University of Milan Medical School, IRCCS Policlinico San Donato, Italy^b Department of Radiology, University of Milan Medical School, IRCCS Policlinico San Donato, Italy

ARTICLE INFO

Article history:

Received 20 August 2015

Received in revised form 9 November 2015

Accepted 9 November 2015

Available online 1 December 2015

Keywords:

Mesenteric vasculitis

Polyarteritis nodosa

Pitting edema

Mesenteric ischemia

Laparoscopy

Acute abdomen

ABSTRACT

Mesenteric vasculitis secondary to polyarteritis nodosa represents an atypical but potentially life-threatening cause of bowel ischemia and acute abdomen. The patient presented with severe abdominal pain of recent onset, pitting edema of the legs, renal failure and bowel wall thickening suggestive of mesenteric ischemia on CT scan. Early laparoscopy allowed to rule out proximal bowel necrosis and resection was avoided. The patient was successfully managed with corticosteroid therapy and repeated hemodialysis sessions.

© 2015 The Authors. Published by Elsevier Ltd. on behalf of IJS Publishing Group Ltd. This is an open access article under the CC BY-NC-ND license (<http://creativecommons.org/licenses/by-nc-nd/4.0/>).

1. Introduction

Acute mesenteric ischemia generally represents a surgical emergency and it may occur as a result of arterial or venous occlusion, nonocclusive mesenteric hypoperfusion, or a systemic vasculitis. The precise cause is difficult to ascertain even at laparotomy. Polyarteritis nodosa may rarely cause bowel ischemia with histological evidence of fibrinoid necrosis of the vessel wall [1]. We report a case of polyarteritis nodosa presenting with a clinical picture of acute abdominal pain, pit edema of the legs, and renal dysfunction.

2. Case report

A 57-year-old Caucasian man with a history of rheumatoid arthritis, poorly controlled arterial hypertension, and transient ischemic attack, was admitted to the Emergency Department for severe abdominal pain of recent onset. Initially he appeared slightly distressed; his temperature was 36.9 °C, blood pressure 120/80 mmHg, pulse 120 beats/min, and oxygen saturation 96% on room air. On physical examination, generalized abdominal guarding and pitting edema of the legs with petechiae was noted (Fig. 1). The laboratory findings were remarkable for elevated white blood cell count (20.960/ μ L), C-reactive protein (19.9 mg/dL), and impaired renal function (GFR 48 mL/min/1.73 mq, creatinine

1.85 mg/dL, urea 97 mg/dL). Abdominal computed tomography with contrast showed diffuse thickening and edema of the proximal small bowel loops suggestive of mesenteric ischemia (Fig. 2). Wide-spectrum antibiotic therapy was initiated and minimally invasive surgical exploration was planned. At laparoscopy, an edematous jejunal loop without evidence of perforation was found 20 cm distal to the Treitz's ligament. No resection was performed. The postoperative course was complicated by fever and worsening of the pitting edema of the legs; there was also a further increase of the inflammatory markers and creatinine levels (3.91 mg/dL) with the appearance of proteinuria (250 mg/dL) and hematuria (1 mg/dL). Since the clinical picture was consistent with the diagnosis of polyarteritis nodosa, corticosteroid therapy (Prednisone 75 mg/day) was initiated and multiple sessions of hemodialysis were performed. Serology was negative for hepatitis B and C virus, anti-Beta2-glycoprotein antibodies, anti-nuclear antibodies, anti-cardiolipin antibodies, anti-citrulline antibodies, anti-native DNA autoantibodies, cytoplasmic-Anti-Neutrophil Cytoplasmic Antibodies (ANCA), perinuclear-ANCA, and rheumatoid factor. Repeat abdominal computed tomography with contrast showed kidney hypoperfusion and persistent small bowel edema. Over the following days the pitting edema of the legs decreased and the renal function improved. A skin biopsy eventually confirmed the diagnosis of polyarteritis nodosa.

3. Discussion

Vasculitis, including polyarteritis nodosa, represent an atypical but potentially life-threatening cause of acute abdomen. Polyarteritis nodosa is a systemic necrotizing vasculitis that typically affects

* Corresponding author at: Divisione Universitaria di Chirurgia IRCCS Policlinico San Donato Piazza Malan 2, 20097 San Donato Milanese (Milano), Italy.
E-mail address: luigi.bonavina@unimi.it (L. Bonavina).

Table 1
Prevalence and mortality rates of gastrointestinal (GI) manifestations in patients with polyarteritis nodosa (literature review).

	No. patients	No. patients with GI manifestations	No. patients undergoing emergency surgery	Operative mortality
Cohen et al. [3]	53	14	8	6(75%)
Ito et al. [4]	2	2	2	0(0%)
Damani et al. [5]	1	1	1	1(100%)
Levine et al. [7]	54	24	13	3(23%)
Kariv et al. [6]	1	1	1	0(0%)
Gonzalez-Gay et al. [8]	1	1	1	0(0%)
Pagnoux et al. [9]	348	132	48	30(62,5%)
Hiraike et al. [10]	1	1	1	1(100%)
Shirai et al. [11]	1	1	1	0(0%)
	462	177/462 (38.3%)	76/177 (42.9%)	41/76(53.9%)



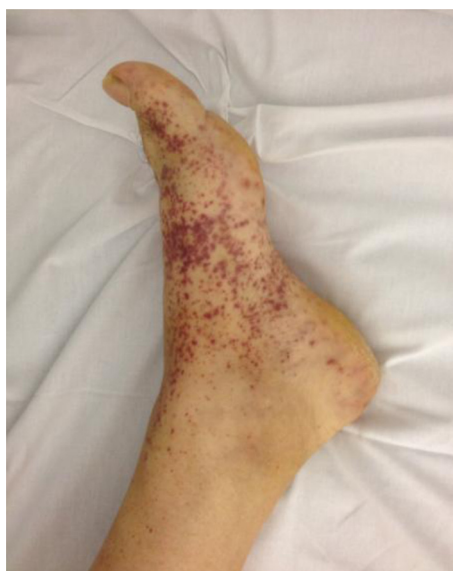

Fig. 1. Pitting edema with petechiae of the legs.

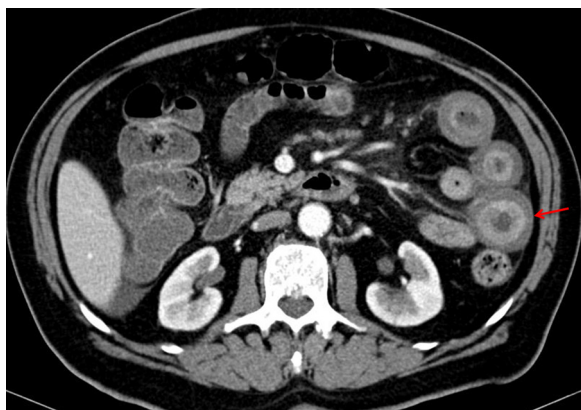

Fig. 2. Abdominal CT with contrast shows marked thickening and edema of the proximal small bowel loops with the target sign (red arrow) suggestive of mesenteric ischemia.

small to medium size arteries. Gastrointestinal involvement with mesenteric ischemia is relatively common in these patients and may be life-threatening due to diagnostic delay or inappropriate management. Although mesenteric vasculitis is a rare cause of intestinal infarction, representing about 2% of cases [2], it appears from our review of the literature that 38.3% of patients with polyarteritis nodosa present with gastrointestinal manifestations of the disease; of these individuals, 42.9% underwent emergency surgery via laparotomy with an exceedingly high operative mortality rate (Table 1) [3–11].

Acute onset abdominal pain accompanied by pitting edema of the legs and impaired renal function should always remind the clinical diagnosis of polyarteritis nodosa and possible occlusive mesenteric vasculitis with or without bowel infarction. No specific diagnostic marker has ever been identified, and the diagnosis of polyarteritis nodosa is most often confirmed by biopsy. Early laparoscopic exploration is safe and may play a decisive role to exclude ischemic bowel necrosis and avoid resection when clinical and CT findings are equivocal [12]. Corticosteroid therapy and hemodialysis should be first-line therapy in these patients.

Written informed consent was obtained from the patient for publication of this case report and accompanying images. A copy of the written consent is available for review by the Editor-in-Chief of this journal on request.

Conflicts of interest

Nothing to declare.

Sources of funding

There were no sponsors.

Ethical approval

This case report did not require ethical approval.

Consent

Written and signed fully informed consent was obtained from the patient.

Author contribution

EA and LP designed the study, ST interpreted the radiological imaging studies, LB revised the manuscript.

Guarantor

Luigi Bonavina.

References

- [1] R.P. Singh, R.C. Shah, S.T. Lee, Acute mesenteric vascular occlusion, *Surgery* 78 (1975) 613–617.
- [2] J.G. Mosley, A. Desai, I. Gupta, Mesenteric arteritis, *Gut* 31 (1990) 956–957.
- [3] R.D. Cohen, D.L. Conn, D.M. Ilstrup, Clinical features, prognosis, and response to treatment in polyarteritis, *Mayo Clin. Proc.* 55 (1980) 146–155.
- [4] M. Ito, K. Sano, H. Inaba, M. Hotchi, Localized necrotizing arteritis. A report of two cases involving the gallbladder and pancreas, *Arch. Pathol. Lab. Med.* 115 (1991) 780–783 [PMID. 1677801].
- [5] N.N. Damani, M.R. Asch, M. Redston, The diagnostic challenge of vasculitis in a patient presenting with acute cholecystitis and a focal pancreatic mass: case report, *Can. Assoc. Radiol. J.* 48 (1997) 179–182 [PMID. 9193416].

- [6] R. Kariv, Y. Sidi, H. Gur, Systemic vasculitis presenting as a tumorlike lesion. Four case reports and an analysis of 79 reported cases, *Medicine (Baltimore)* 79 (2000) 349–359, <http://dx.doi.org/10.1097/00005792-200011000-00001> [PMID. 11144033].
- [7] S.M. Levine, D.B. Hellmann, J.H. Stone, Gastrointestinal involvement in polyarteritis nodosa (1986–2000): presentation and outcomes in 24 patients, *Am. J. Med.* 112 (2002) 386–391.
- [8] M.A. Gonzalez-Gay, T.R. Vazquez-Rodriguez, J.A. Miranda-Fillooy, A. Pazos-Ferro, E. Garcia-Rodeja, Localized vasculitis of the gastrointestinal tract: a case report and literature review, *Clin. Exp. Rheumatol.* 26 (2008) S101–S104 [PMID.18799064].
- [9] C. Pagnoux, R. Seror, C. Henegar, A. Mahr, P. Cohen, V. Le Guern, B. Bienvenu, L. Mouthon, L. Guillevin, Clinical features and outcomes in 348 patients with polyarteritis nodosa: a systematic retrospective study of patients diagnosed between 1963 and 2005 and entered into the French Vasculitis Study Group Database, *Arthritis Rheumatol.* 62 (2010) 616–626.
- [10] Y. Hiraiki, M. Kodaira, M. Sano, Y. Terazawa, S. Yamagata, S. Terada, M. Ohura, K. Kuriki, Polyarteritis nodosa diagnosed by surgically resected jejuna necrosis following acute abdomen, *World J. Gastroenterol.* 19 (May(18)) (2013) 2830–2834, <http://dx.doi.org/10.3748/wjg.v19.i18.2830>.
- [11] T. Shirai, H. Fujii, H. Harigae, Polyarteritis nodosa clinically mimicking non-occlusive mesenteric ischemia, *World J. Gastroenterol.* 19 (June (23)) (2013) 3693–3698.
- [12] H.K. Ha, S.H. Lee, J.H. Kim, J.K. Kim, J.Y. Byun, H.K. Lim, J.W. Chung, J.G. Kim, P.N. Kim, M.G. Lee, Y.H. Auh, Radiologic features of vasculitis involving the gastrointestinal tract, *RSNA Radiographics* 20 (1) (2000) 779–794.

Open Access

This article is published Open Access at sciendoirect.com. It is distributed under the [IJSCR Supplemental terms and conditions](#), which permits unrestricted non commercial use, distribution, and reproduction in any medium, provided the original authors and source are credited.