Prognostic factors and primary healing on root perforation repaired with MTA: a 14year longitudinal study

Fabio G. Gorni, Andrei C. Ionescu, Federico Ambrogi, Eugenio Brambilla, Massimo M. Gagliani

PII: S0099-2399(22)00411-3

DOI: https://doi.org/10.1016/j.joen.2022.06.005

Reference: JOEN 5052

To appear in: Journal of Endodontics

Received Date: 11 March 2022

Revised Date: 7 June 2022

Accepted Date: 7 June 2022

Please cite this article as: Gorni FG, Ionescu AC, Ambrogi F, Brambilla E, Gagliani MM, Prognostic factors and primary healing on root perforation repaired with MTA: a 14-year longitudinal study, *Journal of Endodontics* (2022), doi: https://doi.org/10.1016/j.joen.2022.06.005.

This is a PDF file of an article that has undergone enhancements after acceptance, such as the addition of a cover page and metadata, and formatting for readability, but it is not yet the definitive version of record. This version will undergo additional copyediting, typesetting and review before it is published in its final form, but we are providing this version to give early visibility of the article. Please note that, during the production process, errors may be discovered which could affect the content, and all legal disclaimers that apply to the journal pertain.

Copyright © 2022 Published by Elsevier Inc. on behalf of American Association of Endodontists.



1	Prognostic factors and primary healing on root perforation repaired with MTA: a 14-
2	year longitudinal study
3	
4	Running head: Root perforations: prognostic factors on 14 years follow-up
5	
6	Fabio G. Gorni ¹ , Andrei C. Ionescu ² , Federico Ambrogi ³ , Eugenio Brambilla ² , Massimo M.
7	Gagliani ¹
8	
9	¹ Unit of Endodontics, DISS School of Dentistry, Department of Biomedical, Surgical and
10	Dental Sciences, University of Milan, Italy.
11	² Laboratory of Oral Microbiology and Biomaterials, Department of Biomedical, Surgical
12	and Dental Sciences, University of Milan, Italy.
13	³ Department of Clinical Sciences and Community Health, Laboratory of Medical
14	Statistics, Biometry, and Epidemiology "G.A. Maccacaro", University of Milan Italy.
15	
16	
17	Corresponding author: Professor Eugenio Brambilla, DDS, Department of Biomedical,
18	Surgical and Dental Sciences, University of Milan; Laboratory of Oral Microbiology and
19	Biomaterials, via Pascal, 36, 20133 Milan, Italy.
20	

21 E-address: eugenio.brambilla@unimi.it

- 1 Prognostic factors and primary healing on root perforation repaired with MTA: a 14-
- 2 year longitudinal study
- 3

4 **ABSTRACT**

5 Introduction: Few data are available on the long-term efficacy of mineral trioxide aggregate (MTA) 6 in treating root canal perforations. This prospective cohort study builds on a previously reported 7 trial to determine the outcome for teeth with root perforations treated with orthograde MTA 8 after longer follow-up and identify potential prognostic factors. Methods: A prospective cohort 9 study was performed, enrolling (1999-2009) patients with a single dental perforation treated with 10 MTA. Preoperative, intra-operative, and postoperative information was evaluated, and the 11 outcomes were dichotomized as healed or non-healing. Patients were followed-up yearly until 12 2018 for a maximum of 17 years post-treatment, with controls carried out until 14 years. Clinical 13 and radiographic outcomes were evaluated using standardized follow-up protocols. Results: Of 14 the 124 enrolled patients (median age 36.5 years, 53.2% male), 115 were healed at the first 15 (n=110, 89%) or second (n=5, 4%) annual post-treatment check-up, while 9 subjects (7%, 4 16 females 18 - 65 YO) did not heal. Characteristics significantly associated with non-healing were 17 gender, positive probing, size, and perforation site. Perforations recurred in 48 teeth during the 18 follow-up with the estimated probability of reversal at 5, 10 and 14 years of 6% (95% CI, 2-10%), 19 30% (95%CI, 20-38%) and 62% (95% CI,46-73%), respectively. Positive probing had a higher 20 reversal risk (HR=3.3, p≤0.001), and perforations >3mm were more likely to have a reversal 21 (HR=4.1, p<0.001). Conclusions: The risk of reversal for healed MTA-treated root canal 22 perforations, initially relatively low, vastly increases over time. 23

24 KEY WORDS

- 25 Root canal treatment, iatrogenic, perforation, treatment failure, MTA.
- 26

27 INTRODUCTION

28 Root canal perforations are still among the most common complications 29 observed in modern endodontics (1). Approximately 2% to 12% of endodontically 30 treated teeth have iatrogenic root perforations (2), and they were discovered in up to 31 12% of patients after non-surgical retreatment of previous root canal therapies (3). 32 While some lesions are pathological, the vast majority result from iatrogenic events. A 33 perforation is a break of the tooth hard tissues that causes inflammation and loss of 34 attachment in the supporting tissues, regardless of the cause (4). If left untreated, 35 perforations cause the root to lose integrity and the neighboring periodontal tissues to 36 be impaired. As a result, the periradicular tissues' health and, consequently, the tooth's 37 prognosis is jeopardized. According to Kvinnsland et al., a large percentage (53%) of such 38 conditions occurs due to prosthodontic therapy, with 47% occurring during routine 39 endodontic treatment (5).

Early identification, the size, form, location, and nature of the perforation, the 40 41 therapy chosen, the materials used for the obturation, the host reaction, and, most 42 significantly, the practitioner's expertise all play a role in the successful management of 43 root canal perforations (6,7). According to Fuss & Trope, the location is likely the crucial 44 factor impacting prognosis, with crestal root perforations most vulnerable to epithelial 45 migration and rapid pocket formation (8). Therefore, this latter condition has the lowest 46 repair success rate (9). Since bleeding typically makes access to the perforated region 47 complex, viewing the perforation location itself might be challenging. Even for the most 48 skilled endodontist, repairing root perforations can indeed be difficult.

49 Mineral trioxide aggregate (MTA) was the first material to obtain predictable
 50 repair and healing of root perforations. Previously-used materials had a poor prognosis,

51	especially for relatively wide or epicrestally situated perforations (8). This outcome is
52	mainly due to poor biocompatibility or insufficient sealing ability by the material. Both
53	these issues were successfully overcome by MTA, a material created at Loma Linda
54	University (California) in the early 1990s (10) that shows excellent biocompatible and
55	sealing abilities (11,12). In fact, MTA set new benchmarks in the capabilities of
56	endodontic materials. Some authors claimed this material to exhibit bioactive properties
57	(13,14) even if more recent literature questioned this effect due to biases of the
58	experimental conditions (13,15). MTA use for perforation repair was assessed by some
59	animal studies (16,17) and a few clinical research (18–23). However, only four clinical
60	studies address the long-term prognosis of MTA used to repair perforations
61	(18,19,21,23).
62	In 2016, Gorni et al., in a prospective cohort study, evaluated the primary healing
63	of root perforations repaired with MTA and assessed the behavior of such treatments
64	over an 8-year follow-up (23). The present study aimed to gather additional data by
65	adding a follow-up of up to 14 years of the same cohort. An additional aim was to
66	determine patient/clinical characteristics affecting long-term prognosis.

67

68 MATERIALS AND METHODS

69 Study design

This prospective cohort research took place in the Unit of Endodontics, DMCO San Paolo, Department of Dentistry, University of Milan, Italy, from January 1999 to June 2009. In December 2018, the follow-up was closed. The research was carried out in compliance with Good Clinical Practice (GCP) principles and the current version of the

- 74 Declaration of Helsinki from 1964. All patients agreed on written informed consent to
- 75 participate in the trial.
- 76

77 Patients

- 78 Patients with a single tooth perforation were eligible to participate, both male
- and female. The recruiting took place between January 1999 and June 2009. Each patient
- 80 provided a complete medical and dental history. The following were used as exclusion
- 81 criteria:
- To be below <u>an age of 18</u>.
- Women of childbearing age who do not use appropriate contraception, pregnant
- 84 women, and breastfeeding mothers;
- Immune system is weakened;
- 86 Incomplete pre-treatment or post-treatment records;
- Reluctance to take part in the research.
- 88

89 Diagnosis of perforations

90 Clinical (visualization, periodontal probing, bleeding spots on paper points) and 91 radiographic exams were used to diagnose perforations. A strip perforation was 92 documented as blood on the side of a paper point. The presence/location/intensity of 93 pain, bouts of swelling/inflammation, or abscess, as well as data about the previous 94 treatment of the concerned tooth, were noted. The location and extent/size of each 95 perforation were identified using a periodontal probe and documented at enrollment 96 and regular intervals after that. The size was assessed based on the root canal length in 97 the unfrequent cases that were not apparent.

98

99	Treatment of perforations
----	---------------------------

100	All perforations were identified and treated on the same day they occurred. One
101	skilled operator conducted all clinical operations utilizing magnification, either loupes
102	(5.5 x) or surgical microscope (8x or greater). <u>The region was debrided, cleaned,</u>
103	disinfected, and dried before the perforation was sealed, as follows. A mild preparation
104	of the margins was accomplished whenever possible by ultrasound diamond-coated tips
105	(Newtron Tips, Acteon, Merignac, France) under copious water irrigation. An irrigation
106	with 5% NaClO solution (Ogna Pharmaceutical, Giovanni Ogna e figli S.r.l., Muggiò, Italy)
107	was used for 1 min to obtain an optimal disinfection. The formation of a blood clot was
108	favored by gentle compression with sterile cotton pellets. The area was dried by paper
109	points and gentle air blow provided by a Stropko syringe (Kerr Sybronendo, Orange, CA,
110	USA). If compression with sterile cotton pellets did not stop the bleeding from the
111	perforation site, calcium hydroxide powder <u>(DentaFlux, Madrid, Spain)</u> was used to treat
112	the site. MTA powder (ProRoot MTA DENTSPLY Maillefer - gray and white versions) was
113	mixed with distilled water in the recommended 3:1 ratio (15, 20, 21). The material was
114	inserted into the perforation using an MTA applicator (Dentsply-Maillefer, Ballaigues,
115	Switzerland), and a moist cotton pellet was gently placed over the material to facilitate
116	setting. The final filling took place after 48 to 72 hours to allow the cement setting.
117	

117

118 **Preoperative and <u>intra-operative</u> measurements**

- 119 The following data were recorded:
- Age, gender

- Location of the tooth (anterior, premolar, or molar)
- Perforation site/location:
- 123 o <u>Coronal (upper third of the root canal)</u>
- 124 o <u>Middle third of the root canal</u>
- 125 o <u>Apical (lower third of root canal)</u>
- Perforation size (≤1 mm, 2-3mm, >3mm)
- 127 Probing to assess the presence of an already existent periodontal
- 128 pocket, assessed on a gingival level using a dichotomous score: 'negative
- 129 probing' for probing depth <4 mm, and 'positive probing' for probing depth
- 130 ≥4mm. No distinction was made whether one or more aspects of the tooth
- 131 exceeded the 4mm cut-off.
- Intra-oral dental <u>radiographs</u> were collected before perforation repair (pre-op),
- 133 after repair, and at each follow-up visit.
- Demographic, clinical, and radiological data were recorded on enrollment and
- 135 annual follow-up.
- 136

137 **Outcome measures**

- 138 Perforations were identified as healed when there were no -
- Clinical signs/symptoms pain, inflammation, bleeding, absence of sinus tract;
- Loss of function;
- 141 Periradicular periodontitis;
- Radiolucency near perforation site;
- Evidence of ongoing root resorption.

urn		$\mathbf{D}_{\mathbf{r}}$			~ 1
սու	αг.		U-1		U I

144	Perforation treatment was considered failed if any	of the above was observed/recorded

145 during the follow ups. The follow ups were done at 1 and 2 years to identify healed

146 lesions. Additional follow-ups were performed every year up to 14 years after the

- 147 procedure.
- 148

149 Statistical analyses

150 All calculations were performed using the open-source R statistical computing 151 environment (24). The percentages of healed and non-healing teeth within each stratum 152 (e.g., male) of the patient population (e.g., gender) and the characteristics of the 153 perforations were calculated. Teeth determined to have healed at the second annual 154 follow-up according to the previously mentioned criteria were stratified for gender, age 155 (≤50 years vs. >50 years), location, probing result, site, and perforation size. The discrete 156 hazard and survival functions were calculated to describe healed/non-healing over time 157 (25). Person-time data (combining the number of persons and their time contribution) 158 was computed from healed lesions (either first or second annual follow-up). The median 159 length of follow-up was determined using the reverse Kaplan-Meyer method (26). A 160 discrete-time hazard model employing the complementary log-log link was used to 161 examine the role of patient and clinical characteristics associated with non-healing 162 perforations (25). Univariate and multiple regression analyses were performed for the 163 following predictors: age (\leq 50 and >50 years), tooth location (anterior + premolar vs. 164 molar), perforation location (coronal vs. apical + middle third), size (\leq 3mm vs. >3mm) 165 and probing.

166 Categorization was done based on previous studies and clinical considerations167 (2). In addition, exploratory graphical analyses were performed to verify the proportional

168	hazard assumption and the presence of time-dependent effects. The functional form of
169	baseline risk overtime was also investigated. The final multivariable model was adjusted
170	for sex and age at treatment and included all available predictors. The model results are
171	presented as hazard ratios (HRs) of perforation <u>reversal</u> and their 95% confidence
172	intervals (CIs). The stability of the final model was verified using non-parametric
173	bootstrap (5000 samples). We computed a bootstrap 95% confidence interval for each
174	variable using the 2.5 and 97.5 percentiles of the bootstrap distribution. The HR was
175	considered significant if the bootstrap 95% CI did not include 1.
176	Based on the multiple discrete-time hazard model, adjusted non-healing
177	probability curves were fitted for size and probing, using the corrected group prognosis
178	method, as follows. Survival curves were first calculated for each patient using the level
179	of the covariate of interest (e.g., negative probing) and the patient's values for the other
180	covariates and then averaged (27). In addition, 95% CI were estimated applying
181	bootstrap re-sampling (1000 samples) and the percentile method.
182	

183 **RESULTS**

184 <u>Healing</u>

One hundred and twenty-four patients (median age 36.5 years, 53.2% male) with a single root perforation following endodontic treatment were eligible and included in the study. There was no loss to follow-up until the second year. A total of 115 were found healed at first (n=110; 89%) or second (n=5; 4%) annual post-treatment follow-up, while the remaining nine subjects (4 women and 5 men aged between 18 and 65 years; 7%) were considered <u>non-healing</u> (**Table 1**).

191	A higher percentage of patients >50 years with perforations were classified as
192	<u>non-healing</u> compared with those ≤50 years, although the difference was not significant
193	(12% vs. 6% respectively, p=0.3, Table 1). Patients with <u>non-healing</u> perforations had
194	significantly higher positive probing occurrence than healed patients (16% vs. 1%
195	respectively, p=0.003). Overall, there was no evident association between the
196	perforation site and healing (p=0.2). The <u>non-healing</u> perforations were 3% coronal, 12%
197	middle third, and 0% in the apical region. Also, there was no significant association
198	between perforation size and healing (p=0.16). According to the lesion size, the
199	percentage of <u>non-healing</u> teeth was: 15% >3mm, 5% for 2–3 mm, and 0% for smaller
200	perforations. All anterior teeth perforations healed, while perforations in 14% of
201	premolars and 8% of molars did not (p=0.3).
202	
203	Predictive factors for risk of reversal in healed lesions
203 204	Predictive factors for risk <u>of reversal in healed lesions</u> <u>A total of 30% of patients were still under follow-up at 14 years when the study</u>
204	A total of 30% of patients were still under follow-up at 14 years when the study
204 205	<u>A total of 30% of patients were still under follow-up at 14 years when the study</u> was curtailed. The number of censored (loss-to-follow up) patients over time is
204 205 206	<u>A total of 30% of patients were still under follow-up at 14 years when the study</u> was curtailed. The number of censored (loss-to-follow up) patients over time is presented in Figure 1. Although the maximum potential follow-up was 17 years, analyses
204 205 206 207	A total of 30% of patients were still under follow-up at 14 years when the study was curtailed. The number of censored (loss-to-follow up) patients over time is presented in Figure 1. Although the maximum potential follow-up was 17 years, analyses were carried out up to 14 years as there were too few patients with the longer follow-
204 205 206 207 208	A total of 30% of patients were still under follow-up at 14 years when the study was curtailed. The number of censored (loss-to-follow up) patients over time is presented in Figure 1. Although the maximum potential follow-up was 17 years, analyses were carried out up to 14 years as there were too few patients with the longer follow- up. The median length of follow-up was 12 years (IQR, 10–16 years). Considering the 115
204 205 206 207 208 209	A total of 30% of patients were still under follow-up at 14 years when the study was curtailed. The number of censored (loss-to-follow up) patients over time is presented in Figure 1. Although the maximum potential follow-up was 17 years, analyses were carried out up to 14 years as there were too few patients with the longer follow- up. The median length of follow-up was 12 years (IQR, 10–16 years). Considering the 115 teeth healed by the second <u>year</u> follow-up visit, perforations recurred in 48 teeth during
204 205 206 207 208 209 210	A total of 30% of patients were still under follow-up at 14 years when the study was curtailed. The number of censored (loss-to-follow up) patients over time is presented in Figure 1. Although the maximum potential follow-up was 17 years, analyses were carried out up to 14 years as there were too few patients with the longer follow- up. The median length of follow-up was 12 years (IQR, 10–16 years). Considering the 115 teeth healed by the second <u>year</u> follow-up visit, perforations recurred in 48 teeth during the 14-year follow-up with the estimated probability of <u>reversal</u> at 5, 10, and 14 years of
204 205 206 207 208 209 210 211	A total of 30% of patients were still under follow-up at 14 years when the study was curtailed. The number of censored (loss-to-follow up) patients over time is presented in Figure 1. Although the maximum potential follow-up was 17 years, analyses were carried out up to 14 years as there were too few patients with the longer follow- up. The median length of follow-up was 12 years (IQR, 10–16 years). Considering the 115 teeth healed by the second year follow-up visit, perforations recurred in 48 teeth during the 14-year follow-up with the estimated probability of reversal at 5, 10, and 14 years of 6% (95% Cl, 2-10%), 30% (95%Cl, 20-38%) and 62% (95% Cl,46-73%), respectively (Figure

215	pocket had a higher risk compared to patients with a negative probing (HR=3.3,
216	p≤0.001), and patients with perforations >3mm were more likely to have <u>reversal</u>
217	compared to those with smaller initial lesions (HR=4.1, p<0.001). <u>A clinical example of</u>
218	reversal is shown in Figure 3.
219	The stability of the HRs estimated from the final multivariable model was verified
220	using non-parametric bootstrap sampling. The 95% CIs of the HRs obtained with
221	bootstrap were in accordance with those from the model (i.e., when the predictor had a
222	significant p-value in the model, both the model and the bootstrap 95% CI did not
223	include 1). Using the multiple regression model adjusted for the other covariates
224	(corrected group prognosis) in patients with negative probing at 5, 10, and 14 years, the
225	probabilities (95% CI) of lack of recurrent problems were 96.8% (96.4–97.2%), 82.4 (80.2-
226	84.5) and 52.3% (48.3–55.9%), while only 90.1% (88.9–91.4%), 57.2 (53.3-60.8) and
227	18.6% (16.2–20.2%) of patients with positive probing were problem-free at the same
228	time points (Figure 2, left panel) (26,27). <u>Reversal</u> -free probabilities at 5, 10 and 14 years
229	for patients with a large perforation (>3mm) were 87.6% (86.5–89.0%), 48.4 (45.0-52.0)
230	and 11.5% (9.6–12.8%), compared to 96.7% (96.4–97.1%), 81.8 (80.2-83.8) and 49.4%
231	(46.5–53.5%) for patients with perforations smaller than 3mm (Figure 2, right panel).
232	

233 **DISCUSSION**

Root canal perforations, no matter their cause, can have major consequences.
Therefore, it is critical to obtain treatment of the perforation as soon as possible to
preserve the affected tooth's long-term survival (4). However, even skilled endodontists
find it challenging to control perforations effectively. Since its introduction, mineral
trioxide aggregate has been extensively used in repairing root canal perforations,

showing promising results (11,12,22). Even though MTA is one of the most investigated
materials in dentistry, with impressive outcomes, the vast majority of published data is
based on in vitro and animal studies. Available clinical trials are uncommon, and the first
ones that have been published have tiny sample sizes, resulting in a low overall level of
evidence (18,20,22).

244 Our study is based on the prospective follow-up of a cohort of patients that 245 underwent perforation repair using MTA (23). The achieved follow-up (14 years) and the 246 number of patients still present at that recall time make this one of the largest, long-247 term, prospective studies to investigate the behavior of treated perforations. Despite 248 having encouraging healing rates (92%), a surprisingly high failure rate could be found 249 after 14 years, with an estimated probability of reversal of 62%. The prognostic factors 250 that significantly impacted the failure rates were the presence of a pre-existing 251 periodontal pocket (probing > 4.0 mm) and the initial perforation size (>3.0 mm). In such 252 cases, reversal probability plummeted to 81.4% and 88.5% after 14 years, respectively, 253 for the presence of probing and a perforation larger than 3.0 mm. Kaplan-Meyer analysis 254 applied to all examined perforation treatments showed a very low initial failure rate up 255 to 8 years of follow-up. After that period, a relevant increase in failure rates was found. 256 The presence of positive probing led to progressively higher failure rates during the 257 whole follow-up. Similarly, higher failure rates were observed for large perforations (>3.0 258 mm) compared with smaller ones.

In a retrospective examination of healing rates of 70 perforation repairs done by six endodontic specialists, Pontius et al. observed a 90 percent success rate on a mean 3 years follow-up, in agreement with the data <u>regarding healed lesions</u> obtained in this study (22). Most of these perforations repairs were made using MTA. They identified as

263	prognostic factors influencing the healing, location of the perforation, sex of the patient,
264	and restorative status of the tooth before perforation repair. It has to be noted that the
265	factor "sex of the patient" was at its significance limit (p=0.04), and that may have been
266	influenced by a relatively short follow-up, the use of different filling materials and the
267	presence of several endodontic specialists.

268 One of the most comprehensive clinical studies on this topic was conducted by 269 Mente et al. (20) and updated with a larger sample size in 2014 (19). Similar to the 270 present study, they performed a historical cohort study that followed a previously 271 reported trial to assess the healing and failure of root perforations managed by the 272 orthograde placement of MTA. Using the same healing criteria as in this study, the 273 Authors found a low failure rate (85% after 9 years of follow-up) that was slightly lower 274 than our outcomes (75% after 9 years). In agreement with our findings, the healed rate 275 of larger perforations (size, >3 mm) was lower than that of smaller perforations. 276 However, none of the considered prognostic factors significantly affected the outcome. 277 The authors suggested that prognostic factors, historically considered important in the 278 pre-MTA era, might no longer be applicable post-MTA, as it provides excellent sealing 279 ability regardless of location and/or size (19). This concept seems to lose its efficacy over 280 extended follow-ups, where, as highlighted in the present study, the presence of <u>a pre-</u> 281 existing periodontal pocket and the perforation size dramatically increased the 282 probability of a reversal. Krupp et al. (2013) investigated the success rate for the repair 283 of root perforations using MTA in a retrospective study that used the same healing 284 criteria but a lower follow-up (3.4 years) (21). Only 73% of the repaired perforations 285 healed compared to 93% of the present study. The Authors identified two prognostic 286 factors for healing: the presence of a preoperative lesion at the perforation site and

287	direct contact between the perforation and the oral cavity. However, such prognostic
288	factors could not be compared with the ones of the present study or other literature
289	studies on MTA-treated root perforations. Main et al., in 2004, performed a study on the
290	healing of root canal perforations treated with MTA, showing a 100% of healed lesions
291	(18). Nevertheless, follow-up was reduced (up to 2 years), and the sample size was
292	limited (16 subjects).
293	One of the main issues that were highlighted by the present study is the long-
294	term stability of the seal provided by MTA. This material may be subjected during clinical
295	application to an inflammatory environment with a pH as low as 5.0 (28), especially
296	when in presence of a periodontal pocket, or consequent to large perforations entailing
297	increased inflammatory processes. Literature data show that a low pH might delay
298	setting processes, alter adhesion, or enhance MTA's solubility (28,29). The dissolution of
299	MTA over time when exposed to an acidic pH, which may reflect an environment caused
300	by microbial colonization, and these changes may facilitate the penetration of
301	microorganisms or their metabolic products into the periapical tissues through gaps and
302	voids along the marginal sealing (28). Future research needs to address such
303	mechanisms and to study the interactions of the material with a colonizing biofilm to
304	improve its performances on the long term.
305	One of the possible limitations of this study was that a single, experienced
306	endodontist performed all treatments using magnification. Given the intrinsic difficulties
307	of managing treatment of perforations, experience and good visualization of the
308	operative site may have played a role in improving treatment outcomes. Despite that,
309	the failure rates at the last follow-up (14 years) are not very promising. This observation

310 may entail that material behavior over a long time might be unsatisfactory, contrarily to

311 its short and medium-term performances.

312	Another possible bias was using calcium hydroxide to manage the perforation's
313	bleeding. Increased bleeding may indicate inflammation in the tissues around the
314	perforation; however, in most situations, little bleeding is present (30). In the present
315	study, MTA was immediately applied to the perforation, with only a few cases requiring
316	the application of calcium hydroxide powder prior to MTA to control bleeding, as
317	described by Yildirim et al. (31).
318	
319	CONCLUSIONS
220	

320	The present study results show that the risk of recurrent problems in healed
321	MTA-treated root canal perforations increases over time. If the reversal probability was
322	low at 5-year follow-up (6%), it increased up to 62% after 14-years. This finding highlights
323	the necessity to study and improve the long-term material behavior (especially under
324	acidic conditions of the microenvironment and microbial colonization) to increase the
325	longevity of perforation treatments. Furthermore, earlier prognosis criteria for
326	perforated teeth may need to be re-evaluated because of this evidence.
327	

328 ACKNOWLEDGMENTS

329 The authors deny any conflicts of interest related to this study.

330	REFER	RENCES
331	1	Borges ÁH, Bandeca MC, Tonetto MR, et al. Portland Cement Use in Dental Root
332	Perf	orations: A Long Term Follow-up. Case Rep Dent 2014;2014:1–5.
333	2	Tsesis I, Rosenberg E, Faivishevsky V, et al. Prevalence and Associated Periodontal
334	State	us of Teeth with Root Perforation: A Retrospective Study of 2,002 Patients' Medical
335	Reco	ords. J Endod 2010;36(5):797–800.
336	3	Gorni FG, Gagliani MM. The outcome of endodontic retreatment: a 2-yr follow-
337	up. J	Endod 2004;30(1):1–4.
338	4	Estrela C, Decurcio DDA, Rossi-Fedele G, et al. Root perforations: a review of
339	diag	nosis, prognosis and materials. Braz Oral Res 2018;32(suppl 1).
340	5	Kvinnsland I, Oswald RJ, Halse A, et al. A clinical and roentgenological study of 55
341	case	s of root perforation. Int Endod J 1989;22(2):75–84.
342	6	Clauder T, Shin S-J. Repair of perforations with MTA: clinical applications and
343	mec	hanisms of action. Endodontic Topics 2006;15(1):32–55.
344	7	Kaushik A, Talwar S, Yadav S, et al. Management of iatrogenic root perforation
345	with	pulp canal obliteration. Saudi Endod J 2014;4(3):141.
346	8	Fuss Z, Trope M. Root perforations: classification and treatment choices based on
347	prog	nostic factors. Dental Traumatology 1996;12(6):255–64.
348	9	Senthilkumar V, Subbarao C. Management of root perforation: A review. J Adv
349	Phar	rm Res 2017;7(2):4.
350	10	Torabinejad M, Hong CU, McDonald F, et al. Physical and chemical properties of a
351	new	root-end filling material. J Endod 1995;21(7):349–53.

- 352 11 Torabinejad M, Parirokh M, Dummer PMH. Mineral trioxide aggregate and other
- 353 bioactive endodontic cements: an updated overview–part II: other clinical applications
- and complications. Int Endod J 2018;51(3):284–317.
- 355 12 Ford TRP, Torabinejad M, McKendry DJ, et al. Use of mineral trioxide aggregate
- 356 for repair of furcal perforations. Oral Surg Oral Med Oral Pathol Oral Radiol
- 357 1995;79(6):756–63.
- 35813Niu LN, Jiao K, Zhang W, et al. A review of the bioactivity of hydraulic calcium
- 359 silicate cements. J Dent 2014;42(5):517–33.
- 360 14 Prati C, Gandolfi MG. Calcium silicate bioactive cements: Biological perspectives
- and clinical applications. Dent Mater 2015;31(4):351–70.
- 362 15 Meschi N, Li X, Van Gorp G, et al. Bioactivity potential of Portland cement in
- 363 regenerative endodontic procedures: From clinic to lab. Dent Mater 2019;35(9):1342-
- 364 50.
- 365 16 Holland R, Otoboni Filho JA, de Souza V, et al. Mineral Trioxide Aggregate Repair
- 366 of Lateral Root Perforations. J Endod 2001;27(4):281–4.
- 367 17 Al-Daafas A, Al-Nazhan S. Histological evaluation of contaminated furcal
- 368 perforation in dogs' teeth repaired by MTA with or without internal matrix. Oral Surg
- 369 Oral Med Oral Pathol Oral Radiol. 2007;103(3):e92–9.
- 370 18 Main C, Mirzayan N, Shabahang S, et al. Repair of Root Perforations Using
- 371 Mineral Trioxide Aggregate: A Long-term Study. J Endod. 2004;30(2):80-83.
- 372 19 Mente J, Leo M, Panagidis D, et al. Treatment Outcome of Mineral Trioxide
- 373 Aggregate: Repair of Root Perforations—Long-term Results. J Endod 2014;40(6):790–6.
- 374 20 Mente J, Hage N, Pfefferle T, et al. Treatment Outcome of Mineral Trioxide
- Aggregate: Repair of Root Perforations. J Endod 2010;36(2):208–13.

- 376 21 Krupp C, Bargholz C, Brüsehaber M, et al. Treatment Outcome after Repair of
- 377 Root Perforations with Mineral Trioxide Aggregate: A Retrospective Evaluation of 90
- 378 Teeth. J Endod 2013;39(11):1364–8.
- 279 22 Pontius V, Pontius O, Braun A, et al. Retrospective Evaluation of Perforation
- 380 Repairs in 6 Private Practices. J Endod 2013;39(11):1346–58.
- 381 23 Gorni FG, Andreano A, Ambrogi F, et al. Patient and Clinical Characteristics
- 382 Associated with Primary Healing of latrogenic Perforations after Root Canal Treatment:
- Results of a Long-term Italian Study. J Endod 2016;42(2):211–5.
- 384 24 R Core Team (2020). European Environment Agency. Available at:
- 385 https://www.eea.europa.eu/data-and-maps/indicators/oxygen-consuming-substances-
- in-rivers/r-development-core-team-2006. Accessed March 7, 2022.
- 387 25 Singer JD, Willett JB. Applied longitudinal data analysis: modeling change and
- 388 event occurrence. Oxford New York Auckland: Oxford University Press; 2003.
- 389 26 Schemper M, Smith TL. A note on quantifying follow-up in studies of failure time.
- 390 Control Clin Trials 1996;17(4):343–6.
- 391 27 Ghali WA, Quan H, Brant R, et al. Comparison of 2 methods for calculating
- adjusted survival curves from proportional hazards models. J Am Med Assoc
- 393 2001;286(12):1494–7.
- 394 28 Shie MY, Huang TH, Kao CT, Huang CH, Ding SJ. The effect of a physiologic
- 395 solution pH on properties of white mineral trioxide aggregate. J Endod 2009;35(1):98-
- 396 <u>101.</u>
- 397 29 Lee YL, Lee BS, Lin FH, Lin AY, Lan WH, Lin CP. Effects of physiological
- 398 environments on the hydration behavior of mineral trioxide aggregate. Biomaterials
- <u>399</u> <u>2004;25: 787–93.</u>

- 400 30 Li Z, Cao L, Fan M, et al. Direct Pulp Capping with Calcium Hydroxide or Mineral
- 401 Trioxide Aggregate: A Meta-analysis. J Endod 2015;41(9):1412–7.
- 402 31 Yildirim G, Dalci K. Treatment of lateral root perforation with mineral trioxide
- 403 aggregate: a case report. Oral Surg Oral Med Oral Pathol Oral Radiol Endod
- 404 2006;102(5):e55-58.
- 405

Journal Prevention

- 406 **Table 1.** Characteristics of the cohort of 124 teeth treated for perforations between 1999
- 407 and 2009 at the Unit of Endodontics, DMCO San Paolo, Milan, Italy. P-values according to
- 408 Fisher's test (p<0.05). <u>Analyses were performed at the second-year follow-up.</u>
- 409

	healed N (%)	non-healing N (%)	total N (%)	p-value
Age				0.3
≤ 50 years	101 (94)	7 (6)	108 (87)	
>50 years	14 (88)	2 (12)	16 (13)	
Gender			X	1
Male	61 (92)	5 (8)	66 (53)	
Female	54 (93)	4 (7)	58 (48)	
Tooth location			0,	0.3
Anteriors	17 (100)	0 (0)	17 (14)	
Premolars	12 (86)	2 (14)	14 (11)	
Molars	86 (92)	7 (8)	93 (75)	
Probing				0.003
Negative	74 (99)	1 (1)	75 (60)	
Positive	41 (84)	8 (16)	49 (40)	
Perforation site				0.2
Coronal	58 (97)	2 (3)	60 (48)	
Middle third	53 (88)	7 (12)	60 (48)	
Apical	4 (100)	0 (0)	4 (4)	
Perforation size				0.17
≤1 mm	12 (100)	0 (0)	12 (10)	
2-3 mm	74 (95)	4 (5)	78 (63)	
>3 mm	29 (85)	5 (15)	34 (27)	
Total	115 (93)	9 (7)	124(100)	

Table 2. Discrete-time survival analysis of dental perforation <u>reversal</u> in 115 healed teeth

- 412 (follow-up was curtailed at 14 years post-treatment).

	NI (9/)	Univariate		Multiple				
Predictors of <u>reversal</u>	N (%) recurring			Bootstrap				-
• • •		HR	(95% CI)	HR	(95% CI)	p-value	HR (95% CI)
Age								
≤50 years	43/101 (43)							
>50 years	5/14 (36)	0.9	(0.3-2.2)	0.9	(0.3-2.1)	0.77	0.8	(0.2-1.9)
Gender								
Male	25/61 (41)							
Female	23/54 (43)	1.1	(0.6-1.9)	0.9	(0.5-1.6)	0.70	1.0	(0.5-1.7)
Tooth Location					\sim			
Anterior and Premolar	8/29 (31)							
Molar	39/86 (45)	1.7	(0.9-3.8)	1.6	(0.7-3.7)	0.26	1.5	(0.7-3.7)
Probing			0					
Negative	21/74 (28)							
Positive	27/41 (66)	3.6	(2.0-6.4)	3.3	(1.8-6.0)	<0.001	2.5	(1.4-4.6)
Perforation site								
Coronal	25/58 (43)							
Middle third and Apical	23/57 (40)	0.90	(0.51-1.60)	1.0	(0.5-1.9)	0.96	1.1	(0.6-2.2)
Perforation size	9							
≤3mm	25/86 (29)							
>3mm	23/29 (79)	4.1	(2.3-7.3)	4.1	(2.3-7.4)	<0.001	3.2	(1.9-5.9)

416 **Figure 1.** <u>Survival probability (95% CI), number of non-healing events and cumulative</u>

417 <u>number of censoring.</u>



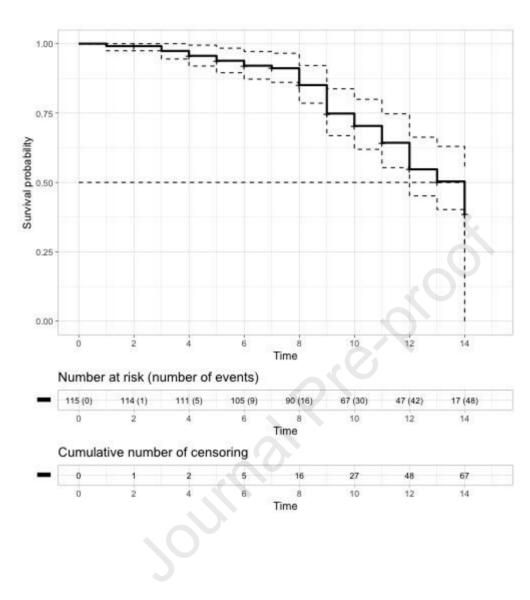

- 420 **Figure 2.** <u>Reversal</u>-free probability curves according to probing levels and perforation
- 421 size. The corrected group prognosis method was adjusted for the fourteen-year follow-
- 422 up (26).
- 423

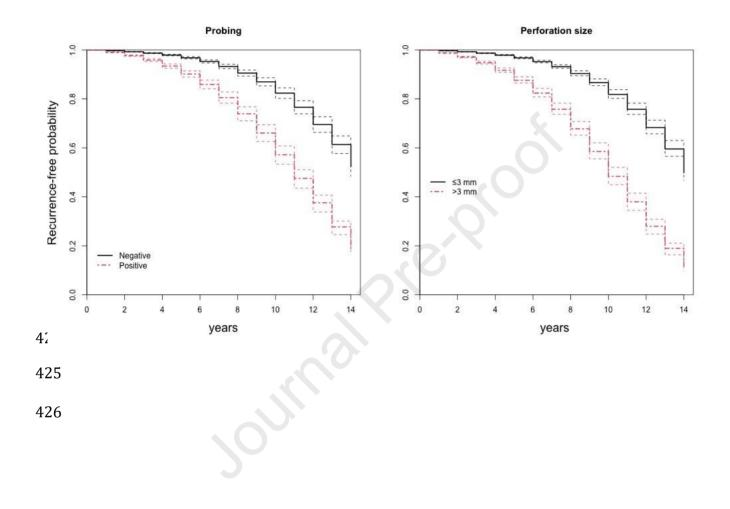

- 427 **Figure 3.** A first lower molar with a perforation in the coronal third has been sealed by
- 428 MTA (a); in the x-ray at the follow-up after 2 years, it might be considered a favourable
- 429 progression (b). On the contrary, the 8 years follow-up shows a clear failure (c) that was
- 430 also assessed by cone-beam computed tomography (CBCT) (d).
- 431

