

Extravascular papillary endothelial hyperplasia mimicking soft tissue sarcoma in 2 cats: a potential diagnostic pitfall

Journal of Veterinary Diagnostic Investigation
2022, Vol. 34(3) 552–557
© 2022 The Author(s)
Article reuse guidelines:
sagepub.com/journals-permissions
DOI: 10.1177/10406387221079845
jvdi.sagepub.com

Francesco Godizzi,¹  Mario Caniatti,¹  Elisabetta Treggiari,
Giorgio Romanelli, Ugo Bonfanti, Gabriele Ghisleni, Paola Roccabianca

Abstract. Papillary endothelial hyperplasia (PEH) is a rare soft tissue lesion arising from excessive reactive endothelial cell proliferation described in humans, dogs, and horses. PEH is considered a diagnostic challenge in humans, in which it is frequently misdiagnosed as angiosarcoma. We describe here PEH that developed at injection sites in 2 cats that were initially misdiagnosed as feline injection-site sarcoma by cytology and as subcutaneous angiosarcoma by histopathology. Morphologic features included sharp demarcation from surrounding tissues, and a layered microscopic architecture with an outer fibrous capsule from which emerged fibrovascular stalks covered by a monolayer of factor VIII-related antigen and CD31-positive flat-to-plump endothelial cells. Both lesions had a cystic core containing abundant erythrocytes and fibrin. PEH lesions did not recur in either case. Immunohistochemistry for α -smooth muscle actin and desmin demonstrated that the capsule was devoid of smooth muscle cells, excluding an intravascular origin. PEH in these cats was hypothesized to have developed extravascularly following trauma related to injection. We wish to provide awareness of PEH in domestic cats and of the risk of misdiagnoses leading to overtreatment.

Keywords: angiosarcoma; feline; endothelial cells; feline injection-site sarcoma; hyperplasia; papillary endothelial hyperplasia.

Papillary endothelial hyperplasia (PEH) is a rare disease derived from excessive intravascular endothelial cell proliferation; PEH has been described in humans,^{1,2,7,12} dogs,⁸ and horses.¹³ The diagnosis of PEH relies on the microscopic finding of a well-demarcated lesion composed of papillary projections of reactive endothelium supported by fibrovascular stalks and intimately associated with organized fibrin.^{1,2,7,8,12,13} PEH represents a diagnostic challenge for pathologists because it is often misdiagnosed as malignancy and especially as angiosarcoma (AS) on both cytology^{5,9,11,14,17,22,24} and histopathology.^{8,12} Formerly known as “Masson tumor” from the name of the pathologist who first identified this entity,²⁰ PEH was originally considered a neoplastic lesion. Currently, it is interpreted as an excessive or abnormal response to thrombus organization.^{1,12,18} PEH development seems to be associated with generic vascular trauma with subsequent inflammation and an excessive tissue repair reaction; the organizing thrombus functions as a matrix for the development of papillary structures.^{1,7,12,18}

Here we describe cases of PEH in 2 cats. An 8-y-old, castrated male domestic shorthaired cat (case 1) was presented with a left thigh intramuscular mass with inguinal lymphadenopathy. May-Grünwald/Giemsa-stained fine-needle aspirate preparations of the mass were moderately cellular, with a bloody background, and a prevalent population of plump,

spindle-to-round cells occasionally arranged in cohesive groups (Fig. 1). Cells had an intermediate nuclear:cytoplasmic ratio and light-blue cytoplasm with occasional small clear vacuoles. Nuclei were oval, with coarsely clumped, irregularly distributed chromatin, and occasionally contained multiple, small, prominent nucleoli. Occasional multinucleate giant spindle cells were present (Fig. 1, inset). Mitotic figures were rare and morphologically normal. Anisocytosis and anisokaryosis were moderate. In addition, some macrophages with erythrophagocytosis, and mild lymphocytic inflammation, were observed. A generic diagnosis of soft tissue sarcoma was made.

The limb was amputated and submitted with the inguinal lymph node for histopathology. Grossly, a 5 × 4.8 × 4.3-cm sharply demarcated soft mass was observed in the femoral biceps. On cut surface, the lesion was multiloculated and

Department of Veterinary Medicine (DIMEVET), University of Milan, Lodi (LO), Italy (Godizzi, Caniatti, Roccabianca); CSVET Centro Specialistico Veterinario, Milan, Italy (Treggiari, Romanelli); Laboratorio MyLav - La Vallonea, Rho (Milan), Italy (Bonfanti); Clinical pathology consultant, Morbio Inferiore, Switzerland (Ghisleni).

¹Corresponding author: Francesco Godizzi, Department of Veterinary Medicine (DIMEVET), University of Milan, Via dell'Università, 6, 26900 Lodi (LO), Italy. francesco.godizzi@unimi.it



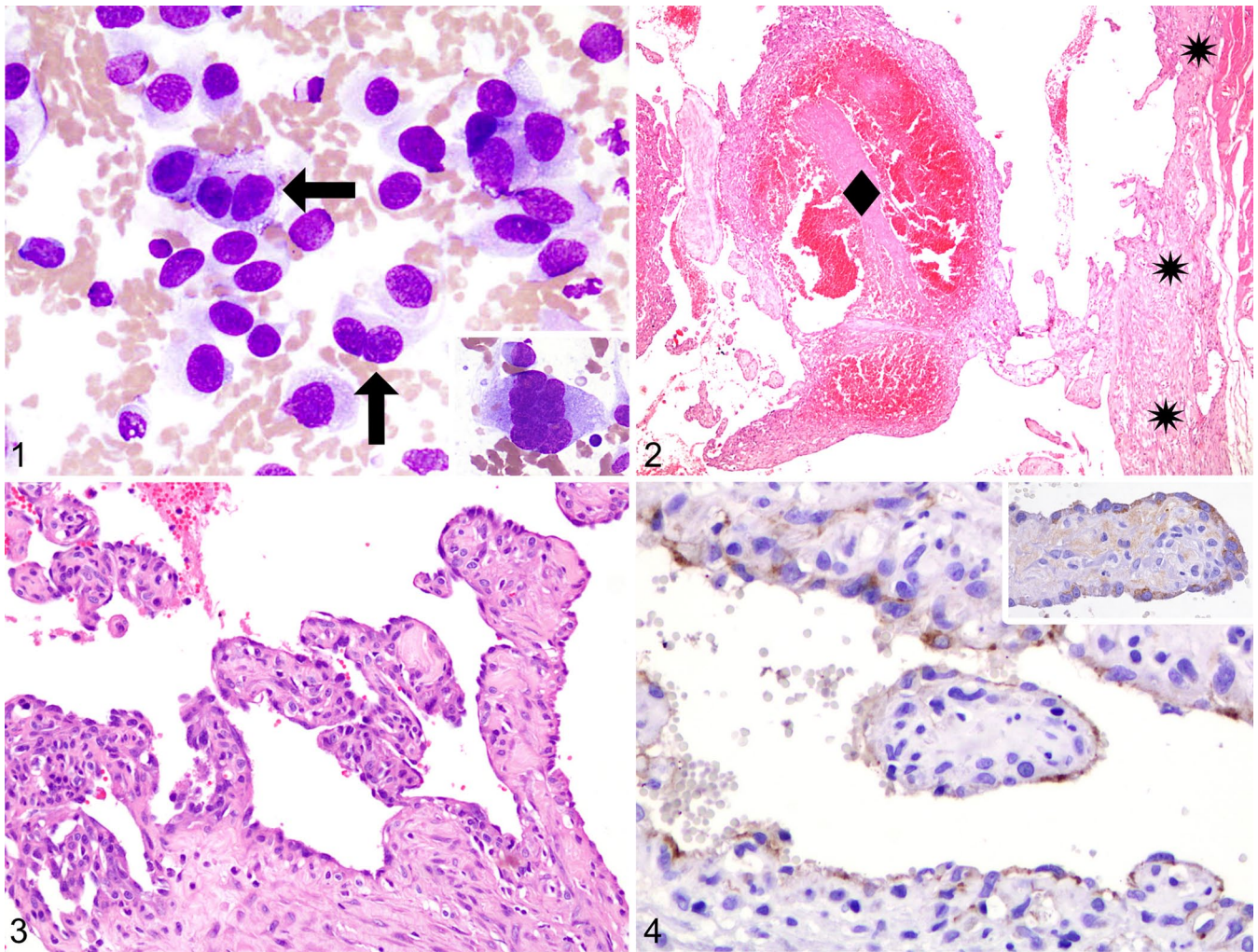

Figures 1–4. Cytologic, histologic, and immunohistochemical features of feline papillary endothelial hyperplasia (PEH) in 2 cats. **Figure 1.** Fine-needle aspiration cytology from an intramuscular femoral biceps lesion consistent with PEH in case 1. A moderately cellular sample with a hemorrhagic background. Bland-to-plump, spindle-to-round cells with light-blue, occasionally vacuolated cytoplasm; oval nuclei with granular chromatin are present. Two binucleate cells are visible (arrows). Rare small mature lymphocytes, monocytes, and neutrophils are admixed with the main cell population. May-Grünwald/Giemsa (MGG) stain. Inset: multinucleate giant spindle cell (interpreted as a myofibroblast). MGG stain. **Figure 2.** Tissue section from a subcutaneous left thoracic mass consistent with PEH in case 2. The lesion is sharply demarcated from surrounding tissues and has a specific layered architecture with an outer capsule (stars) from which emerge fibrovascular stalks. The core of the lesion is composed of abundant blood and fibrin (diamond). H&E. **Figure 3.** Tissue section from an intramuscular lesion of the femoral biceps in case 1, consistent with PEH. Fibrovascular papillary projections covered by a monolayer of flat-to-plump endothelial cells, infiltrated by small mature lymphocytes and macrophages. H&E. **Figure 4.** Tissue section from an intramuscular lesion of the femoral biceps in case 1, consistent with PEH. Variable cytoplasmic expression of CD31 by endothelial cells covering fibrovascular stalks. Fibroblasts and inflammatory cells infiltrating the stalks are negative. Anti-CD31 immunoperoxidase stain, diaminobenzidine chromogen, hematoxylin counterstain. Inset: endothelial cells expressing granular cytoplasmic factor VIII-related antigen. In the supporting stroma, accumulation of weak factor VIII-related antigen-positive fibrin is visible. Anti-factor VIII-related antigen immunoperoxidase stain, diaminobenzidine chromogen, hematoxylin counterstain.

dark-red, contained blood and fibrin clots, and was bordered by a fibrous capsule. Representative samples were fixed in 10% neutral-buffered formalin and processed routinely for histopathology. H&E-stained tissue sections showed an expansile, encapsulated mass with a highly cellular periphery. The lesion had a specific layered architecture with an external capsule composed of reactive fibroblasts and

collagen from which emerged fibrovascular stalks covered by reactive endothelium and delimiting irregular vascular channels (Fig. 2). The central core was composed of blood and fibrin clots representing 80% of the mass (Fig. 2). Vascular papillae were intimately associated with large numbers of fibrin thrombi at various stages of organization (Fig. 2). Vascular channels were lined by, and papillary structures were

covered by, a single layer of polygonal-to-spindle-shaped, plump endothelial cells with intermediate-to-high nuclear:cytoplasmic ratio and a variable amount of faintly eosinophilic cytoplasm (Fig. 3). Nuclei were oval, with finely stippled to vesicular chromatin, and 1 or 2 basophilic, round, prominent nucleoli. Less than 5% of cells displayed moderate anisocytosis, anisokaryosis, and multinucleation. Mitotic figures were 2 in ten 400 \times magnification fields (2.37 mm²) and were morphologically normal. The fibrovascular stalks and capsule were multifocally infiltrated by small mature lymphocytes, plasma cells, and macrophages that occasionally demonstrated erythrophagocytosis. Tissues adjacent to the lesion were diffusely edematous but lesion free. The lymph node was reactive with blood reabsorption. Gross and microscopic findings were initially interpreted as primary intramuscular AS. However, a lack of tissue infiltration with sharp demarcation, a specific layered architecture, vascular structures lined by a single layer of cells, minimal cellular atypia, lack of necrosis, and the abundant fibrin thrombi were incompatible with the initial diagnosis. The case was reviewed thoroughly, and the features of the lesion were consistent with a diagnosis of PEH.^{1,2,7,8,12,13}

The cat was euthanized 9 mo post-surgery, following the detection of pulmonary nodules on thoracic radiographs, consistent with bronchogenic carcinoma in imaging, not confirmed on cytology nor histopathology. An autopsy was not permitted.

Following the diagnosis of one case of PEH in a cat, we searched the electronic archives of the biopsy service of the Department of Veterinary Medicine of Milan (DIMEVET; 1998–2021) for feline cutaneous or subcutaneous AS. We retrieved and reassessed 29 cases. In 1 of 29 cases (designated case 2), microscopic features paralleled the lesions of case 1 and were consistent with PEH. The lesion was a 6 \times 7 \times 5-cm subcutaneous mass on the left thorax from a 16-y-old, castrated male domestic shorthaired cat. The cat had a history of injection at the site of development. Prior to surgery and histopathology, a fine-needle aspirate was obtained by the referring veterinarian and was diagnosed as feline injection-site sarcoma (FISS). The lesion was removed surgically and submitted for routine histopathology and diagnosed as AS. Three months after surgery, the cat developed a cytologically confirmed cutaneous large-cell lymphoma at the site of the surgical scar and was successively lost to follow-up. Microscopic reassessment of the other cases confirmed AS in 28 of 29 cats. Of these, 12 were cutaneous, 11 were subcutaneous, and 5 were cutaneous-to-subcutaneous. No primary intramuscular AS was recorded.

Sections from representative areas of the lesions in both cases were immunolabeled with anti-factor VIII-related antigen and anti-CD31 antibodies, as described previously.³ Endothelial cells were diffusely factor VIII-related antigen- and CD31-positive with moderate-to-low intensity (Fig. 4), confirming a vascular origin of lining cells and paralleling PEH staining patterns that have been described previously.¹

Sections were also immunolabeled with anti- α -smooth muscle actin (α -SMA; M0851-1A4, monoclonal mouse, 1:2,000; Dako) and anti-desmin (ab32362, monoclonal rabbit, 1:5,000; Abcam) antibodies to assess their expression and the origin of the spindle cells in the capsule and in fibrovascular stalks. Scattered spindle cells in the capsule and numerous spindle cells in fibrovascular stalks were diffusely and intensely α -SMA-positive and desmin-negative (Figs. 5, 6). Accordingly, the presence of smooth muscle was ruled out, confirming the extravascular origin of the lesions. α -SMA-positive spindle cells were interpreted as myofibroblasts or pericytes (for those in the subendothelial lining).

To our knowledge, PEH has not been reported previously in domestic cats. PEH develops frequently in soft tissues of the extremities and represents 2–4% of soft tissue vascular lesions of the skin in humans and dogs.^{2,8,12} Despite its putative rarity, the true frequency of PEH in cats is unknown because of a lack of awareness of its existence. In our 2 cases, the histopathologic findings prompted the misdiagnosis of primary AS, paralleling what is frequently reported for PEH in humans.¹² However, the microscopic aspects of AS, including lack of demarcation, infiltrative growth, endothelial multi-layering, possible solid tumor growth, necrosis, and marked cellular atypia with high mitotic activity and atypical mitoses,^{8,15} were missing in both of our cases of feline PEH. The main features that prompted the suspicion of a benign lesion were the sharp demarcation from normal tissue associated with a fibrous capsule and the lack of infiltrative growth. Diagnostic microscopic findings of PEH in both cats included a papillary proliferative pattern and the association of endothelial cells with the thrombotic material, all features that closely resembled those reported in human cases.^{1,2,7,8,12,13} Notably, the lesions had a specific layered architecture with an external capsule from which emerged fibrovascular stalks covered by reactive endothelium, and a central core composed of blood and fibrin clots. Moreover, the lesions had a characteristically low cellularity, given that the hemorrhagic and thrombotic core comprised >80% of the lesion.

Three types of PEH have been described in humans: a primary or “pure” form arising in a normal-to-dilated blood vessel, most often a vein; a secondary or “mixed” form occurring as a focal change within a preexisting vascular lesion; and a rare “extravascular” form arising within a hematoma.¹² In primary human PEH, the capsule has been reported to contain smooth muscle cells or elastic fibers as residual components of a preexisting vessel wall.⁷ Immunohistochemistry demonstrated the absence of smooth muscles in the capsule in both of our cases, excluding an intravascular origin of the PEH lesions.

In humans, hemangioma is the most common preexisting vascular lesion from which PEH can develop.¹² Additionally, PEH can morphologically resemble sinusoidal hemangioma, a type of hemangioma composed of thin-walled cavernous vessels arranged in a sinusoidal pattern in which papillae



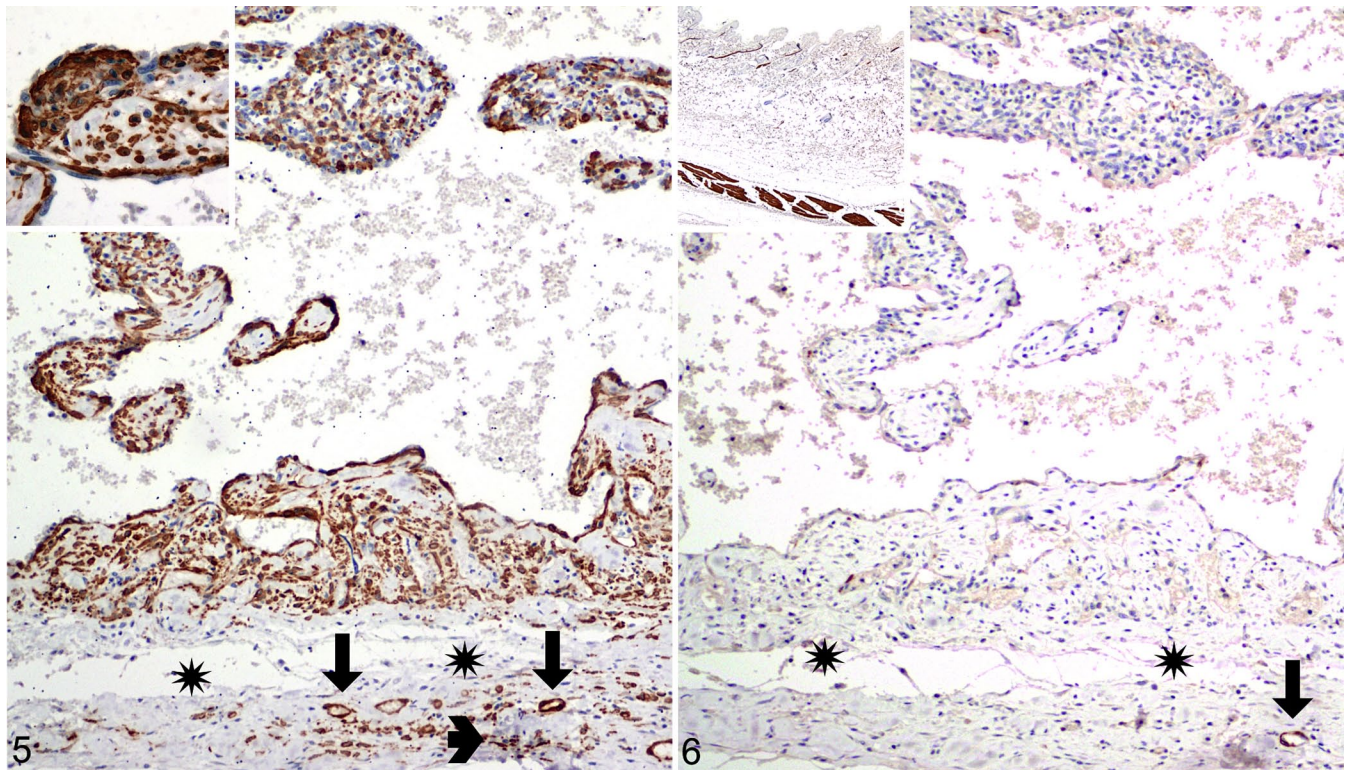

Figures 5, 6. Immunohistochemical expression of alpha-smooth muscle actin (α -SMA) and desmin in a left subcutaneous thoracic mass in a case of feline papillary endothelial hyperplasia (PEH) in case 2. **Figure 5.** The capsule (stars) is characterized by lack of expression of α -SMA by most of the spindle cells, consistent with reactive fibroblasts. A few spindle cells expressing α -SMA constitute the walls of vessels (arrows) or are scattered cells interpreted as myofibroblasts (short arrow). Fibrovascular stalks contain numerous α -SMA-positive and desmin-negative spindle cells that, according with site and morphology, are consistent with myofibroblasts or pericytes (the latter in the subendothelial lining of the lesion). Anti- α -SMA, immunoperoxidase stain, diaminobenzidine chromogen, hematoxylin counterstain. Inset: note the negativity of endothelial cells covering the papillae and the presence of numerous positive cells consistent with myofibroblasts in the core of the stalks and with pericytes in the subendothelial lining. Anti- α -SMA, immunoperoxidase stain, diaminobenzidine chromogen, hematoxylin counterstain. **Figure 6.** The spindle cells in the capsule (stars) and papillae are desmin-negative with the exception of smooth muscle cells of the wall of a small vessel (arrow). Anti-desmin, immunoperoxidase stain, diaminobenzidine chromogen, hematoxylin counterstain. Inset: cutaneous surface over the mass with diffuse strong positivity for cutaneous muscle and arrector pili muscles. Anti-desmin, immunoperoxidase stain, diaminobenzidine chromogen, hematoxylin counterstain.

covered by endothelial cells are frequently present.⁴ Interestingly, descriptions of the coexistence of sinusoidal hemangioma and PEH have been published recently, showing that these lesions share microscopic features and pathogenesis.⁶ Cutaneous hemangioma has been reported rarely in cats²¹; intramuscular hemangioma, sinusoidal hemangioma, or hemangiomas with papillary formation appear not to have been described in cats. Histologically, well-formed, orderly, blood-filled vascular structures closely resembling normal blood vessels were not identified in either of our cases.^{4,8,21} Additionally, the history in both cats was that of a lesion developing following injection, and no preexisting lesions were reported by owners or referring practitioners. Thus, hemangioma was reasonably excluded as a possible preexisting lesion or differential diagnosis for PEH in both cases. PEH arising from vascular malformations has been reported in humans.⁷ No microscopic findings consistent with a preexisting vascular malformation were found in either of our

cases. Ultimately, both lesions were interpreted as extravascular and most likely derived from injection-related trauma with hematoma development.¹² The shared history of an injection at the site of development is consistent with this hypothesis, and the injections may have induced the emergence of factors facilitating PEH development. Based on the reactive nature of these lesions, we hypothesized that α -SMA-positive cells could be either myofibroblast (most of the cells forming the stalks) or pericytes (cells in the subendothelial lining of the lesion).

Notably, the lesions were associated with lymphoplasmacytic infiltrates in the capsule and the fibrovascular stalks. This finding is unusual in human PEH,¹² but inflammation is commonly reported in injection-site lesions in cats.¹⁶ Additionally, infiltration of macrophages was observed in our 2 cases, and this is a finding specifically implicated in human PEH development.¹⁸ Following generic vascular bed injuries, migrating macrophages might release fibroblast growth

factor (FGF), thus stimulating endothelial cell proliferation.¹⁸ Endothelial cells, in turn, secrete more FGF, exacerbating the effect through an autocrine loop.¹⁸

Noteworthy, the second cat developed lymphoma at the surgical scar, paralleling descriptions of primary cutaneous lymphoma developing after surgery¹⁹ or at injection sites in cats.²³

Fine-needle aspiration cytology is commonly used to investigate superficial and deep masses in domestic animals¹⁰; however, cytologic descriptions of PEH are lacking in veterinary medicine. Cytologic features of our case paralleled those reported in human PEH and included moderate cellularity, hemorrhagic background, pleomorphic spindle-to-round cells, hyperchromatic nuclei, and prominent nucleoli.^{5,9,11,14,17,22,24} In human medicine, these findings are nonspecific and have driven various interpretations including reactive-to-malignant vascular lesions or various types of carcinoma.^{5,9,11,14,17,22,24} In our 2 cases, initial cytologic findings led to the erroneous but understandable diagnostic hypothesis of FISS because cytologic findings were consistent and because FISS represents a frequent sequela of injection in cats.^{16,25} The finding of multinucleate giant cells, also observed on cytology from a human PEH case,¹¹ and lymphocytic inflammation, were observed in both cats and are common cytologic features of FISS.¹⁶ Moreover, the cytologic observation of erythrophagocytosis, and neoplastic aggregates of cohesive cells, are cytologic criteria described in epithelioid AS in dogs, thus explaining the inclusion of AS among the list of differentials in these cats.³

According to the human literature, there are some cytologic characteristics that, taken together, albeit nonspecific, are considered diagnostic clues of PEH. These include the hemorrhagic background,^{5,9,11,14,17,22,24} variable presence of fibrin,^{5,24} acinar-to-papillary architecture with cells surrounding hyaline stalks,^{9,11,14,17} and the coexistence of spindle and round-to-polygonal cells.^{9,11,17,22,24} The spindle cells line the capillary networks or are scattered in the background; round cells often surround hyaline cores.¹¹ The cytology of PEH in the 2 cats had a hemorrhagic background and a population of plump spindle-to-round cells occasionally arranged in loosely cohesive groups, not arranged in an acinar or papillary architecture surrounding fibrin cores. In human reports, the cytologic finding of spindle mono- and multinucleate cells is described but not interpreted.^{5,9,11,14,17,22,24} Based on immunohistochemical results (α -SMA-positive, desmin-negative cells), the origin of spindle cells described in our cases is consistent with myofibroblasts. Our report confirms that, as in human medicine, cytology alone is nonspecific, does not warrant a definitive diagnosis, and might lead to false-positive diagnoses.

In our 2 cases, cytology and histology led to misdiagnoses of FISS and AS, respectively. FISS is a well-known, malignant, and locally aggressive tumor that has been associated most commonly with injections in cats (it develops in 1–10 of every 10,000 vaccinated cats),^{16,25} thus a misdiagnosis is

possible. On the other hand, primary feline cutaneous and subcutaneous ASs are rare, and to our knowledge, primary intramuscular AS has not been reported in domestic cats.¹⁵ These observations were confirmed by review of our caseload, in which no intramuscular AS were found, and only 29 cases of cutaneous and subcutaneous ASs were found over a 24-y period (in a total of 6,333 feline biopsies). In domestic cats, the systematic data regarding the frequency of local recurrence and metastasis, treatment, and prognosis of ASs are fragmentary.¹⁵ Despite this, researchers have suggested that AS could warrant multimodal therapy, including aggressive surgical resection, radiotherapy, and chemotherapy.¹⁵ On the contrary, PEH has an excellent prognosis after simple surgical excision⁷; thus, the identification of PEH, and more specifically its differentiation from FISS and AS on cytology and from AS on histopathology, is critical to avoid overtreatment in domestic cats.



Declaration of conflicting interests

The authors declared no potential conflicts of interest with respect to research, authorship, and/or publication of this article.

Funding

The authors received no financial support for the research, authorship, and/or publication of this article.

ORCID iDs

Francesco Godizzi  <https://orcid.org/0000-0001-7617-4371>
Mario Caniatti  <https://orcid.org/0000-0003-3541-1339>

References

1. Akdur NC, et al. Intravascular papillary endothelial hyperplasia: histomorphological and immunohistochemical features. *Diagn Pathol* 2013;8:167.
2. Amérgo J, Berry CL. Intravascular papillary endothelial hyperplasia in the skin and subcutaneous tissue. *Virchows Arch A Pathol Anat Histol* 1980;387:81–90.
3. Bertazzolo W, et al. Canine angiosarcoma: cytologic, histologic, and immunohistochemical correlations. *Vet Clin Pathol* 2005;34:28–34.
4. Calonje E, Fletcher CD. Sinusoidal hemangioma. A distinctive benign vascular neoplasm within the group of cavernous hemangiomas. *Am J Surg Pathol* 1991;15:1130–1135.
5. Choi Y-D, et al. Intravascular papillary endothelial hyperplasia of the chest wall misdiagnosed as a malignancy on fine needle aspiration. *Korean J Pathol* 2013;47:499–501.
6. Díaz-Flores L, et al. Sinusoidal hemangioma and intravascular papillary endothelial hyperplasia: interrelated processes that share a histogenetic piecemeal angiogenic mechanism. *Acta Histochem* 2018;120:255–262.
7. Folpe AL, Kozakewich HP. Reactive vascular proliferations. In: Goldblum JR, et al., eds. *Enzinger & Weiss's Soft Tissue Tumors*. 7th ed. Elsevier, 2019:744–747.
8. Gamlem H, Nordstoga K. Canine vascular neoplasia—histologic classification and immunohistochemical analysis of 221 tumours and tumour-like lesions. *APMIS Suppl* 2008;(125):19–40.

9. García-Macías MC, et al. Masson's vegetant intravascular hemangioendothelioma. Fine needle aspiration cytology, histology and immunohistochemistry of a case. *Acta Cytol* 1990;34:175–178.
10. Ghisleni G, et al. Correlation between fine-needle aspiration cytology and histopathology in the evaluation of cutaneous and subcutaneous masses from dogs and cats. *Vet Clin Pathol* 2006;35:24–30.
11. Handa U, et al. Cytologic diagnosis of intravascular papillary endothelial hyperplasia: a report of two cases and review of cytologic literature. *Acta Cytol* 2012;56:199–203.
12. Hashimoto H, et al. Intravascular papillary endothelial hyperplasia. A clinicopathologic study of 91 cases. *Am J Dermatopathol* 1983;5:539–546.
13. Herrera HD, et al. Intravascular papillary endothelial hyperplasia of the conjunctiva in a horse. *Vet Ophthalmol* 2003;6:269–272.
14. Jain S, et al. Intravascular papillary endothelial hyperplasia of the palate masquerading as adenoid cystic carcinoma on fine needle aspiration cytology: a potential diagnostic pitfall. *Cytopathology* 2012;23:198–200.
15. Johannes CM, et al. Hemangiosarcoma in cats: 53 cases (1992–2002). *J Am Vet Med Assoc* 2007;231:1851–1856.
16. Kliczkowska K, et al. Epidemiological and morphological analysis of feline injection site sarcomas. *Pol J Vet Sci* 2015;18:313–322.
17. Kovalovsky A, et al. Intravascular papillary endothelial hyperplasia diagnosed by fine needle aspiration: report of a case and cytology literature review. *J Cytol* 2013;30:42–45.
18. Levere SM, et al. Intravascular papillary endothelial hyperplasia: a neoplastic “actor” representing an exaggerated attempt at recanalization mediated by basic fibroblast growth factor. *J Hand Surg Am* 1994;19:559–564.
19. Madewell BR, et al. Vaccine site-associated sarcoma and malignant lymphoma in cats: a report of six cases (1997–2002). *J Am Anim Hosp Assoc* 2004;40:47–50.
20. Masson P. Hémangioendothéliome végétant intra-vasculaire [Vegetant intravascular hemangioendothelioma]. *Bull Soc Anat Paris* 1923;93:517–523. French.
21. Miller MA, et al. Cutaneous vascular neoplasia in 15 cats: clinical, morphologic, and immunohistochemical studies. *Vet Pathol* 1992;29:329–336.
22. Novak JA, et al. Fine needle aspiration cytology of papillary endothelial hyperplasia. A case report. *Acta Cytol* 1999;43:663–666.
23. Roccabianca P, et al. Cutaneous lymphoma at injection sites: pathological, immunophenotypical, and molecular characterization in 17 cats. *Vet Pathol* 2016;53:823–832.
24. Suh K-S, et al. Intravascular papillary endothelial hyperplasia of the neck masquerading as malignancy on fine-needle aspiration cytology. *Diagn Cytopathol* 2003;29:14–17.
25. Zabielska-Koczywąs K, et al. Current knowledge on feline injection-site sarcoma treatment. *Acta Vet Scand* 2017;59:47.