



DYNAMIC MANUSCRIPT

# Strategies for superior thyroid pole dissection in transoral thyroidectomy: a video operative guide

Daqi Zhang<sup>1</sup> · Tie Wang<sup>1</sup> · Hoon Yub Kim<sup>2</sup> · Ping Wang<sup>3</sup> · Gianlorenzo Dionigi<sup>4</sup> · Antonella Pino<sup>4</sup> · Hui Sun<sup>1</sup>

Received: 17 November 2019 / Accepted: 17 April 2020  
© Springer Science+Business Media, LLC, part of Springer Nature 2020

## Abstract

**Background** The dissection of the superior thyroid gland pole is challenging when using the in TransOral Endoscopic Thyroidectomy Vestibular Approach (TOETVA) due to (a) the cranio-caudal approach, (b) cranial-caudal view, and (c) the restriction of maneuverability inside the narrow neck air pocket.

**Methods** In this paper and operative video guide, a series of TOETVA's tips and tricks are presented with an emphasis on the strategies for a safe approach to the superior thyroid gland pole structures.

**Results** Management of the upper thyroid pole structures includes: (a) use of a 5 mm/30°–45° endoscope; (b) retraction ports up to the limit of the lower jaw edge; (c) lateral retraction of 1/3 of the cranial strap muscles; (d) isthmectomy; (e) cutting the sternothyroid muscle cranially for 1 cm; (f) retraction of the thyroid upwards and laterally; (g) monitoring the external branch of the superior laryngeal nerve, and (h) sealing individual vessel branches.

**Conclusion** Access to the superior thyroid pole space through the TOETVA approach presents some challenges, particularly when accessing thyroid vessels or nodules located or displaced more cranially. Strategies that enhance a critical view of the superior thyroid gland structures can protect them from damage and have the potential to improve the safety of the TOETVA and decrease potential conversion rates.

**Keywords** Transoral endoscopic thyroidectomy · Intraoperative neuromonitoring · Vestibular approach · Superior laryngeal nerve

The TransOral Endoscopic Thyroidectomy Vestibular Approach (TOETVA) has been introduced as an alternative for endoscopic endocrine neck procedures [1]. TOETVA creates no visible incision in the skin, neck and/or

other areas of the body compared to other approaches [2, 3]. There is some evidence that TOETVA facilitates the route to the anterior neck (in comparison to axillary, breast, or retro-auricular approaches) leads to reduced operative time [4, 5]. Another attraction is that bilateral procedures can be performed safely through TOETVA [6, 7]. Additional surgical anatomical knowledge for TOETVA expands understanding of spatial orientations of the neck structures [8]. TOETVA is performed with a cranial to caudal, top-down

Hui Sun and Antonella Pino have equal contributions.

**Electronic supplementary material** The online version of this article (<https://doi.org/10.1007/s00464-020-07577-6>) contains supplementary material, which is available to authorized users.

✉ Antonella Pino  
pino.antonella@virgilio.it

✉ Hui Sun  
thyroidjl@163.com

<sup>1</sup> Division of Thyroid Surgery, Jilin Provincial Key Laboratory Of Surgical Translational Medicine, Jilin Provincial Precision Medicine Laboratory of Molecular Biology and Translational Medicine On Differentiated Thyroid Carcinoma, China-Japan Union Hospital Of Jilin University, 126 Xiantai Blvd, Changchun city, Jilin province, People's Republic of China

<sup>2</sup> Department of Surgery, KUMC Thyroid Center, Korea University Hospital, Korea University College of Medicine, Seoul, Korea

<sup>3</sup> Department of Thyroid Surgery, School of Medicine, The Second Affiliated Hospital of Zhejiang University, Hangzhou, People's Republic of China

<sup>4</sup> Division for Endocrine and Minimally Invasive Surgery, Department of Human Pathology in Adulthood and Childhood "G. Barresi", University Hospital G. Martino, University of Messina, Messina, Italy

view and dissection of the thyroid and parathyroid glands, recurrent laryngeal nerve (RLN) and external branch of the superior laryngeal nerve (EBSLN) [9, 10]. The aim of this paper and operative video guide is to describe the different stages of TOETVA, showing specifically the management of the superior thyroid gland pole. This crucial step of the intervention requires optimal visual control for the surgeon, but due to the cranial to caudal, top-down view, and restriction of maneuverability inside the neck air pocket, does not allow ideal visual access to the superior thyroid pole. This detracts from the safety of the approach (Fig. 1).

## Materials and methods

The approval of an IRB/IEC is not necessary for this work.

## Equipment

TOETVA is performed under general anesthesia with naso- or oro-tracheal intubation using an electromyographic (EMG) tube (Trivantage EMG tube, Medtronic,

Jacksonville, Florida, USA). This allows for intraoperative neural monitoring (IONM). The operative room setting includes the surgeon, standing at a position near the patient's head; first assistant, sitting on the left; and a second assistant and nurse on the right. HD and IONM monitors are at the foot of the patient. Surgical instruments include: standard neck tray, Veress needle for hydro-dissection, straight vascular space probes that can create tunnels, a Kelly clamp, one 10 mm trocar, two 5 mm trocars, a 30° 5 mm scope, conventional endoscopic instruments such as a Maryland dissector, a tissue grasper, a needle holder, vascular clips, an energy-based device (EBD), suction and an endobag. Endoscopic instruments should have a length greater than 20 cm to safely access all anatomical structures of the neck (Fig. 2). The authors have used different EBDs (such as Thunderbit, Harmonic and Ligasure Maryland) according to their availability in the operating room and the surgeon's preferences.

## Endoscope

We suggest using the 5 mm endoscope because of its ubiquitous use in all 3 ports. In the case of a difficult exposure of



**Fig. 1** TOETVA is performed with a cranial to caudal, top-down view and dissection of the thyroid and parathyroid glands, RLN and EBSLNs. Visualization of the superior thyroid pole (the EBSLN, vessels and superior parathyroid glands) is limited because (i) the sternothyroid muscle covers the anatomical structures; (ii) endoscopic vision is limited by interference between the mandible and the ports; (iii) on the left side, there is interference of endoscopic vision by the laryngeal prominence and by crossover of instruments

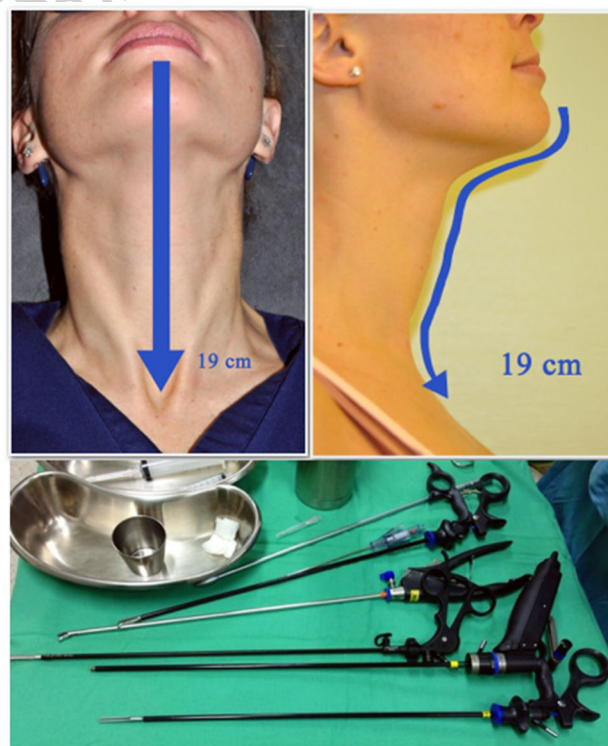

**Fig. 2** Endoscopic instrument length. Proper selection of endoscopic equipment includes material length. We measured the distance between the lower lip and the sternum in 50 consecutive female patients, aged between 20 and 40 years old. The average estimated length was  $19 \pm 5$  cm. Considering the coexisting presence of the port and instrument handle, we recommend using endoscopic instruments longer than 30 cm for safer dissection of the upper pole structures

the superior thyroid vessels, the superior laryngeal nerves or bleeding, the use of the 5 mm camera offers more modalities for display from all 3 ports. The 30° or 45° cameras are the optimal ones for a correct view (Fig. 3). The application of flexible endoscopes will favor the procedure.

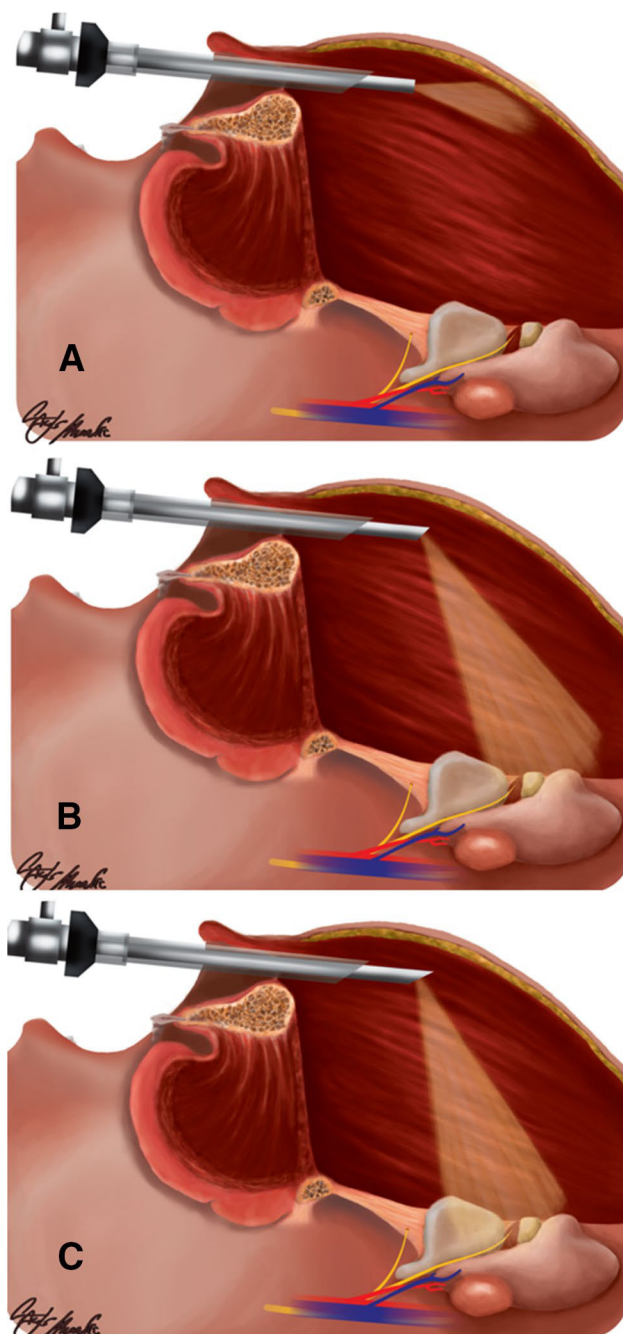

**Fig. 3** Perspectives for 0° (A), 30° (B) and 45° (C) endoscope used in TOETVA. The 30° and 45° cameras are the optimal ones for a correct view of the superior thyroid pole. Furthermore, to enhance endoscopic visualization we suggest that the ports be retracted up to the limit with the inferior edge of the jaw

## Neural monitoring

EBSLN stimulation is achieved by either (a) a percutaneously placed monopolar stimulator probe, (b) adapted Maryland dissector, or (c) a long stimulating probe [10–12] (Figs. 4, 5). The use of one or other mode of stimulation is dictated by availability in the operating room. IONM is a useful adjunct for EBSLN identification and mapping

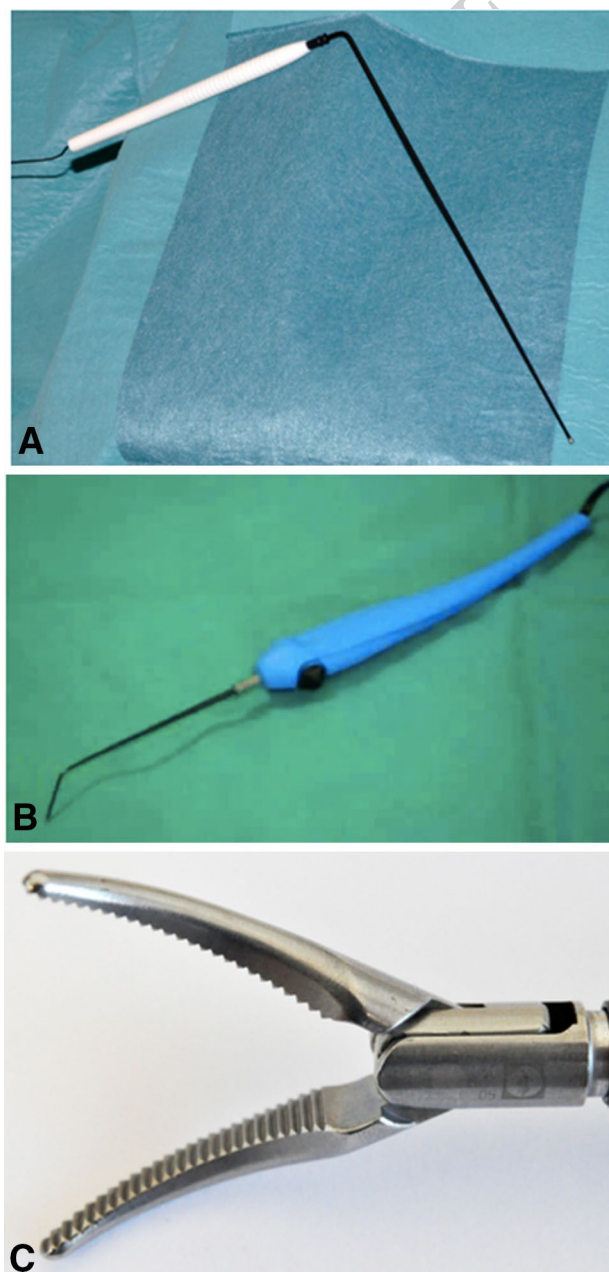

**Fig. 4** Different modes for EBSLN and RLN stimulation. EBSLN stimulation and monitoring is achieved by (A) a long stimulating probe, (B) a percutaneously placed monopolar stimulator probe, or (C) an adapted Maryland endoscopic dissector–stimulator



**Fig. 5** Details of the adapted IONM Maryland endoscopic dissector–stimulator. An endoscopic Maryland dissecting instrument (code DJ-FL05, Kangji Medical Equipment co, Ltd. China), 330 mm in length and 5 mm in diameter is used (A). The clinical engineer adapted the instrument to the IONM connective box by a cable. One end of the cable is connected to the connective box as to the traditional intermittent nerve monitoring probe (A–C). The other end is connected to the dissecting instrument. Continuous stimulation is necessary to use the instrument as a dissector and stimulator at the same time (D). The same mode of stimulation was applied for both the RLNs and EBSLNs

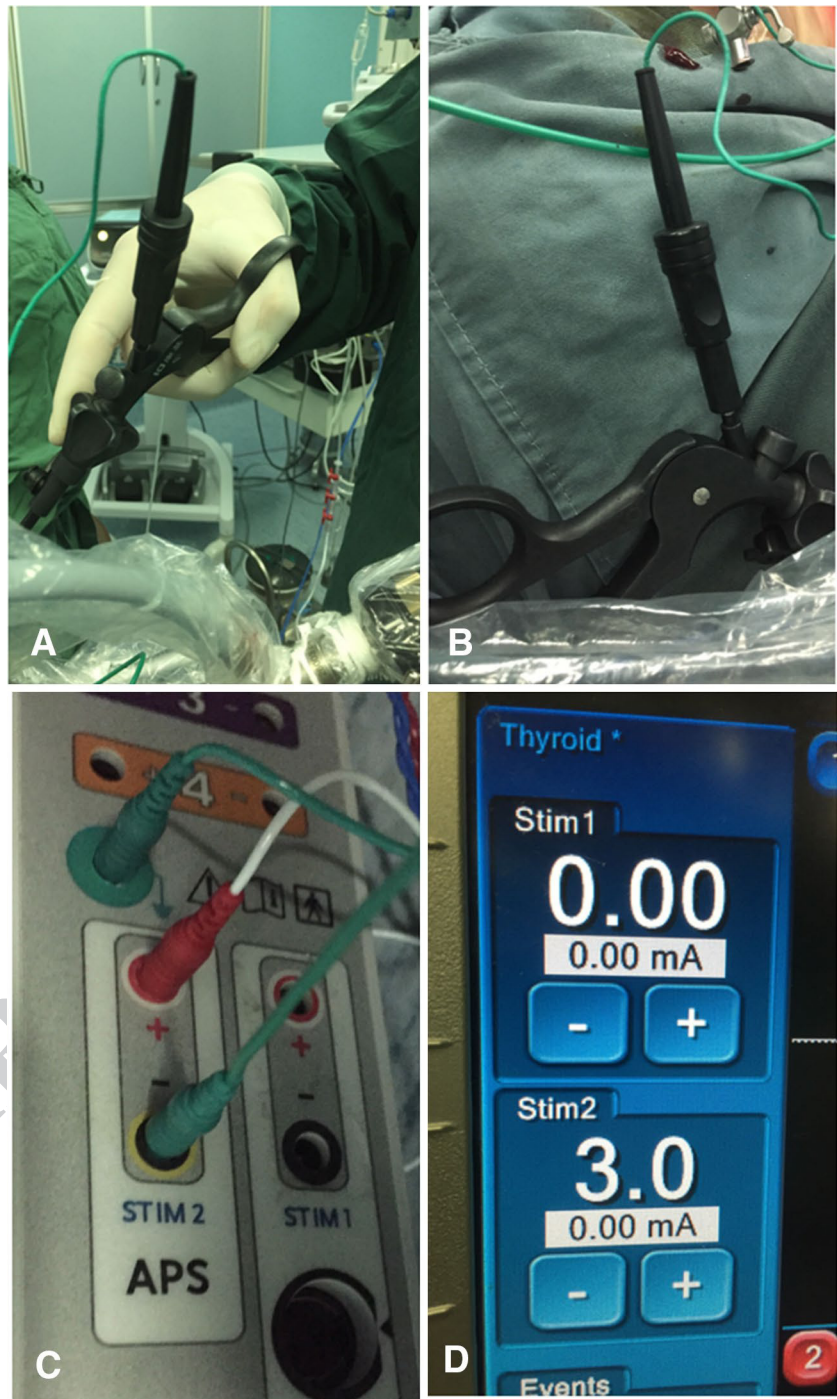

(Supplementary Video) [10–12]. The same mode of stimulation was applied for both the RLNs and EBSLNs. The event threshold was set with a reduced response threshold to identify small responses at 50  $\mu$ V [12]. Nerve monitoring was performed according to the standards of the equipment set up, induction and maintenance of anesthesia, correct tube positioning verification tests, and EMG definitions [12].

### Patient position

The patient is in a supine position with slight neck extension and in a 15°–30° Trendelenburg bed position. This position allows better direct access to organs in the neck

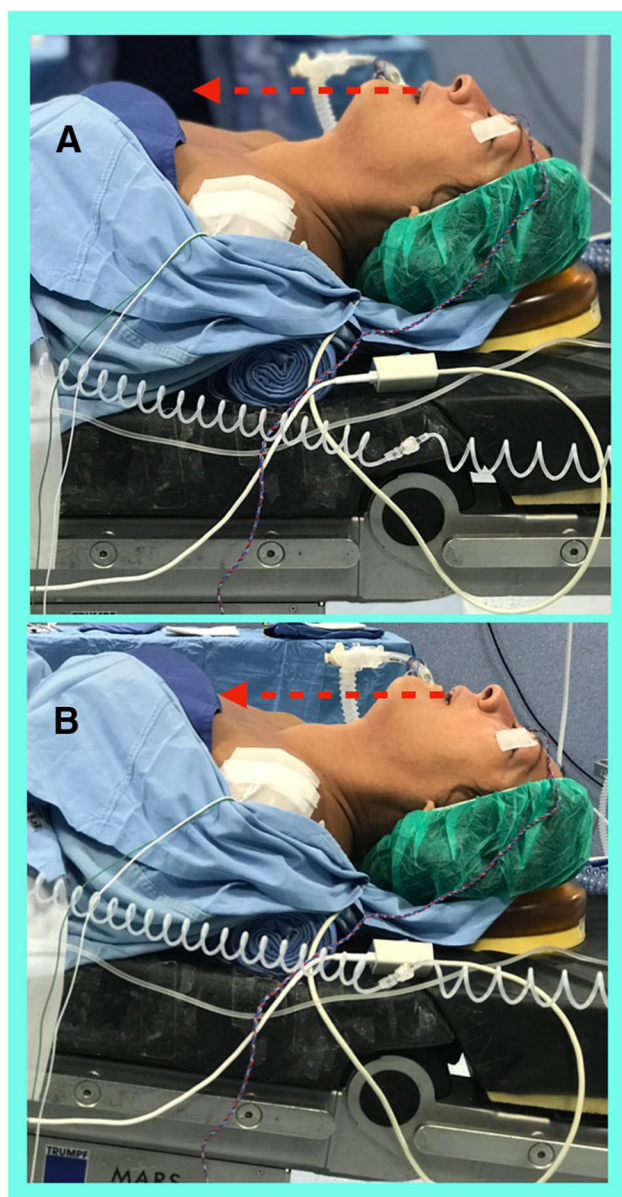

**Fig. 6** **A** Non Trendelenburg bed position: ports, endoscope and instrument directions are toward the sternum, far from the neck. **B** To better access the neck organs, the patient lies in a supine position with slight neck extension and in the 15–30° Trendelenburg position. The slightly extended neck also favors the creation and maintenance of the air pocket and decreases postoperative cervical back pain

## Exposure

To safely perform superior thyroid pole dissection, the vascular anatomy must be exposed, and adjacent structures, especially the EBSLN, identified. The working space is created bluntly, under direct endoscopic visualization, beneath the subplatysmal layer via the oral vestibule, and through the pre-mandibular space by using a straight vascular tunneling probe. Low pressure CO<sub>2</sub> gas

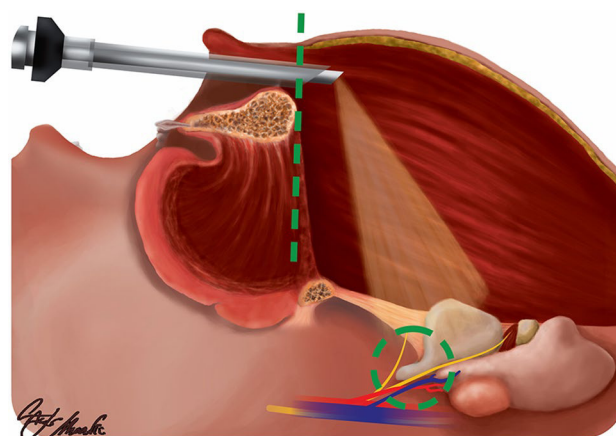

**Fig. 7** Suggested position of the ports during upper pole dissection (dotted green circle). Ports are retracted up to the limit of the inferior edge of the jaw (green dotted line) for better endoscopic visualization

insufflation (6 mmHg), energy-based devices (EBD) are used with external mechanical lifting by sutures [1]. The superior border is the larynx and the inferior border is the suprasternal notch. The lateral borders are the anterior and medial borders of both sternocleidomastoid muscles [1]. Laterally, both for a lobectomy and for bilateral procedures, the dissection is continued up to the medial border of the sternocleidomastoid muscle bilaterally [1]. The strap muscles are divided and retracted by cutting the midline linea alba cervicalis and the deep fascia.

To emphasize exposure of the superior pole thyroid structures (Supplementary Video) (Table 1):

Use a 5 mm, 30°–45° endoscope, for ubiquitous lateral 5 mm port side use.

Retract ports up to the limit of the lower edge of the jaw, for better visual inspection (Fig. 7).

Retract the strap muscles laterally using an external hanging suture or a dedicated retractor. The suture and retraction are performed in the cranial 1/3 of the pre-thyroid muscle (Figs. 8, 9 and 10 and Supplementary Video). Meticulous thyroid tissue dissection.

Identify, dissect and separate the thyroid isthmus. Isthmus sectioning facilitates (i) gripping the thyroid gland, (ii) dissecting and exposing the sternothyroid-laryngeal triangle, otherwise called Jolles space, and (iii) mobilizing the upper pole.

Carefully cut the sternothyroid muscle (STM) cranially and superiorly for 1–1.5 cm to better expose the upper pole structures. The STM is incised until complete exposure of the superior pole of the thyroid gland is achieved. As the STM is mobilized cranially, the anterior branch of the superior thyroid artery will be identified first. Without clear identification of these vessels



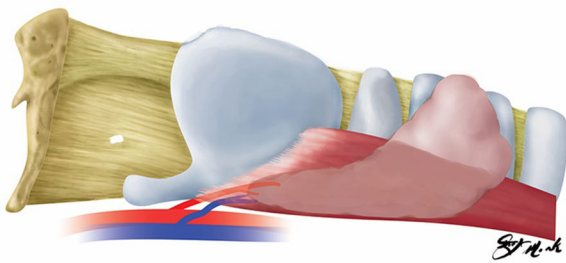

**Fig. 8** The upper pole of the thyroid gland does not normally extend superior to the level of the oblique line of the thyroid cartilage. Access to the superior thyroid pole space through TOETVA presents some challenges, particularly when accessing the thyroid vessels or nodules located or displaced more cranially. The sternothyroid muscle (STM) overlying the superior thyroid vessels prevents correct visualization of the upper pole and should be partially incised cranially. We believe this maneuver is mandatory in the TOETVA procedure to **A** improve the endoscopic cranio-caudal view; **B** facilitate the identification of all vascular branches; **C** facilitate EBSLN exposure; **D** facilitate vessel ligation; **E** better visualization of the upper parathyroid gland and RLN at its entry point; and **F** in the case of intraoperative bleeding from the upper thyroid vessel branches, facilitate management of hemostasis. There are two modes of application for lateral muscle retraction: **A** with external stitches or **B** with a dedicated retractor

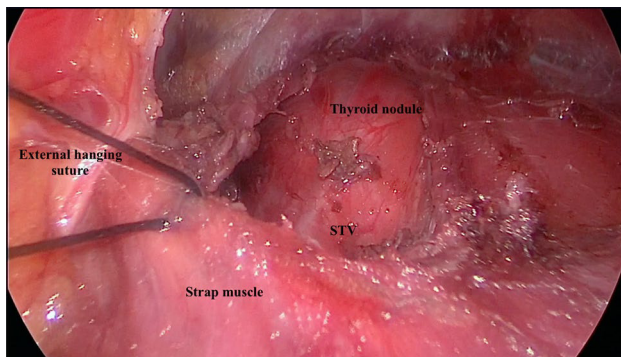

**Fig. 9** Strap muscles are retracted laterally using an external hanging suture. The suture and retraction are applied to the cranial 1/3 of the strap muscles anterior to the thyroid gland

## Results

### EBSLN identification and monitoring

The supplementary video shows how to dissect a type 2A EBSLN from the superior thyroid vessels. Invariably, the EBSLN crosses the superior thyroid pole at the bifurcation of the vessels (Fig. 11). At this location, the EBSLN will be identified attached to the superior thyroid pole tissue. According to IONM Guidelines, the surgical management of the superior pole should include the EBSLN de visu detection and 1 mA true positive stimulation (i.e., an EMG signal coupled with CTM twitch) [12]. Complementary standardized IONM includes: (i) pre-dissection EBSLN mapping and stimulation (S1); (ii) stimulation while dissecting the EBSLN. The superior laryngeal nerve should be checked repeatedly at each step of TOETVA according to the needs of the surgeon; (iii) final verification of EBSLN integrity (S2) [12–15]. IONM mapping allows optimization of the level of ligation and sectioning of the branches of the superior thyroid artery while avoiding the EBSLN in the dissected tissue.

### Superior thyroid vessel ligation

Before reaching the upper pole of the gland and within the pre-tracheal fascia, the superior thyroid artery divides into 2 main branches, one for either surface of the gland. An EBD should be used carefully to ligate the artery. To avoid injury to the EBSLN, the branches of the superior tracheal artery are ligated and sectioned near the superior pole of the thyroid gland. The vessels are sealed individually and if necessary secured with clips. Upper pole vessels should not be sealed in one block; it is safer to seal the vessels individually with EBD (Fig. 12).

### Challenges for superior pole of the thyroid gland dissection

The narrow upper pole of the thyroid gland does not normally extend superior to the level of the oblique line of the thyroid cartilage (Fig. 8). Access to the superior thyroid pole space through TOETVA presents some challenges, particularly when accessing thyroid vessels or nodules located or displaced more cranially. It is important to emphasize that a prominent chin may cause a problematic exposure of the subplatysmal neck space (Table 2).

### Management of intraoperative bleeding from the superior thyroid vessels

Intraoperative bleeding from the superior thyroid vessels is the most common cause of conversion in endoscopic thyroidectomy [1]. The surgeon needs not to be frightened, but

EBSLN injury can occur. It also can lead to incomplete vessel sealing, which will further complicate the TOETVA procedure.

Retract the thyroid gland upwards and laterally to (i) protect the EBSLN and the cricothyroid muscle (CTM), and (ii) expose the vessels more clearly. Further open Jolles space keeping the thyroid vessels lateral and the larynx medial to further expose the EBSLN. Be aware that the EBSLN lie just medial to, or superiorly or inferiorly to the arteries (Fig. 11).

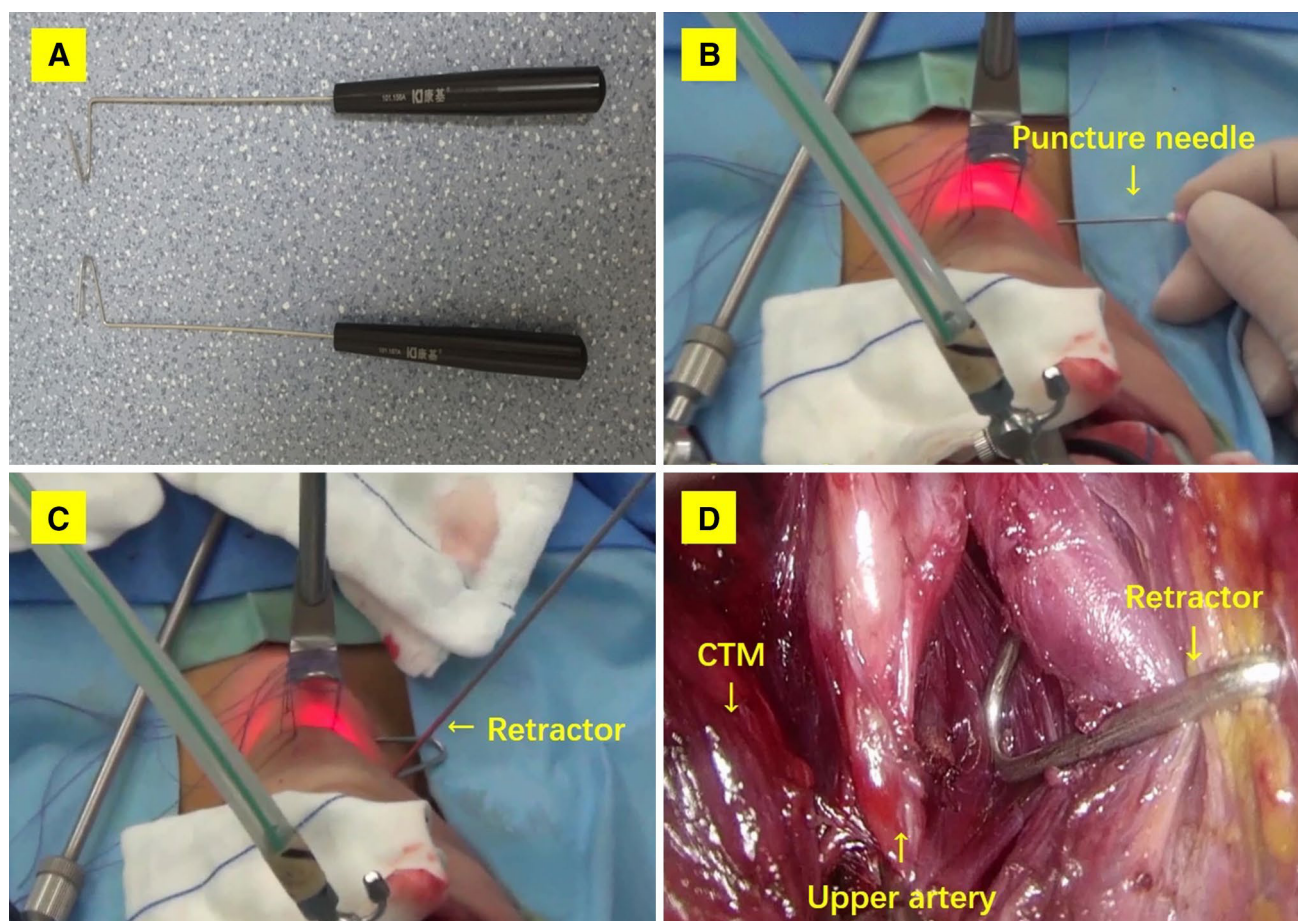

**Fig. 10** Another option for retracting the strap muscles is a retractor placed in the surgical field (Hangzhou Kangji Medical Instrument Co., Ltd). **A** Right and left accessory nerves. **B** An orifice is created

by a needle (19G), and **C** the retractor is introduced. **D** The retractor in the surgical site. *CTM* cricothyroid muscle

to keep his/her concentration. The transoral surgeon should identify the bleeding site and discontinue more thyroid dissection. The surgeon can try to use the EBD but should be aware of the position and distance to the EBSLN. In case of retraction and bleeding of the superior vessels, it is advisable to apply compression externally from the skin, applied from the lower angle of the jaw inferiorly to stop the bleeding. This will stretch the upper thyroid vessels inferiorly and allow hemostasis. The STM is incised until complete exposure of the superior pole of the thyroid gland is visualized. A previous cranial incision of the STM is an important maneuver also for the management of bleeding.

## Discussion

Despite the well-known benefits of TOETVA to the patients, this surgical technique creates some technical challenges for transoral surgeons.

A large range of transoral thyroidectomy operations performed through the vestibular approach have been reported, often for surgical treatment for cancer [1, 16]. The experience of several surgeons passing through the learning curve of the TOETVA surgery has resulted in overcoming many of the early challenges [17].

We present prevention strategies, that are described in the video technique guide, that are safe, technically feasible, and add minimal time to the overall procedure. These techniques warrant investigation in a thoughtful, prospective manner, but are supported by existing data and a compelling clinical rationale. TOETVA requires a close proximity of the surgical instruments and the endoscopic camera. This leads to a loss of instrument triangulation and restricts maneuverability inside the neck air pocket (Fig. 10). These technical limitations will be increased with the introduction of newly developed single port surgery [18]. Conventional endoscopic instruments have limited dexterity, making some TOETVA maneuvers challenging in particular for superior thyroid gland pole dissection. The use of surgical ports creates a



**Fig. 11** EBSLN classifications.

**A** Cernea classification: type I, the EBSLN crosses the superior thyroidal vessels at least 1 cm above a plane horizontal to the upper edge of the superior thyroid pole; type IIa, the distance is shorter than 1 cm and is not below the plane; type IIb, the EBSLN is below the plane.

**B** Kierner scheme: type I, the EBSLN crosses the superior thyroid artery (STA) more than 1 cm above the upper pole of the thyroid; type II, the EBSLN crosses the STA less than 1 cm above the upper pole of the thyroid gland; type III, the EBSLN crosses the STA under the cover of the upper pole of the thyroid gland; type IV, the EBSLN descends dorsally to the artery and crosses the branches of the STA immediately above the upper pole of the thyroid gland.

**C** Friedman classification: type 1, the nerve runs superficial to the inferior constrictor muscle; type 2, the nerve penetrates the lower part of the inferior constrictor muscle; type 3, the nerve runs deep to the inferior constrictor muscle. The type 3 variant may account for the fact that many authors state that the nerve could not be identified in the region of the upper pole of the thyroid gland during thyroid surgery. **D** Selvan scheme: type 1a, within 1 cm from the entry of the vessels into the gland either anterior or intertwined with the STV or within 3 cm from the cricoid cartilage; type 1b, posterior to the vessels, within 1 cm from the entry of the STV close to the insertion of the CTM; type 2, within 1–3 cm from the entry of the STV into the gland, or within 3–5 cm from the cricoid cartilage; type 3, 3–5 cm from the entry of the STV into the gland, or more than 5 cm from the cricoid cartilage

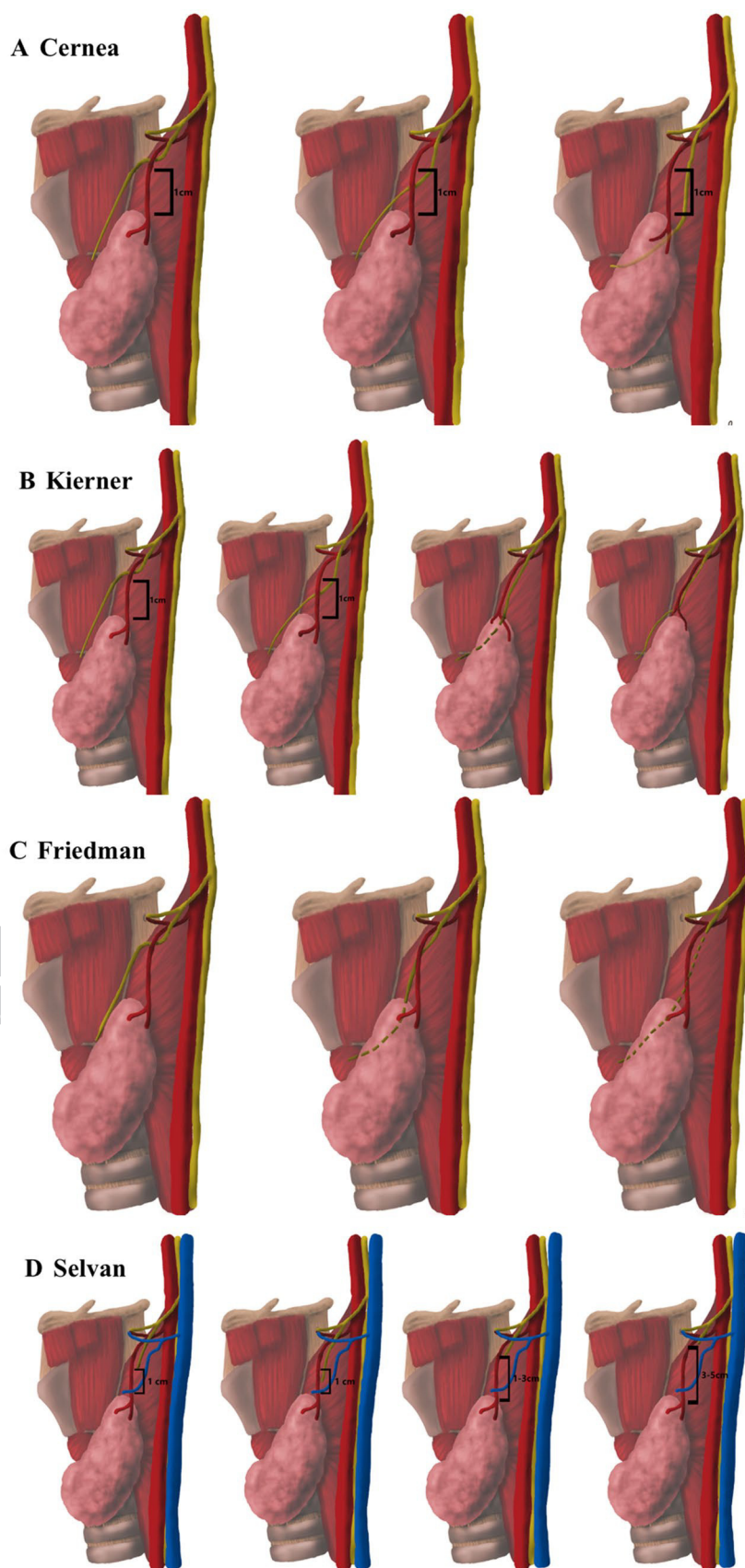



**Table 1** TOETVA tips and tricks classification for superior thyroid gland pole dissection

N	Surgical advice	Feedback
1	Patient in supine position, slight neck extension, 15°–30° Trendelenburg	Better direct access to the neck organs (see Fig. 6)
2	First assistant (camera holder), sitting on the left	Enhance maneuverability
3	5 mm endoscope	Universal port side use
4	30–45° endoscope	Better view than 0° scope (see Fig. 3)
5	Flexible endoscope	Greater area of neck air pocket visualized In general, flexible instrument for endoscopic surgery appears to offer advantages over conventional rigid ones
6	> 30 cm endoscopic instruments length	Decrease instruments & hands hindrance (see Fig. 2)
7	Articulating instrument	Enhancement of dexterity and ergonomics
8	Neck air pocket	Laterally, the dissection is continued up to the medial border of the sternocleidomastoid muscle on both sides to increase maneuverability
9	Retract ports up to the limit with the lower jaw edge	Improved endoscopic vision Enhance maneuverability
10	Strap muscles are retracted laterally by external hanging suture	The suture and traction is exercised in the cranial 1/3 of the pre-thyroid muscle (see Fig. 7)
11	Thyroid isthmectomy	Facilitates grabbing the thyroid gland Aid dissection and exposure of the Jolles space Simplify upper pole mobilization
12	Carefully engrave the sternothyroid muscle cranially	The muscles are incised until complete exposure of the superior pole of the thyroid gland This is an important maneuver also for the management of bleeding with cranial retraction of the superior thyroid vessels
13	Tract the thyroid upwards and laterally	To protect the EBSLN and the cricothyroid muscle Better vessels exposure
14	Nerve monitoring	EBSLN mapping, identification and functional verification (see Figs. 4, 5) Exclude EBSLN near the superior thyroid vessels (Fig. 9)
15	Tie individually the superior thyroid vessels branches	Safety

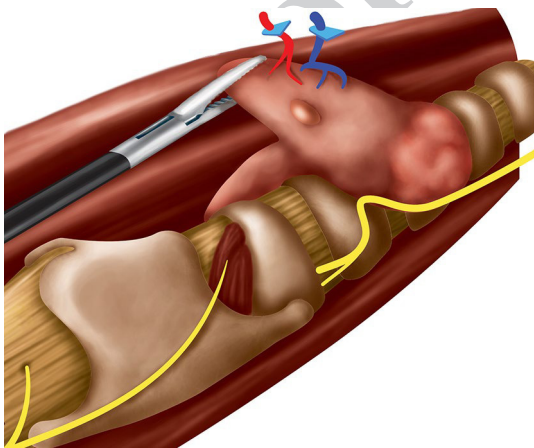

**Fig. 12** After complete dissection of the superior thyroid pole, the transoral surgeon uses the upper pole for thyroid gland retraction and subsequent identification of the ipsilateral superior parathyroid gland and RLN. We recommend caution in this phase not to excessively pull the upper gland pole due to possible RLN traction injury

pivot point for the instruments in the inferior vestibule and mandible, which reduces the degrees of freedom of the surgical instruments. The application of advances in technology in surgery can make a huge contribution to addressing some of these limitations. To overcome some of these technical difficulties, new handheld devices have been developed, providing improved functionalities. Additionally, precision-driven and articulating instrument tips might be useful for TOETVA [16–18]. In general, these handheld devices claim to offer an enhancement of dexterity, precision, and ergonomics [1].

Finally, the introduction of transoral robotic thyroidectomy (TORT) provides new solutions [16–18]. Using robotic technology to perform this procedure obviates the need for the majority of the maneuvers described in this paper and illustrated in the video. With its robotic articulating instruments, surgeons can perform 3-dimensional movements with 7-degrees of freedom, which enables more precise dissections around the critical structures of the superior thyroid gland pole. The articulated movements of the endo-wrist allow complete resection of the superior pole of the thyroid

**Table 2** How to choose the patient for the *beginner*? Preoperative evaluation for transoral access to the superior thyroid gland pole

N	Comment
1 Small thyroid gland volume	To exclude Cernea 2A or 2B
2 Exclude superior pole nodule	High thyroid nodule complicate dissection High thyroid nodule not easy to see endoscopically High nodule is difficult to handle when look for the EBSLN
3 Right thyroid lobe nodule	Left thyroid lobe is more challenging to dissect for the right hand surgeon because instruments interbreed and laryngeal prominence interferes with the endoscopic vision
4 Female	Male patient is more challenging: Tissues are more robust Laryngeal prominence/thyroid cartilage is larger in adult men and interferes with vision and instrumentation
5 BMI	Obesity or too short neck will complicate dissection
6 Short and wide basal arch of the mandible	Long and narrow basal arch of the mandible increase operative time and decrease maneuverability
7 CT scan	Preoperative CT scan is useful for surgical and anatomical planning of the superior thyroid gland pole

gland. The benefits of articulation further stand out in patients in whom the instruments can easily curve over the acutely angled thyroid cartilage to steadily retract the thyroid tissue. In addition, the surgeon's view under a robotic camera is greatly enhanced with a high-resolution, 3-dimensional display, which is fully controlled by the surgeon. In TORT, no modifications to the standard TOETVA technique are required, except for the additional fourth robotic arm through the axilla. The supplementary arm through the axillary port enables counter-traction of peri-thyroid and perineural tissues that enhance the fine and precise dissection of the superior thyroid gland pole.

## Conclusion

We present prevention strategies, which are illustrated in a video technique guide, that are safe, technically feasible, and add minimal time to the approach to the superior thyroid gland pole structures in TOETVA. Management of the upper thyroid pole structures includes: (a) use of a 5 mm/30°–45° endoscope; (b) retraction ports up to the limit of the inferior edge of the jaw; (c) lateral retraction of 1/3 of the cranial strap muscles; (d) isthmectomy; (e) sectioning the sternothyroid muscle cranially for 1 cm; (f) retraction of the thyroid upwards and laterally; (g) monitoring the external branch of the superior laryngeal nerve; and (h) sealing individual vessel branches.

These techniques warrant investigation in a thoughtful, prospective manner, but are supported by existing data and a compelling clinical rationale.

**Acknowledgements** The authors would like to express their gratitude to EditSprings (<https://www.editsprings.com/>) for the expert linguistic services provided.

**Author contributions** All individuals listed in the authorship of this paper meet all of the following conditions: (1) Authors make substantial contributions to conception and design, and/or acquisition of data, and/or analysis and interpretation of data; (2) Authors participate in drafting the article or revising it critically for important intellectual content; and (3) Authors give final approval of the version to be published. In detail: Conception and design: ZD; PA; DG; SH, Administrative support: DG; SH, Collection and assembly of data: PA; WT, Data analysis and interpretation: ZD; WT, Manuscript writing: All authors, Final approval of manuscript: All authors.

**Funding** This research was funded by China Postdoctoral Science Foundation (No. 2017M611313), Department of Science and Technology of Jilin Province (No. 20190201225JC) and Department of Finance of Jilin Province, (No. SCZSY201714 and 2019SCZ028).

## Compliance with ethical standards

**Disclosures** Daqi Zhang, Tie Wang, Hoon Yub Kim, Ping Wang, Gianlorenzo Dionigi, Antonella Pino, Hui Sun have no conflicts of interest or financial ties to disclose.

## References

- Anuwong A, Sasanakietkul T, Jitpratoom P, Ketwong K, Kim HY, Dionigi G, Richmon JD (2018) Transoral endoscopic thyroidectomy vestibular approach (TOETVA): indications, techniques and results. *Surg Endosc* 32(1):456–465
- Dionigi G, Chai YJ, Tufano RP, Anuwong A, Kim HY (2018) Transoral endoscopic thyroidectomy via a vestibular approach: why and how? *Endocrine* 59(2):275–279
- Dionigi G, Tufano RP, Russell J, Kim HY, Piantanida E, Anuwong A (2017) Transoral thyroidectomy: advantages and limitations. *J Endocrinol Invest* 40(11):1259–1263
- Miccoli P, Dionigi G (2019) Tailored approach for recurrent laryngeal nerve dissection according to different endoscopic endocrine surgery. *Head Neck*. <https://doi.org/10.1002/hed.25901>
- Zhang D, Park D, Sun H, Anuwong A, Tufano R, Kim HY, Dionigi G (2019) Indications, benefits and risks of transoral thyroidectomy. *Best Pract Res Clin Endocrinol Metab*. <https://doi.org/10.1016/j.beem.2019.05.004>



6. Zhang D, Caruso E, Sun H, Anuwong A, Tufano R, Materazzi G, Dionigi G, Kim HY (2019) Classifying pain in transoral endoscopic thyroidectomy. *J Endocrinol Invest*. <https://doi.org/10.1007/s40618-019-01071-0>
7. Celik S, Makay O, Yoruk MD, Bayazit Kocer I, Ozdemir M, Kilic KD, Tomruk C, Bilge O, Uyanikgil Y, Dionigi G (2019) A surgical and anatomo-histological study on transoral endoscopic thyroidectomy vestibular approach (TOETVA). *Surg Endosc*. <https://doi.org/10.1007/s00464-019-06856-1>
8. Zhang D, Fu Y, Dionigi G, Pontin A, Caruso E, Antonella P, Sun H (2019) Human cadaveric model for studying the preservation of mental nerve during transoral endoscopic thyroidectomy. *Surg Radiol Anat*. <https://doi.org/10.1007/s00276-019-02306-8>
9. Zhang D, Li S, Dionigi G, Zhang J, Niu C, Wang T, Liang N, Sun H (2019) Animal study to evaluate the effect of carbon dioxide insufflation on recurrent laryngeal nerve function in transoral endoscopic thyroidectomy. *Sci Rep* 9(1):9365. <https://doi.org/10.1038/s41598-019-45779-8>
10. Zhang D, Li S, Dionigi G, Zhang J, Wang T, Zhao Y, Xue G, Sun H (2019) Stimulating and dissecting instrument for transoral endoscopic thyroidectomy: proof of concept investigation. *Surg Endosc*. <https://doi.org/10.1007/s00464-019-06936-2>
11. Inabnet WB, Suh H, Fernandez-Ranvier G (2017) Transoral endoscopic thyroidectomy vestibular approach with intraoperative nerve monitoring. *Surg Endosc*. <https://doi.org/10.1007/s00464-016-5322-y>
12. Barczynski M, Randolph GW, Cernea CR et al (2013) External branch of the superior laryngeal nerve monitoring during thyroid and parathyroid surgery: International Neural Monitoring Study Group standards guideline statement. *Laryngoscope* 123(Suppl4):S1–S14
13. Dionigi G, Boni L, Rovera F, Bacuzzi A, Dionigi R (2008) Neuromonitoring and video-assisted thyroidectomy: a prospective, randomized case-control evaluation. *Surg Endosc* 23(5):996–1003. <https://doi.org/10.1007/s00464-008-0098-3>
14. Dionigi G, Kim HY, Randolph GW, Wu CW, Sun H, Liu X, Barczynski M, Chiang FY (2016) Alterations of the external branch of the superior laryngeal nerve. *Surg Today* 46(7):785–791. <https://doi.org/10.1007/s00595-015-1245-9>
15. Zhao Y, Li C, Liu X, Zhou L, Zhang D, Xin J, Wang T, Li S, Sun H, Dionigi G (2019) Investigation on EMG Profiles of the superior laryngeal nerve in a in vivo porcine model. *J Invest Surg* 15:1–9. <https://doi.org/10.1080/08941939.2018.1547462>
16. Kim HY, Chai YJ, Dionigi G, Anuwong A, Richmon JD (2017) Transoral robotic thyroidectomy: lessons learned from an initial consecutive series of 24 patients. *Surg Endosc* 32(2):688–694. <https://doi.org/10.1007/s00464-017-5724-5>
17. You JY, Kim HY, Chai YJ, Kim HK, Anuwong A, Tufano RP, Dionigi G (2019) Transoral robotic thyroidectomy versus conventional open thyroidectomy: comparative analysis of surgical outcomes in thyroid malignancies. *J Laparoendosc Adv Surg Tech A* 29(6):796–800. <https://doi.org/10.1089/lap.2018.0587>
18. Kim HK, Chai YJ, Dionigi G, Berber E, Tufano RP, Kim HY (2019) Transoral robotic thyroidectomy for papillary thyroid carcinoma: perioperative outcomes of 100 consecutive patients. *World J Surg* 43(4):1038–1046. <https://doi.org/10.1007/s00268-018-04877-w>

**Publisher's Note** Springer Nature remains neutral with regard to jurisdictional claims in published maps and institutional affiliations.

Journal:	<b>464</b>
Article:	<b>7577</b>

## Author Query Form

**Please ensure you fill out your response to the queries raised below and return this form along with your corrections**

Dear Author

During the process of typesetting your article, the following queries have arisen. Please check your typeset proof carefully against the queries listed below and mark the necessary changes either directly on the proof/online grid or in the 'Author's response' area provided below

Query	Details Required	Author's Response
AQ1	The usage "Verress" has been changed to "Veress". Please check and amend if necessary.	
AQ2	The usage "dissector-stimulator" has been changed to "dissector–stimulator" throughout the article. Please check and amend if necessary.	
AQ3	Is the word "bettereisualization" spelled correctly? Please check and amend if necessary.	
AQ4	Figure [12] was received; however, no citation was provided in the manuscript. Please check and confirm the inserted citation of Figure is correct. If not, please suggest an alternative citation. Please note that figures should be cited in ascending numerical order in the text. and should be inside the main body of the text.	
AQ5	The usage "interwined" has been changed to "intertwined". Please check and amend if necessary.	
AQ6	As per the information provided by the publisher, Fig. [7] will be black and white in print; hence, please confirm whether we can add "colour figure online" to the caption.	