

# Cartilaginous Choristoma of the Lower Lip <sup>†</sup>

**Moreno Bosotti <sup>1,\*</sup>, Francesca Boggio <sup>2</sup>, Anna Mascellaro <sup>3</sup>, Margherita Rossi <sup>1</sup>, Massimo Porrini <sup>1</sup>, Ettore del Rosso <sup>3</sup> and Francesco Spadari <sup>1</sup>**

<sup>1</sup> Division of Oral Pathology and Oral Medicine, Department of Biomedical, Surgical and Dental Sciences University of Milan, Maxillo-Facial and Odontostomatology Unit, Cà Granda University Hospital, IRCCS Foundation, 20122 Milan, Italy; margherita.rossi2@unimi.it (M.R.); massimo.porrini@unimi.it (M.P.); francesco.spadari@unimi.it (F.S.)

<sup>2</sup> Division of Pathology, Department of Biomedical, Surgical and Dental Sciences University of Milan, Maxillo-Facial and Odontostomatology Unit, Cà Granda University Hospital, IRCCS Foundation, 20122 Milan, Italy; francesca.boggio@policlinico.mi.it

<sup>3</sup> Division of Oral Surgery; Department of Biomedical, Surgical and Dental Sciences University of Milan, Maxillo-Facial and Odontostomatology Unit, Cà Granda University Hospital, IRCCS Foundation, 20122 Milan, Italy; anna.mascellaro@unimi.it (A.M.); delrosso.ettore@unimi.it (E.d.R.)

\* Correspondence: moreno.bosotti@unimi.it; Tel.: +39-340-8240550

<sup>†</sup> Presented at the XV National and III International Congress of the Italian Society of Oral Pathology and Medicine (SIPMO), Bari, Italy, 17–19 October 2019.

Published: 12 December 2019

## 1. Introduction

The term choristoma applies to cohesive tumor-like mass composed by histologically normal tissue in abnormal locations. Cartilaginous choristomas are a rare finding in the mouth where most frequently arise in the tongue and less commonly in sites such as the buccal mucosa, soft palate and gingiva.

In literature cartilaginous choristomas of the lower lip have been described in 3 women [1].

We report a case of a cartilaginous choristoma occurring in the lower lip in a young man.

## 2. Material and Methods

A caucasian 37-year-old man referred to our division complaining an asymptomatic and slow-growing lesion at the lower lip. To the patient's knowledge, the lesion was present since 12 months. There was no reported history of direct trauma or infection in that area before the appearance of the swelling. On examination, there was asymptomatic, mobile submucosal area within the lower lip. Due to the presentation and location, several entities were considered in the differential diagnosis: traumatic fibroma, mucocele, inflamed minor salivary gland, lipoma or a minor salivary gland tumour. In order to obtain the correct diagnostic interpretation, the lesion was then surgically excised.

## 3. Discussion

The exact cause of a cartilaginous choristoma is unknown. Several theories have been proposed to explain the origin of the cartilage in the soft tissues of oral cavity. However, the embryonic theory and the metaplastic theory are the two main theories favored in the literature. The first theory proposes that the lesions arises from heterotopic fetal cartilaginous remnants.

The metaplastic theory suggests instead that cartilaginous choristomas develop from pluripotent mesenchymal cells either de novo or potentially stimulated by trauma, irritation or chronic inflammation [2].

On gross examination the lesion excised appeared as a nodular formation of 1.3 cm in major dimension, covered by flat and congested mucosa. In section, this formation showed a white-yellowish, focally translucent, surface and soft-elastic consistency.

Microscopically the lesion consisted in a non-capsulated nodule of the sub-epithelial chorion, with well demarcated margins, composed by mature chondroid tissue admixed with fibrous and mature adipose tissue (Figure 1). There was no significant cytological atypia, neither necrosis or evident mitosis. The overlying mucosal layer was uninvolved without significant histological alterations. A mild and scattered lymphoid infiltrate was also associated.

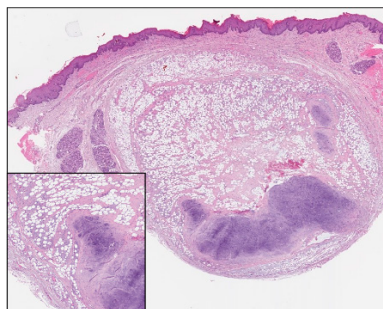

**Figure 1.** Hematoxylin-Eosin 5× (Insert: Hematoxylin-Eosin 20×). Non-capsulated sub-epithelial formation consisting in mature chondroid tissue with fibro-adipose component without any atypia or necrosis.

#### 4. Conclusions

This case report depicts a cartilaginous choristoma developed in a rare site.

Unlike the cartilaginous choristomas involving the tongue, where the prevalence is similar among males and females, the lip lesions, albeit reported only in a small number of cases, seems to affect mostly female subjects with a female/male ratio of 3:1.

To our knowledge, this is the first case of a cartilaginous choristoma of the lower lip presenting in a male described in literature.

**Conflicts of Interest:** The authors declare no conflict of interest.

#### References

1. Halley, D.; Dargue, A.; Pring, M. Cartilaginous Choristoma of the lower lip: Report of a case and review of the literature. *Oral Surg.* **2014**, *7*, 48–50.
2. Batra, R. The pathogenesis of oral choristomas. *J. Oral and Maxillofac. Surg. Med. Pathol.* **2012**, *24*, 110–114.



© 2019 by the authors. Licensee MDPI, Basel, Switzerland. This article is an open access article distributed under the terms and conditions of the Creative Commons Attribution (CC BY) license (<http://creativecommons.org/licenses/by/4.0/>).