

J Antimicrob Chemother 2011

doi:10.1093/jac/dkr067

Advance Access publication 9 March 2011

Lung cryptococcosis in a treated HIV-1-infected patient with suppressed viral load and past disseminated cryptococcosis: relapse or late IRIS?

Alessandro Soria*, Monica Airoidi, Guglielmo Migliorino, Nicola Squillace, Alessandra Bandera, Giuseppe Lapadula and Andrea Gori

Division of Infectious Diseases, Department of Internal Medicine, San Gerardo Hospital, University of Milano-Bicocca, Monza, Italy

*Corresponding author. Tel: +39-039-233-9590; Fax: +39-039-233-9327; E-mail: a.soria@hsgerardo.org

Keywords: cryptococcal immune reconstitution inflammatory syndrome, case report, HIV/AIDS, timing of cART initiation, fluconazole prophylaxis

Sir,
Early initiation of combination antiretroviral therapy (cART) in AIDS presenters reduces mortality,¹ but seems to worsen survival in cryptococcal meningitis, probably because of immune reconstitution inflammatory syndrome (IRIS), with fatal cerebral complications.^{2,3} Timing of cART initiation is not clearly defined, ranging from 2 to 10 weeks.⁴ Strategies aiming at reducing the risk of IRIS are lacking.

We report a case of pulmonary and mediastinal lymph node cryptococcosis occurring late after immune reconstitution and

fluconazole prophylaxis discontinuation in a patient with previous AIDS-presenting disseminated/meningeal cryptococcosis.

A Pakistani man in his mid-forties presented with AIDS and disseminated/meningeal cryptococcosis (CD4 count 16 cells/mm³, plasma HIV-1 RNA 191 100 copies/mL and blood and CSF cultures positive for *Cryptococcus neoformans*). He was treated with a standard amphotericin B course, followed by secondary fluconazole prophylaxis; cART was introduced 1 month later with co-formulated zidovudine/lamivudine and lopinavir/ritonavir, achieving virological suppression and immune restoration (Figure 1). The nucleoside backbone was switched to tenofovir/emtricitabine after 1 month, because of bone marrow toxicity (haemoglobin 8.3 g/dL, white blood cells 1910/mm³ and neutrophils 390/mm³).

Lumbar puncture performed at baseline and after 3 months showed a decrease in HIV-1 RNA in the CSF, although the CSF/plasma viral load ratio did not decrease accordingly (2867/191 100 copies/mL=0.02 at baseline versus 123/314 copies/mL=0.39 at month 3). In the absence of new clinical symptoms, cryptococcal soluble antigen titre in the CSF increased from 1:512 at baseline to 1:2048 at month 3, but culture was negative; no other neurotropic viruses (herpes viruses 1 and 2, varicella-zoster virus, cytomegalovirus, Epstein-Barr virus or JC virus) were detected by PCR.

A viral blip at month 5 (HIV-1 RNA 1170 copies/mL) was not confirmed (HIV-1 RNA <50 copies/mL after 2 weeks); lopinavir/ritonavir trough concentrations were adequate (5931 ng/dL/306 ng/dL).

Fluconazole prophylaxis was stopped after 8 months of cART and CD4 count >200 cells/mm³, according to guidelines.

Nine months later, the patient presented with cough, malaise, weight loss, anorexia and severe dysphagia. Endoscopy revealed extrinsic oesophageal compression. A whole-body CT scan showed enlargement of mediastinal lymph nodes and bilateral apical pulmonary solid infiltrations. Sputum smears were negative for acid-fast bacilli (even by PCR) and other microbes; T cell

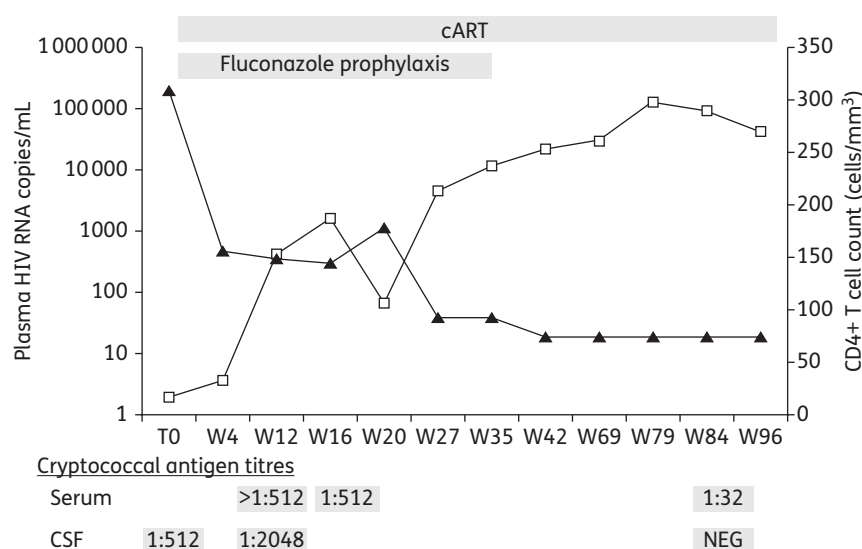

Figure 1. Viral load (filled triangles) and CD4 T cell count (open squares) variation during patient treatment history. Grey-shaded boxes represent serum and CSF cryptococcal soluble antigen titres over time, expressed in weeks (W) after the start of cART. T0 corresponds to the first presentation, 1 month earlier.

interferon- γ release assay (Quantiferon®) was negative. Trans-bronchial fine-needle aspirate of the mediastinal lymph nodes and CT-guided fine-needle pulmonary aspirate, after routine Papanicolaou and May-Grünwald-Giemsa staining, surprisingly revealed the presence of yeast spores whose shapes were suggestive of cryptococci. *C. neoformans* was not detected in the CSF at ink coloration on a new lumbar puncture; the cryptococcal soluble antigen was negative in the CSF, although slightly positive (1:32) in the serum. CSF HIV-1 RNA was 585 copies/mL. Pending culture results, despite initial spontaneous clinical improvement without any added treatment (including steroids), fluconazole treatment of pulmonary cryptococcosis was started at 400 mg, and progressive clinical improvement was observed. Eventually, cultures of both fine-needle aspirate and CSF were negative.

This case raises several clinical management-related issues. Should it be considered relapse or late IRIS? Should fluconazole prophylaxis have been maintained for longer? Could a cART with a higher penetration coefficient have reduced the risk of persistent viral replication in the CSF, which may have contributed to the systemic persistence of non-viable cryptococcal antigen?

Risk factors for cryptococcal relapse include a CD4 count of <100 cells/mm³, receipt of antifungal therapy for <3 months during the previous 6 months and serum cryptococcal antigen titre $\geq 1:512$.⁵ Unusual clinical presentation of cryptococcosis suggests a form of late IRIS; different localization from previous meningeal infection, culture-negative cryptococcal antigenaemia (reflecting a response towards non-viable pathogens) and self-resolving trend after abrupt clinical presentation are all factors associated with immune restoration disease.⁶ Our case fulfills the criteria of a recent case definition for paradoxical cryptococcal IRIS,⁷ except for the timing of occurrence (>12 months after cART initiation). Nevertheless, IRIS occurring as late as 27 months has been described in the context of cryptococcal disease.⁸

The risk of cryptococcal relapse after discontinuation of secondary prophylaxis is low, provided patients have completed primary therapy and have been receiving cART with a sustained CD4 count >100 cells/mm³ and undetectable viral load.^{9,10} In this case, it could not be excluded that longer antifungal drug exposure after the first cryptococcal disease might have reduced the burden of non-viable cryptococcal antigen, and thus the risk of late IRIS.

Opportunistic meningeal infections can enhance HIV replication *in vitro*.¹¹ The rise in CSF HIV-1 RNA observed during meningeal cryptococcosis has been recently correlated with interleukin-10, suggesting that the proinflammatory response needed to more efficiently control cryptococcal infection could result in sustained HIV replication in the CSF.¹² In this context a cART with a higher penetration coefficient¹³ could have resulted in better CSF viral control.

This case underlines the diagnostic challenge of late-presenting cryptococcal IRIS. The aggressive diagnostic work-up led to the discovery of an unexpected pathological finding, revealing a treatable condition. Lacking predictive factors, clinicians should be aware of unusual cryptococcal presentations.

Funding

This study was carried out as part of our routine activities.

Transparency declarations

None to declare.

References

- 1 Zolopa A, Andersen J, Powderly W *et al.* Early antiretroviral therapy reduces AIDS progression/death in individuals with acute opportunistic infections: a multicenter randomized strategy trial. *PLoS One* 2009; **4**: e5575.
- 2 Sungkanuparph S, Filler SG, Chetchotisakd P *et al.* Cryptococcal immune reconstitution inflammatory syndrome after antiretroviral therapy in AIDS patients with cryptococcal meningitis: a prospective multicenter study. *Clin Infect Dis* 2009; **49**: 931–4.
- 3 Makadzange AT, Ndhlovu CE, Takarinda K *et al.* Early versus delayed initiation of antiretroviral therapy for concurrent HIV infection and cryptococcal meningitis in sub-Saharan Africa. *Clin Infect Dis* 2010; **50**: 1532–8.
- 4 Perfect JR, Dismukes WE, Dromer F *et al.* Clinical practice guidelines for the management of cryptococcal disease: 2010 update by the Infectious Diseases Society of America. *Clin Infect Dis* 2010; **50**: 291–322.
- 5 Lortholary O, Poizat G, Zeller V *et al.* Long-term outcome of AIDS-associated cryptococcosis in the era of combination antiretroviral therapy. *AIDS* 2006; **20**: 2183–91.
- 6 French MA, Price P, Stone SF. Immune restoration disease after antiretroviral therapy. *AIDS* 2004; **18**: 1615–27.
- 7 Haddow LJ, Colebunders R, Meintjes G *et al.* Cryptococcal immune reconstitution inflammatory syndrome in HIV-1-infected individuals: proposed clinical case definitions. *Lancet Infect Dis* 2010; **10**: 791–802.
- 8 Sungkanuparph S, Jongwutiwes U, Kiertiburanakul S. Timing of cryptococcal immune reconstitution inflammatory syndrome after antiretroviral therapy in patients with AIDS and cryptococcal meningitis. *J Acquir Immune Defic Syndr* 2007; **45**: 595–6.
- 9 Mussini C, Pezzotti P, Miró JM *et al.* Discontinuation of maintenance therapy for cryptococcal meningitis in patients with AIDS treated with highly active antiretroviral therapy: an international observational study. *Clin Infect Dis* 2004; **38**: 565–71.
- 10 Vibhagool A, Sungkanuparph S, Mootsikapun P *et al.* Discontinuation of secondary prophylaxis for cryptococcal meningitis in human immunodeficiency virus-infected patients treated with highly active antiretroviral therapy: a prospective, multicenter, randomized study. *Clin Infect Dis* 2003; **36**: 1329–31.
- 11 Pettoello-Mantovani M, Casadevall A, Kollmann TR *et al.* Enhancement of HIV-1 infection by the capsular polysaccharide of *Cryptococcus neoformans*. *Lancet* 1992; **339**: 21–3.
- 12 Brouwer AE, Teparrukkul P, Rajanuwong A *et al.* Cerebrospinal fluid HIV-1 viral load during treatment of cryptococcal meningitis. *J Acquir Immune Defic Syndr* 2010; **53**: 668–9.
- 13 Letendre S, Marquie-Beck J, Capparelli E *et al.* Validation of the CNS penetration-effectiveness rank for quantifying antiretroviral penetration into the central nervous system. *Arch Neurol* 2008; **65**: 65–70.